

# Cardiology, Klinikum Darmstadt GmbH, Darmstadt, Germany This paper also includes supplementary data published online at: https://eurointervention.pcronline.com/doi/10.4244/EIJ-D-21-01117

**Recanalisation of coronary chronic total occlusions** 

1. Structural Interventional Cardiology Division, Department of Clinical & Experimental Medicine, Careggi University Hospital, Florence, Italy; 2. Division of Cardiology and Angiology II, University Heart Center Freiburg - Bad Krozingen, Bad Krozingen, Germany; 3. GVM Care & Research, Maria Pia Hospital, Turin, Italy; 4. Klinikum Fürth, Fürth, Germany; 5. Department of

Carlo Di Mario<sup>1</sup>, MD, PhD; Kambis A. Mashayekhi<sup>2</sup>, MD; Roberto Garbo<sup>3</sup>, MD; Stylianos A. Pyxaras<sup>4</sup>, MD, PhD; Niccolò Ciardetti<sup>1\*</sup>, MD; Gerald S. Werner<sup>5</sup>, MD, PhD

#### **KEYWORDS**

- chronic total occlusion
- CTO
- PCI
- recanalisation

#### Abstract

Percutaneous treatment of coronary chronic total occlusions (CTO) has advanced greatly since its advent in the late 1970s through the development of dedicated wires and microcatheters, the improved skills of highly experienced operators and the adoption of new sophisticated strategies to guide procedural planning. The contemporary procedural success rate is 80-90% with a reduction in complications. Although there has been no improvement in prognosis in randomised trials to date, they, and other controlled registries of thousands of patients, confirm the pivotal role of CTO recanalisation in the treatment of angina and dyspnoea and an improvement in quality of life. Despite this evidence, CTO recanalisation is grossly underutilised. This review reports a detailed overview of the history, indications and treatment strategies for CTO recanalisation and hopes to increase interest among new, and especially young, operators in this demanding, rapidly evolving field of interventional cardiology.

\*Corresponding author: Careggi University Hospital, Largo Giovanni Alessandro Brambilla, 3, 50134, Florence, Italy.

E-mail: niccolo.ciardetti@unifi.it

#### **Abbreviations**

ADR	antegrade dissection and re-entry
AW	antegrade wiring
CART	controlled antegrade and retrograde tracking
CTO	chronic total occlusion
ISCHEMIA	International Study of Comparative Health
	Effectiveness with Medical and Invasive Approaches
IVUS	intravascular ultrasound
PCI	percutaneous coronary intervention
SB	side branch

#### Introduction

When primary angioplasty was introduced in the 1990s, many expected a dramatic fall in the incidence of chronic total occlusions (CTO), but the incidence of occluded coronary vessels among patients with significant coronary artery disease has remained at 16-18% in recent large series<sup>1,2</sup>. The ageing population may, in part, explain this persistently high percentage. Collateral recruitment avoids or limits fibrotic transformation, preserving viability and, in part, the function of the supplied myocardium. Andreas Gruentzig said that "... the total closure is a real problem, if we cannot solve the total closure problem we probably will never really address the question of multivessel dilatation". This statement remains true. SYNTAX (SYNergy between percutaneous coronary intervention with TAXus and cardiac surgery) II, the only percutaneous coronary intervention (PCI) registry reporting the long-term event rate of the surgical arm of SYNTAX, included centres able to achieve a success rate in CTO recanalisation of 87%<sup>3</sup>. In FAME (Fractional Flow Reserve versus Angiography for Multivessel Evaluation) 3<sup>4</sup>, the only recent global PCI vs coronary artery bypass graft (CABG) trial using intracoronary physiology to guide lesion selection for PCI, outcomes following PCI were inferior to surgery at 12 months. In this trial, only single-vessel CTO was allowed, as the presence of more than 1 major CTO was an exclusion criterion. Unlike in the original SYNTAX trial, the FAME 3 protocol recommended the CTO recanalisation to be performed as a separate, staged procedure in line with the accepted current practice. The published results, however, do not specify how many of the 20.8% of CTOs in the PCI arm were recanalised compared to the 23.1% in the CABG group. The importance of not attempting or failing to recanalise CTOs in other PCI vs CABG trials, leading to incomplete revascularisation and increased event rates, has been confirmed in multiple substudies<sup>5-7</sup>. The improved success rate in CTO recanalisation and the ability to secure longterm patency with drug-eluting stents (DES) have been key positive developments in the field of PCI<sup>8-16</sup>.

There are multiple, recently updated documents produced by the main groups working in CTO recanalisation<sup>17-28</sup>. The aim of this review is not to repeat these comprehensive consensus articles but to provide the opinion of a group of experienced operators on contemporary indications for CTO recanalisation after the conflicting data of many randomised controlled trials (RCTs) and registries for both CTO recanalisation, in particular, and in chronic coronary syndromes (CCS), in general. We also provide a practical guide for operators new to this field to orient themselves in the variety of techniques (**Central illustration**) and algorithms.

#### A brief history of CTO PCI

CTO recanalisation is nearly as old as percutaneous transluminal coronary angioplasty (PTCA), with the first attempts made by Martin Kaltenbach in Frankfurt in the late 1970s and by Geoffrey Hartzler in Kansas City in the following decade<sup>29-32</sup>. Not surprisingly, their fellows, Nicolaus Reifart and Barry Rutherford, became the early leaders of CTO recanalisation in the West. The main challenges in the 1980s were the poor steerability of wires, the large profile of balloons and the absence of stents to hold open the grossly disrupted, previously occluded segments. In the 1990s, stents became a routine part of PCI, securing the immediate effect of balloon angioplasty. This renewed interest in lesions that were previously disregarded for percutaneous recanalisation in favour of surgery. Innovative Japanese operators (Osamu Katoh, Hideo Tamai, Kazuaki Mitsudo and others) partnered with local companies to develop dedicated wires and microcatheters and started specific demonstration courses. In the West, attempts to develop techniques to avoid the painfully slow process of wire progression within the occlusion using dedicated devices such as laser or ultrasound or mechanical energy (Magnum wire [Biontronik], laser wire, SafeCross guidewire [IntraLuminal Therapeutics], Rotacs catheter [Osypka], Frontrunner XP CTO catheter [Cordis]) failed but caught the attention of the interventional community<sup>33-39</sup>. Bilateral injection and guidance from orthogonal views became standard in selected centres. The third millennium saw the advent of the DES revolution, offering a drastic reduction in restenosis and reocclusion rates after CTO recanalisation<sup>8-16</sup>. The retrograde approach, initially described for saphenous vein grafts (SVGs)<sup>40</sup>, was pioneered in Japan by Katoh<sup>41</sup>. He addressed the frequent failures and complications caused by crossing and dilating septal collaterals with small balloons by introducing microcatheters that could be advanced across septal and also epicardial collaterals. A more "aggressive" antegrade approach developed by Antonio Colombo involved knuckling a wire into an adventitial dissection up to the more distal branches to create a distal re-entry (subintimal tracking and re-entry [STAR])42. This was abandoned because of its unpredictability in shaving multiple side branches, causing distal slow flow and frequent reocclusion<sup>43-45</sup>. The technique was resurrected with appropriate modifications by William Lombardi and a group of US colleagues (limited antegrade subintimal tracking [LAST])<sup>46</sup> to avoid wire exits outside of the "vessel architecture" in long occluded segments with an undetermined course. Re-entry into the true lumen from the dissection plane created by a knuckled wire was achieved with reverse controlled antegrade and retrograde tracking (CART), while a dedicated flat balloon with lateral exit ports (Stingray; Boston Scientific) offered an elegant antegrade alternative47. An enthusiastic group of US operators developed the first dedicated ("hybrid") algorithm for CTO recanalisation, stressing the need for rapid switching from one approach to the other without wasting time in "failure mode"48. In practice, the hybrid

#### EuroIntervention

#### CENTRAL ILLUSTRATION Different modalities of antegrade and retrograde CTO recanalisation.

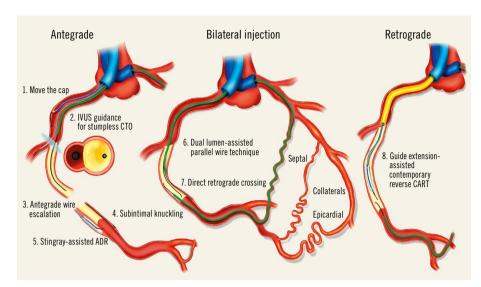

The upper left image describes various techniques of antegrade recanalisation, starting with the "conventional" microcatheter-assisted antegrade wire escalation (3). When the stump of the occluded vessel is not visible. IVUS guidance from a probe positioned in a side branch originating immediately proximal to the occlusion can monitor in real time the direction of the cap puncture (2). When the stump of the proximal occlusion cannot be penetrated normally because of heavy calcification, aggressive balloon dilatation of the proximal vessel may allow penetration of the wire subintimally, using a knuckled wire to advance around the impenetrable cap (1). The lower left image shows along the right wall a knuckled wire advanced subintimally around the occluded segment, a valid option when there is a long occluded segment and its path is ambiguous (4). While in the past some operators were forcing the knuckled wire into very distal branches causing long dissections (STAR), in contemporary practice, a controlled re-entry is preferred soon after the distal stump. Along the left wall, a dedicated device for antegrade dissection re-entry (Stingray) is used for re-entry (5). In the central image a modified version of the parallel wire technique is shown with the assistance of a dual lumen microcatheter, which is useful to steer a second wire inside the occlusion after the first wire enters the subintimal space (6). Below, a retrograde microcatheter has been advanced through a septal collateral up to the distal CTO cap. Multiple appropriately shaped retrograde wires can be advanced to cross the occlusion (7, retrograde wire escalation/de-escalation). The right image illustrates another modality to obtain a successful retrograde crossing. A small balloon inflated in the occluded segment is used as a target to advance the retrograde wire (8). Cannulation of the proximal artery with a guide extension facilitates the externalisation of the retrograde wire. ADR: antegrade dissection re-entry; CART: controlled antegrade and retrograde tracking; CTO: chronic total occlusion; IVUS: intravascular ultrasound; STAR: subintimal tracking and re-entry

algorithm prioritised retrograde or antegrade dissection and reentry (ADR) over antegrade wiring (AW). The introduction of more steerable tapered wires and of dual lumen microcatheters (DLMC) promoted a return to the antegrade approach, with the use of intravascular ultrasound (IVUS) in a side branch to solve the problem of stumpless occlusions, and of parallel wires to take advantage of an initial wire exit for better orientation of the second wire. This 40-year journey (**Figure 1**) saw the success rate immediately increase from 50-60% to more than 90%<sup>20,49-51</sup> in the hands of experienced operators. Complex, long-standing, previously failed CTOs that nobody 20-30 years ago dreamt could be treatable with PCI are now routinely and mostly successfully approached.

#### Indications for CTO recanalisation

The reduction in mortality obtained with primary angioplasty for ST-segment elevation myocardial infarction (STEMI) and, in general, early revascularisation in acute coronary syndromes (ACS) could not be replicated in CCS. In the past, CTO revascularisation received punitive treatment in guidelines, starting from the first European Society of Cardiology (ESC) revascularisation guidelines, which inappropriately applied the negative results of the multicentre OAT (Occluded Artery Trial) trial in late (>48 hours but within 1 month) revascularisation of a total or subtotal occlusion of an infarct-related artery to CTO recanalisation<sup>52,53</sup>. Fortunately, this unjustified discrimination has been removed in the most recent European guidelines<sup>54</sup>. The mortality benefit consistently observed in thousands of patients enrolled in controlled registries of successful CTO recanalisation versus a failed procedure (Table 1)55-61 raised hopes that this could be confirmed in randomised studies. Unfortunately, among the 1,892 patients enrolled across 6 RCTs<sup>62-67</sup>, no mortality benefit of CTO PCI was shown compared to medical therapy. The randomised CTO trials were not designed to answer this question, forced to use surrogate (quality of life, angina relief, improvement

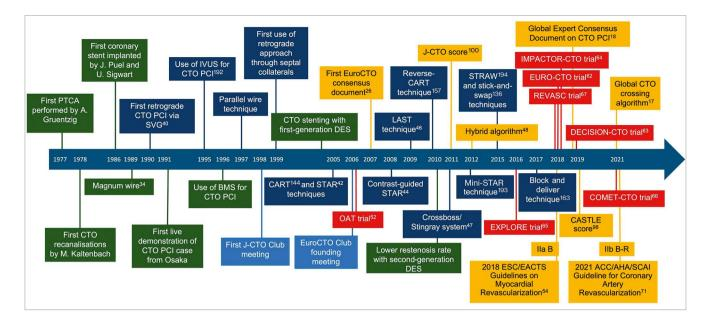

**Figure 1.** Main events in the history of CTO recanalisation. ACCF: American College of Cardiology Foundation; AHA: American Heart Association; BMS: bare metal stent; CART: controlled antegrade and retrograde tracking; CASTLE score: CABG, Age, Stump anatomy, Tortuosity, Length of CTO, Extent of calcification; COMET-CTO: Randomized Controlled Comparison of Optimal Medical Therapy with Percutaneous Recanalization of Chronic Total Occlusion; CTO: chronic total occlusion; DECISION-CTO: Drug-Eluting Stent Implantation Versus Optimal Medical Treatment in Patients With Chronic Total Occlusion; DES: drug-eluting stent; EACTS: European Association for Cardio-Thoracic Surgery; ESC: European Society of Cardiology; EXPLORE: Evaluating XIENCE and Left Ventricular Function in Percutaneous Coronary Intervention on Occlusions After ST-Segment Elevation Myocardial Infarction; IMPACTOR-CTO: Impact on Inducible Myocardial Ischemia of PercutAneous Coronary InTervention versus Optimal Medical TheRapy in Patients with Right Coronary Artery Chronic Total Occlusion; IVUS: intravascular ultrasound; J-CTO: Japanese Multicenter CTO Registry; LAST: limited antegrade subintimal tracking; OAT: Occluded Artery Trial; PCI: percutaneous coronary intervention; PTCA: percutaneous transluminal coronary angioplasty; REVASC: A Randomized Trial to Assess Regional Left Ventricular Function After Stent Implantation in Chronic Total Occlusion; STAR: subintimal tracking and re-entry; STRAW: Subintimal TRAnscatheter Withdrawal; SVG: saphenous vein graft

in regional left ventricular function) or combined endpoints (including myocardial infarction [MI] and need for urgent revascularisation) because of the limited number of patients that they were able to recruit. The neutral results in the largest of them, the DECISION-CTO (Drug-Eluting Stent Implantation Versus Optimal Medical Treatment in Patients With Chronic Total Occlusion) trial<sup>63</sup>, might be, in part, explained by a considerable crossover between groups and by the treatment of all significant lesions in non-occluded arteries after randomisation.

Furthermore, like most interventional trials with PCI compared to medical therapy, all CTO trials suffered from the bias of selecting patients with good left ventricular (LV) function and excluding highly symptomatic patients. Unlike the EXPLORE<sup>65</sup> (Evaluating XIENCE and Left Ventricular Function in Percutaneous Coronary Intervention on Occlusions After ST-Segment Elevation Myocardial Infarction) and REVASC<sup>67</sup> (A Randomized Trial to Assess Regional Left Ventricular Function After Stent Implantation in Chronic Total Occlusion) RCTs, multiple larger registries of CTO recanalisation have shown improvements in regional wall motion and overall LV ejection fraction after CTO success, with the greatest improvement in patients with lower LV function<sup>68,69</sup>. A recent positron emission tomography imaging study has also demonstrated an improvement in absolute perfusion in the remote myocardium, mirroring the perfusion increase in the CTO territory and confirming the possibility of a beneficial effect of CTO recanalisation even on the myocardium subtended by the donor artery<sup>70</sup>.

This unsurmountable selection bias, funding issues and the practical difficulties of using a sham procedure in the control arm to avoid the placebo effect makes the feasibility of future randomised CTO trials challenging. The recent downgrade from a IIa to IIb indication for CTO recanalisation in the December 2021 American College of Cardiology/American Heart Association/ Society for Cardiovascular Angiography and Interventions (ACC/AHA/SCAI) Guideline for Coronary Artery Revascularization<sup>71</sup> reflects the disappointing RCT results.

These guidelines have also restricted the use of PCI in CCS in general, focusing instead on medical therapy for angina control. The recently published ISCHEMIA (International Study of Comparative Health Effectiveness with Medical and Invasive Approaches) trial<sup>72</sup> showed that patients with proven ischaemia randomised to revascularisation with PCI or CABG vs medical therapy had similar adverse events at 3.7 years, including mortality. Lack of complete

### Table 1. Randomised trials and main registries comparing CTO recanalisation with medical treatment and/or successful vs unsuccessful CTO recanalisation.

Trial/ authors	Study design and period	Number of patients	Comparators	Cohort	Endpoints	Results	Other findings and comments
REVASC <sup>67</sup>	RCT (2007-2015)	205	CTO PCI vs OMT	Stable patients undergoing CTO PCI	Primary: cMRI assessed segmental wall thickening in the CTO territory at 6 months.	No differences in primary endpoint and LV indexes.	Patients with SYNTAX score <13 had significant improvement
					Secondary: regional wall motion in the CTO territory; LVEDV, LVESV and LVEF; clinical outcomes at 12 months.	Significantly lower MACE at 12 months in the PCI group (driven by repeat interventions).	in segmental wall thickening with CTO PCI.
EXPLORE <sup>65</sup>	RCT (2007-2015)	304	CTO PCI vs OMT	STEMI patients with non-culprit CTO	Primary: cMRI-assessed LVEF and LVEDV at 4 months.	No difference in primary endpoint.	No difference in MACE at 4 months. Procedural
					Secondary: infarct size and regional myocardial function.	LVEF significantly higher in LAD CTO subgroup when treated with PCI.	success 77% (investigator-reported).
EURO-CTO <sup>62</sup>	RCT (2012-2015)	396	CTO PCI + OMT vs OMT alone	Symptomatic patients with ≥1 CTO in a large epicardial vessel. Myocardial viability assessed in case of regional myocardial dysfunction. All significant non-CTO lesions treated >4 weeks before randomisation.	Primary (at 12 months): changes in health status subscales as assessed by SAQ. Secondary (at 12 months): changes of EQ-5D and CCS Angina Score, MACE, stent thrombosis, cerebrovascular events, hospitalisation for cardiac reasons.	Greater improvement in angina frequency, QoL and complete freedom from angina with PCI.	Procedural success 86.6%. No difference in MACE.
IMPACTOR- CTO <sup>64</sup>	RCT (2010-2014)	72	CTO PCI + OMT vs OMT alone	Patients with isolated RCA CTO	Primary: changes in myocardial ischaemia at 12 months (assessed with adenosine stress cMRI). Secondary: changes in 6-min walk distance, QoL (SF-36) and MACE (composite of all-cause death, MI and unplanned revascularisation) at 12 months.	Primary outcome significantly better in PCI group. 6-min walk distance and QoL improved in PCI group and not in OMT group. No difference in MACE.	Angiographic success rate 83%.
DECISION- CTO <sup>63</sup>	RCT (2010-2016)	815	CTO PCI + OMT vs OMT alone	De novo CTO in large epicardial vessels with silent ischaemia, stable angina or ACS (not	Primary (median FU 4 years): composite of death from any cause, MI, stroke or any revascularisation.	No differences between groups.	19.6% in OMT group crossed over to PCI within 3 days after randomisation.
				STEMI)	Secondary: individual components of the primary endpoint, bleeding, stent thrombosis and QoL (EQ-5D and SAQ).		All significant non-CTO lesions revascularised after randomisation. <i>Post hoc</i> power of the study 63.6%.
COMET-CTO <sup>66</sup>	RCT (2015-2017)	100	CTO PCI + OMT vs OMT alone	Stable angina and/or myocardial	Primary (median FU 275 days): QoL by SAQ score.	Significant improvement in all five SAQ domains	No difference in the secondary endpoint
				ischaemia and/or viability in akinetic regions in the territory of CTO	Secondary: all-cause mortality and MACE (non-fatal MI, recurrent revascularisation with PCI/CABG).	in CTO PCI group.	between groups. PCI success 94%.
Jones et al <sup>55</sup>	Observa- tional (2003-2010)	6,996 (consecutive patients enrolled in the BCIS database)	Successful vs unsuccessful CTO PCI	Consecutive CTO cases with stable angina undergoing elective PCI	In-hospital MACE (death, Q-wave MI, TVR) and MACE at 5 years (composite of MI, all-cause mortality, TVR, stroke).	Significant lower rate of all-cause mortality (4.5% vs 17.2%), TVR (11.5% vs 22.1%) and need of CABG (3.1% vs 22.1%) in successful CTO PCI arm	PCI success 69.6%. Median FU 3.8 years.
Borgia et al <sup>56</sup>	Observa- tional (2003-2009)	302 (from one tertiary centre in United Kingdom)	Successful vs unsuccessful CTO PCI	Consecutive patients undergoing an attempt of CTO PCI of a major epicardial artery	Primary: cardiac death, MACE (composite of cardiac death, MI or TVR). Secondary: single components of MACE. Quality of life at the end of FU (assessed with SAQ-UK).	Significant reduction in MACE (8% vs 20%), mainly driven by lower rate of TVR (5% vs 12.3%), with successful CTO PCI. Less physical activity limitation, rarer angina frequency and greater treatment satisfaction in CTO PCI successful group.	Median FU 4 years. PCI success 78%. DES in 100% revascularised patients.

Table 1 (cont'd). Randomised trials and main registries comparing CTO recanalisation with medical treatment and/or successful vs
unsuccessful CTO recanalisation.

Trial/ authors	Study design and period	Number of patients	Comparators	Cohort	Endpoints	Results	Other findings and comments
George et al <sup>57</sup>	Observa- tional (2005-2009)	13,443 (from the BCIS database)	Successful vs unsuccessful CTO PCI	Stable elective patients with ≥1 CTO undergoing CTO PCI	Survival (median FU 2.65 years).	Significantly improved survival in successful CTO PCI group (adjusted HR 0.72, 95% CI: 0.62 to 0.83), also after propensity score matching (HR: 0.66, 95% CI: 0.54 to 0.80).	Procedural success 70.6%. DES in 82.2% revascularised patients.
Mehran et al <sup>58</sup>	Observa- tional (1998-2007)	1,791 (3 tertiary care centres in the United States, the Republic of Korea, and Italy)	Successful vs unsuccessful CTO PCI. CTO PCI with DES vs BMS	Patients ≥1 CTO undergoing PCI at tertiary care hospitals	All-cause death, cardiac death, MI and CABG. DES vs BMS: MACE (composite of all-cause death, MI or TVR), all-cause death, cardiac death, MI, TVR and definite/probable stent thrombosis.	Significant lower all-cause mortality (HR 0.63, 95% Cl: 0.40 to 1.00), cardiac mortality (HR 0.40, 95% Cl: 0.21 to 0.75) and CABG (HR 0.21, 95% Cl: 0.13 to 0.40) in successful CTO PCI arm. MACE significantly lower in DES vs BMS (24.3% vs 36.9%), due to lower TVR (17.0% vs 31.1%).	Median FU 2.9 years. Procedural success 68%. DES in 65.9% revascularised patients. No difference in mortality or MI in unsuccessful CTO PCI who underwent CABG vs no CABG.
Goel et al <sup>59</sup>	Observa- tional (2006-2015)	549 (from a single centre in India)	Successful vs unsuccessful CTO PCI	Consecutive cases with ≥1 CTO	Primary: death, MI, repeated PCI/ CABG, recurrence/persistence of significant angina. Secondary: each individual primary endpoint and composite of death, MI and repeated PCI/ CABG.	Primary endpoint significantly better in successful CTO PCI group. No difference in secondary endpoint.	Event-free survival significantly better in complete vs incomplete revascularisation group.
Tomasello et al <sup>60</sup>	Observa- tional (2008-2009)	1,777 (from IRCTO registry)	CTO PCI vs OMT or CABG	≥1 CTO in a large epicardial vessel	One-year MACCE (a composite of cardiac death, stroke, and acute MI), all-cause death and rehospitalisation due to cardiac cause (new ischaemic events, heart failure).	Significantly higher rate of cardiac death and MACCE in OMT and CABG groups. Higher rates of stroke in CABG. Higher rate of acute MI and rehospitalisation in OMT group.	After propensity score matching, significantly lower rates of MACCE, acute MI, death and rehospitalisation in PCI group vs OMT/CABG groups. Angiographic PCI success 75.1%.
Park et al <sup>61</sup>	Observa- tional (2003-2012)	1,547 (from a single centre in the Republic of Korea)	CTO PCI vs OMT	CTO patients with angina or silent ischaemia	Primary: cardiac death at 10 years. Secondary: all-cause death, acute MI and any revascularisa- tion at 10 years.	Primary and secondary endpoints significantly lower in PCI group, also after propensity score matching.	Cardiac death and all-cause death significantly lower in successful vs failed CTO PCI. No difference in cardiac death and all-cause death in failed PCI vs OMT.
score; CI: confic Chronic Total O drug-eluting st ST-Segment Ele Medical TheRap end-diastolic vo cardiovascular Left Ventricular	dence interval; cN cclusion; CTO: ch ent; EQ-5D: Euro evation Myocardia by in Patients wit blume; LVEF: left events; MI: myoc Function After S	MRI: cardiac mag rronic total occlus Qol 5 dimensions al Infarction; FU: h Right Coronary ventricular ejecti ardial infarction; tent Implantatior	netic resonance im sion; DECISION-CTC questionnaire; EXF follow-up; HR: haza Artery Chronic Tota on fraction; LVESV: OMT: optimal med n in Chronic Total O	aging; COMET-CTO: Randomis ): Drug-Eluting Stent Implanta 2LORE: Evaluating XIENCE and ard ratio; IMPACTOR-CTO: Imp; 11 Occlusion; IRCTO: Italian Re; left ventricular end-systolic v ical therapy; PCI: percutaneou	I stent; CABG: coronary artery bypass g sed Controlled Comparison of Optimal tion Versus Optimal Medical Treatmer I Left Ventricular Function in Percutan act on Inducible Myocardial Ischemia d gistry of Chronic Total Occlusions; LAD olume; MACCE: major adverse cardiac s coronary intervention; QoL: quality of artery; RCT: randomised controlled tria	Medical Therapy with Percuta ti in Patients With Chronic To eous Coronary Intervention or of PercutAneous Coronary InTe : left anterior descending; LVI and cerebrovascular events; i life; REVASC: A Randomized	aneous Recanalization of tal Occlusion; DES: Occlusions After ervention versus Optimal EDV: left ventricular MACE: major adverse Trial to Assess Regional

revascularisation in the presence of CTOs may have played a role in this disappointing outcome. The ISCHEMIA CTO substudy, presented at the American Heart Association in 2020 but not yet published, showed that 1,470 patients (47.2%) had at least 1 CTO based on computed tomography (CT) angiography (total CTO lesions 1,797; mean per patient 1.22). Procedural success of CTO PCI in the trial has not been specifically reported, but patients with CTOs

Health Survey 36; STEMI: ST-segment elevation myocardial infarction; TVR: target vessel revascularisation; UK: United Kingdom

assigned to the invasive strategy more often underwent CABG than PCI when compared to the group without CTOs. CTO patients in the conservative strategy arm received more antianginal agents. At 4 years, patients with CTOs had higher cardiovascular death than patients without a CTO (5.2% vs 2.6%; p=0.003). As in the main trial, the invasive strategy in patients with CTOs was associated with more procedural MI (3.1% vs 1.2%) but a reduced risk of

spontaneous MI (4.8% vs 8.6%) when compared to the conservative strategy. Quality of life, angina frequency and the Seattle Angina Questionnaire (SAQ)-7 summary score were improved in the invasive strategy regardless of the presence of a CTO.

The relatively short duration of follow-up might influence the neutral effect of CTO recanalisation on mortality73-75. The STICH (Surgical Treatment for Ischemic Heart Failure) trial was negative for its primary endpoint at 5 years<sup>76</sup> but showed a statistically significant benefit of revascularisation with CABG in patients with multivessel disease and reduced LV ejection fraction at 10 years<sup>77</sup>. Park et al similarly demonstrated the importance of long-term follow-up in CTO PCI, with no difference in all-cause death, cardiac death, acute MI or any revascularisation at 3 years in patients with successful CTO PCI compared to a propensity score-matched medical therapy arm but with a significantly better outcome in the CTO PCI group at 10-year follow-up<sup>61</sup>. The late mortality benefit of CTO recanalisation can be explained by disease progression and acute occlusion of the donor vessel impairing collateral flow to the CTO artery and compromising a larger territory (double jeopardy phenomenon)<sup>78</sup>. There are countless anecdotal reports of a recanalised occluded artery that protected and avoided infarction in the donor vessel, which may make CTO recanalisation prognostically more beneficial than angioplasty of an equally important subtotally occluded artery.

This potential benefit, however, did not translate into a favourable mortality trend in the randomised CTO trials, in ISCHEMIA or in other PCI vs medical therapy randomised trials. In their Editorial to The New England Journal of Medicine on the ISCHEMIA trial, Antman and Braunwald concluded that "patients with stable ischemic heart disease who fit the profile of those in ISCHEMIA and do not have unacceptable levels of angina can be treated with an initial conservative strategy. However, an invasive strategy, which more effectively relieves symptoms of angina, is a reasonable approach at any point in time for symptom relief"79. Since symptoms are the main drive for CTO recanalisation, it is important to know that they are often peculiar in patients with CTOs. Many patients with CTO come to medical observation because of the development of an acute syndrome in another artery or because of incidental findings, such as silent electrocardiogram (ECG) or echocardiographic abnormalities in routine examinations. Patients with CTO often deny symptoms altogether and you must dig deeply into the patient's history to find activities that they could previously effortlessly perform and now avoid, attributing the deterioration to "old age" or "lack of training", excuses that became more frequent after the repeated lockdowns of the COVID-19 era. Symptoms are described as classical angina in less than 1/3 of cases, while the patient is more likely to indicate chest discomfort, breathlessness or general fatigue as reasons to stop exercising<sup>80</sup>. Multiple studies have shown objective changes in exercise capacity confirmed by cardiorespiratory tests<sup>81,82</sup>. Dyspnoea, present in 30-50% of CTO patients, improved in 70% and disappeared in 42% of patients after successful recanalisation in the controlled OPEN CTO (Outcomes, Patient Health Status, and Efficiency IN Chronic Total Occlusion Hybrid Procedures) registry<sup>83</sup>. The results of ISCHEMIA also drive scepticism on the usefulness of provocation imaging tests. Still, in the absence of necrotic changes (O-waves or, better, >50% subendocardial late gadolinium enhancement [LGE] seen on cardiac magnetic resonance [CMR]), testing with provocation imaging tests (stress echocardiogram, CMR or nuclear scan) should be considered in patients with an impaired exercise capacity not explained by other comorbidities (lung disease, arthrosis, etc.). In principle, with success rates now above 80% even for the most complex occlusions and improved complication rates, patients with firm indications for recanalisation should be offered this therapy option. Figure 2 suggests general rules for patient screening for CTO recanalisation. Among the preliminary imaging tests, great emphasis is placed on CMR as the gold standard to detect fibrosis. The presence of full thickness (>50%) LGE is not an absolute contraindication to CTO recanalisation if the extension of the scar is obviously smaller than the supplied territory<sup>84-89</sup>. Superimposed ischaemia (a perfusion defect seen only after injection of adenosine/regadenoson involving segments without full thickness infarction based on LGE) can help but interpretation remains subjective and, when symptoms appear convincing from history, other confirmatory provocative tests more sensitive for ischaemia detection may be required. Heart Teams must also give recommendations for surgery or PCI. While disease complexity in other territories should always be taken into account, the decision should not be solely influenced by the punitive score given in SYNTAX to occluded segments<sup>90-92</sup>.

#### Preparing the patient for a CTO procedure

It is uncommon that patients receive a separate specific consent form for CTO recanalisation. CTO procedures require double arterial punctures in more than 70% of cases (always when collaterals arise from the contralateral vessel) and, with an average duration >90 minutes, are at least 3-4 times longer than most PCI procedures. Such procedures deserve a more detailed description than a generic PCI consent form. Renal function must be carefully checked, especially in diabetic patients. If the patient does not experience severe prolonged hypotension and appropriate hydration is maintained throughout the procedure, a total amount of contrast of less than 4 times the glomerular filtration rate in ml/min is unlikely to cause contrast-induced acute kidney injury, let alone permanent dialysis<sup>93-96</sup>. However, blood loss during a long procedure with 2 access sites is often unavoidable and may increase the risk of renal damage<sup>97</sup>.

Multiple scores have been developed to grade CTO complexity **(Table 2, Supplementary Figure 1)**<sup>98-110</sup>. There is convincing evidence that scores can predict procedure duration and possibly help in the selection of patients that should be handled only with support from a dedicated CTO operator. Their accuracy in the prediction of success and complications in individual patients is more questionable because the results, derived from the patient characteristics and operator skills in the database used to develop and validate the scores, may not be generalisable to CTO operators of different

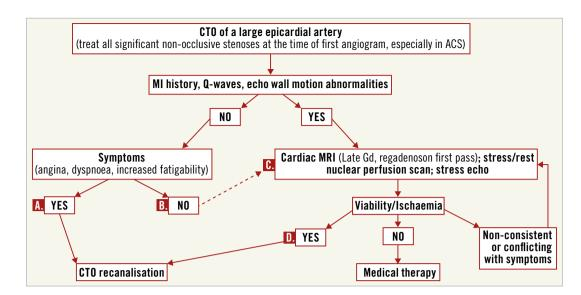

**Figure 2.** Indications for CTO recanalisation: a pragmatic stepwise approach to confirmatory non-invasive tests. A) If symptoms persist after maximally tolerated anti-anginal therapy. B) The negative results of the ISCHEMIA randomised trial have challenged this practice, supported by previous guidelines and results of large multicentre registries. C) Selection based on local availability and expertise. D) Consider possible prognostic role based on size of ischaemia. ACS: acute coronary syndromes; CTO: chronic total occlusion; Gd: gadolinium; ISCHEMIA: International Study of Comparative Health Effectiveness with Medical and Invasive Approaches; MI: myocardial infarction; MRI: magnetic resonance imaging

levels of experience. Furthermore, scores mostly attribute the same points to all the statistically significant predictive variables, irrespective of the magnitude. We encourage keeping generic percentages in the consent form, with percentages of success ranging between 70 and 95% and major complications between 0.1% and 5%<sup>111-116</sup>. This will allow the operator to adjust the estimates to the specific anatomy of the occlusion and his/her expectations of success in reopening the vessel. The general principle is that the patient should be made aware that, unlike for most PCI procedures that have a success rate close to 100%, failure is rare but still possible. A similar approach can be recommended for complications. The consent form (Supplementary Appendix 1) should list, in detail, the specific risks of CTO recanalisation. It will be up to the operator to fine-tune numbers, according to the likelihood that aggressive CTO techniques with higher complication rates (ADR, retrograde) will be required. With the increase in immediate success, "investment procedures" of partial recanalisation without stent placement in preparation for a second attempt are now less common but it is important to indicate this possibility to the patient at the outset. Puncture site complications remain among the most frequent types of complication. If the procedure complexity or the operator's experience suggest that a bifemoral or a radial-femoral approach is required, the operator should apply all the available technical refinements learned from transcatheter aortic valve implantation (TAVI)117-121 to avoid complications (puncture after fluoroscopic screening of the femoral head and under ultrasound guidance, knowledge of anatomy based on CT angiography or contralateral injection from the radial using a 125 cm long catheter). It should be mentioned that for long procedures, which require high doses of heparin (activated clotting time

>250 sec. for antegrade, >300 sec. for retrograde), a substantial risk of haematomas still remains. A final confirmation of successful haemostasis of the femoral puncture after the use of closure devices with contralateral injection takes advantage of the bilateral approach routinely required for CTOs. With modern X-ray systems the radiation dose for most CTO procedures is far below the 5 Gy threshold where minor skin damage can be expected<sup>122-127</sup>. Still, the use of a low frame rate during fluoroscopy and angiography, avoiding too small field of views and too skewed projections, is helpful in reducing stochastic damage, especially for young and/or heavy patients, as well as the operator's dose, a sensitive issue after the recent reduction in the maximal allowed eye dose (20 mSv/year) prompted by the new EU regulations. CTO recanalisation is, by definition, an elective procedure and starting a P2Y<sub>12</sub> inhibitor before the procedure allows an effective concentration to be reached when stents are implanted. There are no specific randomised trials that suggest whether the intensity and duration of antiplatelet treatment should be modified for CTO procedures and results from existing observational studies are conflicting<sup>128,129</sup>. An individualised approach is often applied based on a combination of existing scores of bleeding and recurrent ischaemia and specific procedural CTO characteristics (length of stented segment, long subintimal tracking, less than TIMI [Thrombolysis In Myocardial Infarction] 3 post-procedural flow)128,130-133.

#### Progress in antegrade recanalisation

Techniques of antegrade CTO PCI are divided into 2 groups: (I) antegrade wire escalation/de-escalation and (II) antegrade dissection and re-entry **(Central illustration)**.

г
Ľ
5
Ħ
e
2
æ
ION
=
$\sim$
0
N
2022
÷.
2
S
2;18: <b>535</b>
ப்
-561
1

æ
2
5
0
SCC
Ĩ
S
8
≞
pa
re
ď

CASTLE <sup>98</sup>	CASTLE <sup>98</sup>	J-CT0*100	PROGRESS-CTO <sup>99</sup>	RECHARGE*103	<b>CL</b> <sup>102</sup>	<b>ORA</b> <sup>101</sup>	Ellis et al <sup>107</sup>	W-CT0 <sup>106</sup>	E-CT0 <sup>110</sup>	CT-RECTOR <sup>108</sup>	KCCT^109
Tortuosity	≥2 pre-occlusive bends of >90° or ≥1 bend >120° or unseen	1 bend >45° within the occlusion	2 bends >70° or 1 bend >90°proxi- mal to the occlusion	1 bend ≥45° within the occlusion			Proximal or retrograde >90° bend	Bend ≥45° proximal or within the occlusion	Bend ≥45° within the occlusion	Bend ≥45° throughout the occlusion route	Bend >45° within the occlusion
Stump	Blunt/invisible	Blunt	Proximal cap ambiguity	Blunt	Blunt		Proximal cap ambiguity	Blunt	Blunt	Blunt	Blunt
Calcifications	Severe (>50%)	Any		Апу	Severe		Moderate-severe	Any		≥50%	Severe or extremely severe
Length	≥20 mm	≥20 mm		≥20 mm	≥20 mm		>10 mm	>20 mm	≥20 mm		≥15 mm
Prior CABG	٩			<	۲						
Previous attempt		<								~	<
Age (years)	≥70					≥75					
Landing zone				Diseased			Poor distal target				
Collaterals			Interventional (absence)			Rentrop <2	Straight/moderate corkscrew without kinks/tight corkscrew and/or kinked	Rentrop <2			
CTO location			Left circumflex		Non-LAD	Ostial	Ostial				
Prior MI					~						
Operator's experience							٩		<100 CT0-PCI		
CTO duration										≥12 months or unknown	≥12 months or unknown
Multiple occlusion										≥2 separated by ≥5 mm	
Side branches											Proximal to the CTO
Derivation/ validation cases	14,882/5,745	324/165	521/260	590/290	1,143/514	1,073	291/145	285/123	361/179	240	426/217
Period	2008-2016	2006-2007	2012-2015	2014-2015	2004-2013	2005-2014	2014-2015	2009-2015	2007-2021	2007-2013	2007-2015
Centres	55 (Europe)	12 (Japan)	7 (USA)	17 (Europe)	2 (France)	Single centre	7 (USA and Canada)	Single centre	Single centre	4 (Europe)	4 (Republic of Korea)
Success derivation/ validation	84.5% / 87.8% (technical)	88.6% (guidewire crossing within 30 minutes)	92.9% (technical)	83%/85% (technical)	72.4% /73% (procedural)	91.9% (technical)	77.9% (procedural)	83.6% (procedural)	78.9% / 81% (proced ural)	55% (guidewire crossing within 30 minutes)	74% (procedural); 50% (guidewire crossing within 30 minutes)
Retrograde approach	20.2%	26.9%	I	I	9.3%	27.2%	22.5%	7.4%	15.4%	11.0%	13.0%

#### ANTEGRADE WIRING

To date, AW remains the most frequently used technique in contemporary CTO PCI<sup>49,134</sup>. All major CTO algorithms currently used suggest AW as a first-line approach in the case of (i) a non-ambiguous proximal CTO cap, (ii) a good quality distal vessel, and (iii) a short occlusion length (<20 mm in the hybrid algorithm)<sup>17,22,48</sup>. The presence of occluded stents indicating the arterial path also favours the antegrade option, irrespective of occlusion length<sup>20</sup>. In addition, when 1 or more of the above-mentioned conditions are not fulfilled, AW can be used for "proximal cap preparation" when there is a high likelihood that retrograde or dissection re-entry techniques will need to be used.

The use of retrograde injection of contrast medium is almost mandatory to visualise the coronary vessel distal to the occlusion, offering a roadmap during the recanalisation procedure (**Figure 3**). Lower complexity CTOs are generally crossed with AW and, considering that the rate of procedural complications is significantly lower with this technique, AW is suggested as a "first-step" approach, particularly for CTO operators at the beginning of their learning curve<sup>134</sup>. When CTO complexity increases, more complex techniques (dissection re-entry techniques and/or retrograde approaches) are usually required, which also demand greater operator experience.

The use of a microcatheter is mandatory in order to avoid dissections/subintimal tracking of the coronary vessel proximal to the CTO while manipulating progressively stiffer wires. The microcatheter allows rapid exchange of specialised guidewires during the negotiation of the occluded lesion (i.e., wire escalation) and avoids the need to modify the small distal bend already present in most preshaped dedicated wires. Furthermore, the use of a coil-based structure in the construction of microcatheters facilitates progression within the CTO body, enhancing active support and the penetration power of the guidewire (Supplementary Table 1).

Guidewires used for contemporary antegrade wiring reflect different modalities of tissue tracking and can be divided into 3 categories (**Supplementary Table 2**):

- Tapered polymer-jacketed wires used for soft tissue tracking. These are low tip-load wires with tip diameters of 0.008-0.009" that allow the wiring of CTO lesions with prevalent cholesterolrich or fibro-fatty elements.
- 2. Intermediate tip-load guidewires with enhanced torqueability, made to negotiate fibrous and fibrous-calcific intimal plaques. Good examples are the tapered guidewires of the Gaia family (Asahi Intecc) with a composite core that allows enhanced control within the occlusion. In addition, polymer-jacketed untapered guidewires (e.g., Pilot 200 [Abbott Vascular], Gladius EX [Asahi Intecc], Raider [Teleflex], etc.) can be used antegradely, in case the vessel course is uncertain.
- 3. High tip-load guidewires are used to penetrate heavily calcified proximal CTO caps (e.g., Confianza 12g [Asahi Intecc], Hornet 14g [Boston Scientific], Warrior [Teleflex], Infiltrac [Abbott Vascular], etc.). The recommended use involves "puncturing" the first few millimetres of the proximal, often calcified, CTO cap, followed by downgrading the guidewire to a lower tip-load in order to reduce the risk of wire exit.

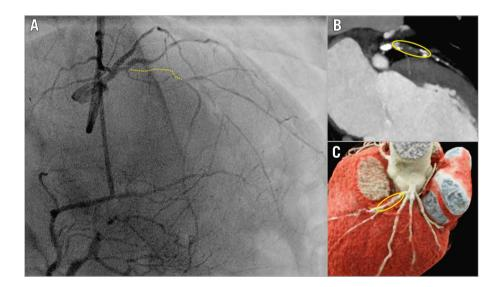

**Figure 3.** Role of dual injection in antegrade CTO PCI. A) Dual injection is fundamental to highlight the length (>20 mm) of a CTO of the mid LAD (yellow dotted line), in order to visualise not only the proximal, but also the distal coronary bed (distal LAD in this case retrogradely filled from RCA-septal collaterals). B & C) MSCT showing the proximally occluded LAD segment (indicated in a yellow circle). Note the presence of calcium at the proximal and distal end of the occlusion, while the midsegment appears spared. The preintervention MSCT allows the operator to anticipate potential difficulties. In this case, it might be expected that appropriate changes in guidewire stiffness (step-up/ step-down) through the microcatheter are required. CTO: chronic total occlusion; LAD: left anterior descending artery; MSCT: multislice computed tomography; PCI: percutaneous coronary intervention; RCA: right coronary artery

#### **Parallel wiring**

The parallel wire technique can be used in case of failure of direct AW<sup>17</sup>. Instead of withdrawing the first wire that enters into the subintimal space, a second guidewire is introduced within the CTO segment "parallel" to the first one (which works as a reference for the operator) and is used to penetrate the distal cap. A contemporary modification of this historical technique is performed using a DLMC, which facilitates the interchange between the 2 guidewires (Central illustration, Supplementary Figure 2)<sup>135</sup>.

#### ANTEGRADE DISSECTION RE-ENTRY

A long-segment occlusion significantly decreases the possibility of successful antegrade intimal tracking ("true-to-true lumen wiring"). This is especially true if there is tortuosity making the vessel course uncertain within the occlusion<sup>17,48</sup> or if calcifications deflect the wire during advancement. Controlled use of the subintimal space mandates the utilisation of a dedicated re-entry device, namely the Stingray balloon (**Central illustration, Figure 4**), in a stepwise fashion: (i) after angiographic confirmation of the antegrade subintimal wire tracking, (ii) the Stingray balloon is advanced into the subintimal space distal to the occluded segment, (iii) the inflation of 2 small parallel balloons enhances stability of position and wire direction during puncture, (iv) a high tip-load guidewire (e.g., Stingray guidewire, Hornet 14g; Confianza Pro 12g, etc.) can be used to establish a focal false-to-true luminal communication, (v) the high tipload guidewire can be advanced towards the distal vessel after the re-entry ("stick-and-drive") or exchanged for a polymer-jacketed intermediate tip-load guidewire after puncturing ("stickand-swap", e.g., with a Pilot 200)136. The ADR can be used as a first- (intentional) or second-line (bailout) crossing technique<sup>47</sup>. A small randomised trial (CrossBoss First Trial), using a dedicated catheter that can be screwed within the occlusion to create a small, controlled subintimal track for the Stingray, failed to show improved success or reduced time to crossing<sup>137</sup>. The larger RECHARGE (REgistry of CrossBoss and Hybrid procedures in FrAnce, the NetheRlands, BelGium and UnitEd Kingdom) registry observed a primary success rate of this procedure among ADR experts of 66%, reaching 86% when other routes, including retrograde, were used<sup>138</sup>. This indicated that ADR can be a useful addition to the CTO technical armamentarium but that it is not a stand-alone technique in most cases.

As an alternative to the Stingray system, a contemporary DLMC can be used to perform ADR. The monorail port is loaded over the subintimal guidewire while a stiff, high tip-load guidewire is used through the more proximal over-the-wire port to achieve distal re-entry (**Figure 5**). The ReCross (IMDS) is the only available DLMC with 2 over-the-wire lumen and 3 distal exit ports, 2 of the latter being placed in opposite directions, potentially allowing re-entry in the vessel lumen with 1 of the 2 guidewires used<sup>139</sup>.

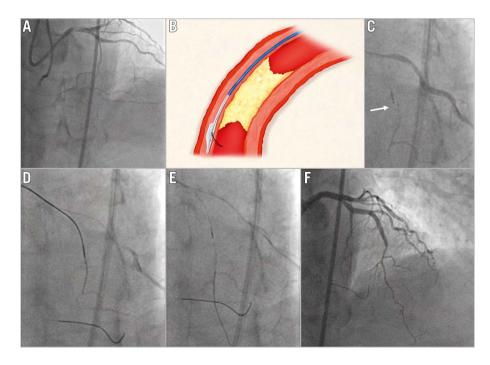

**Figure 4.** Antegrade dissection re-entry using the Stingray balloon. *A*) Clinical case of a chronically occluded LAD. *B*) Schematic representation of use of a Stingray balloon, positioned in the subintimal space distal to the occlusion; a wire puncturing towards the vessel lumen, in the proximity of the distal CTO cap, is used to re-enter. C) Placement of the Stingray balloon subintimally (white arrow). D) Puncture towards the distal lumen using a Confianza 12g guidewire. E) Wiring of the distal vessel using a Pilot 200 guidewire ("stick-and-swap" technique). F) Final angiographic result after stent implantation. CTO: chronic total occlusion; LAD: left anterior descending artery

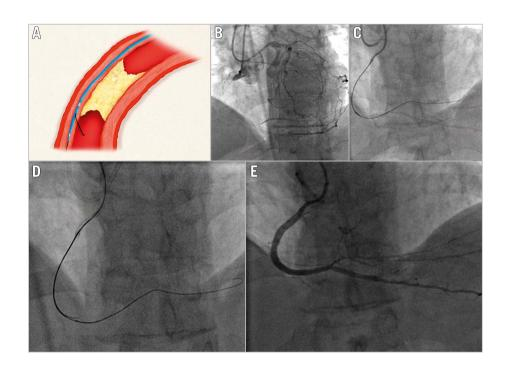

**Figure 5.** Antegrade dissection re-entry using a dual lumen microcatheter (DLMC). A) Schematic representation of use of the DLMC, advanced over the monorail port, in the subintimal space, distally to the occlusion. B) Chronically occluded RCA. C) Subintimal position of the first antegrade guidewire. D) DLMC on-site and puncture through the proximal OTW port towards the distal vessel lumen using a Confianza 12g. E) Final angiographic result. DLMC: dual lumen microcatheter; OTW: over-the-wire; RCA: right coronary artery

In particular, IVUS guidance can be used to facilitate wire reentry into the true lumen (Figure 6, Figure 7). The ultrasound probe is positioned subintimally (first guidewire) with direct visualisation of the extra- and intraplaque space, redirecting a second stiff wire with a larger bend from extra- to intraplaque, reaching the distal true lumen. It must be acknowledged that IVUS-guided re-entry is an extremely complex technique, limited to a small number of elite operators and not routinely used for re-entry in most centres.

#### **Proximal cap ambiguity**

Proximal cap ambiguity has been previously defined as the inability to unequivocally determine the proximal entry point into a CTO, due to the presence of side branches, vessel tortuosity, or

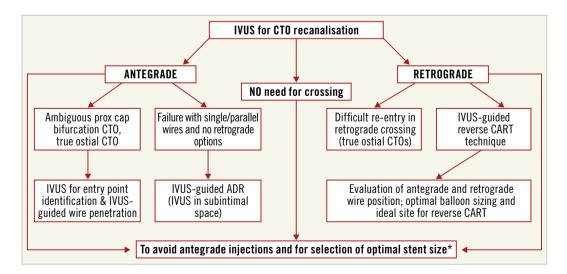

**Figure 6.** Potential applications of IVUS in CTO PCI. \*Consider also predictors of lumen area enlargement after CTO recanalisation (perimedial high echoic band, occlusion duration >3 months, poor collateral flow, statin use, LAD occlusion and absence of moderate/severe calcifications)<sup>174,178-180</sup>. ADR: antegrade dissection re-entry; CART: controlled antegrade and retrograde tracking; CTO: chronic total occlusion; IVUS: intravascular ultrasound; LAD: left anterior descending artery; PCI: percutaneous coronary intervention; prox: proximal

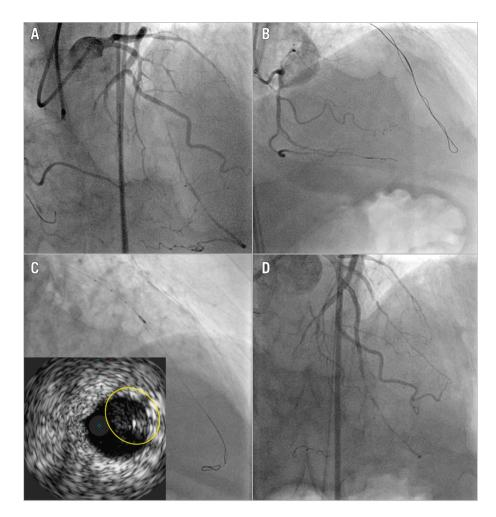

**Figure 7.** *IVUS-guided antegrade re-entry. A) Angiography of a CTO of the proximal LAD. B) A knuckled Fielder XT-wire advanced distal to the CTO. C) IVUS confirms the subintimal distal position of the knuckled wire and facilitates re-entry into the true distal lumen using a Confianza 12g guidewire (yellow circle). D) Final angiographic result. CTO: chronic total occlusion; IVUS: intravascular ultrasound; LAD: left anterior descending artery* 

a flush ostial coronary artery occlusion that prevents the engagement of the guide catheter  $^{140}$ .

When there is an ambiguous proximal CTO cap with a side branch (SB) at the site of the occlusion, antegrade IVUS-guided wiring can be performed. The ultrasound probe is advanced into the SB and used to visualise the ostium of the occluded artery. A second wire can be advanced to puncture the cap under realtime IVUS visualisation of the wire's position (Central illustration, Figure 6, Figure 8).

In the absence of a suitable SB to accommodate the IVUS catheter, initiation of a dissection plane proximal to the CTO cap ("move-the-cap" techniques) (Central illustration, Figure 9) may be needed to safely start subintimal tracking within the unknown arterial course<sup>141</sup>:

 Balloon-assisted subintimal entry (BASE) (Figure 9B, Figure 9D): a slightly oversized balloon is dilated immediately proximal to the CTO in order to create focal disruptions of the intimal layer which allow communication between the vessel lumen and the extraplaque space, allowing wire passage in this space. In the case of an SB proximal to the occlusion, a modified version of this technique (side-BASE) can be used to reduce the risk of SB loss and to facilitate the entry of a polymer knuckled wire into the subintimal space<sup>142</sup>.

- Carlino technique<sup>143</sup> (Figure 9C, Figure 9D): microinjections of contrast through the tip of a microcatheter positioned immediately proximal to the CTO, using focal hydraulic dissection as a tool of proximal cap disruption, as well as vessel course definition.
- 3. "Scratch-and-go" technique<sup>141</sup> (Figure 9A, Figure 9D): direct use of a high tip-load penetrative guidewire to puncture into the extraplaque space, proximally to the occluded segment. The guidewire is exchanged over a microcatheter to a polymer-jacketed one, which is advanced forward as a "knuckled" wire.

#### Advances in retrograde recanalisation

The concept of reopening a CTO using retrograde access was already proposed by Geoffrey Hartzler using a degenerated or occluded distal bypass connection and became a more universal option with septal wire passage, proposed by Osamu Katoh in 1998. It took another 5 years to establish a systematic approach resulting in the early technique of CART<sup>144</sup> and then further

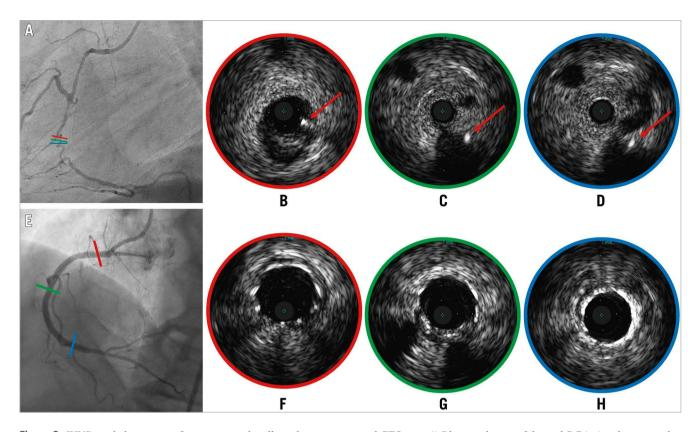

**Figure 8.** *IVUS-guided puncture of an angiographically ambiguous proximal CTO cap. A) Blunt occlusion of the mid-RCA. A right ventricular branch allows insertion of an IVUS probe with its piezoelectric crystal positioned at the CTO ostium; coloured lines indicate the position of IVUS cross-sections. B - D) A Gaia third guidewire (Asahi Intecc) (red arrows) punctures, under IVUS guidance, the proximal (B), the mid (C) and the distal (D) segment of the CTO. E) Final angiographic result after deployment and expansion of multiple stents from the third segment to the ostium guided by repeated IVUS runs; coloured lines indicate the position of IVUS cross-sections confirming optimal expansion (F - H, respectively, from proximal to distal segment). CTO: chronic total occlusion; IVUS: intravascular ultrasound; RCA: right coronary artery* 

dissemination outside of Japan **(Table 3)**<sup>26,145,146</sup>. This approach often required the dilatation of septal collaterals. Further development towards today's standards included the development of dedicated wires and microcatheters for atraumatic collateral passage. Collateral crossing was no longer restricted to septal connections, with about a third of retrograde recanalisations performed through epicardial collaterals<sup>21,134,147</sup>.

#### COLLATERAL ASSESSMENT AND SELECTION

The first and most important step when considering the retrograde approach is the selection of an "interventional" collateral pathway. There are more than 20 individual pathways described<sup>148,149</sup>. Recently presented scores that predict a successful collateral passage emphasise the relevance of the collateral connection size (CC)<sup>150</sup>, and the tortuosity of the collaterals<sup>149,151,152</sup>, but another important factor is the operator's experience. If septal and epicardial collaterals coexist, the septal pathway should be preferred because it is less prone to catastrophic perforations requiring complex sealing manoeuvres.

#### **COLLATERAL WIRING**

A general rule for the retrograde approach is that extreme caution is necessary to avoid any damage to the collateral donor vessel and the fragile collaterals. Septal surfing or selective injection are 2 basic approaches to identify septal collaterals. They are often a subject for discussion but they can coexist in daily practice. Septal surfing leads to perforation in 25% of all attempted collaterals, without clinical consequence in most cases<sup>153</sup>. If there is a high degree of tortuosity in a septal, it is wise to start with a selective injection through a microcatheter. It is unanimously agreed that surfing is not advised for epicardial collaterals, where we must have a precise idea of the vessel course, best obtained in multiple viewing angles.

#### MICROCATHETER PASSAGE

After collateral wire passage, a microcatheter needs to be advanced into the distal coronary just beyond the distal cap<sup>154</sup>; this is normally achieved by holding the distal wire and rotating/ advancing the microcatheter. Balloon dilatation of the septal channel with small 1.0-1.25 mm diameter balloons at a low pressure of 2-4 atm is rarely required to facilitate microcatheter passage. Epicardial channels require specific care to avoid overstretching and damage. It should be noted that epicardial channels are better approached with tapered thin microcatheters such as the Caravel (Asahi Intecc) or the Turnpike LP (Teleflex)<sup>22</sup>. An important rule

#### Table 3. Retrograde recanalisation in main CTO registries.

Registry	EuroCTO*195	PROGRESS-CTO*196	J-CT0^147	OPEN-CTO*197	RECHARGE^138
Period	2008-2012	2012-2018	2014-2015	2014-2015	2014-2015
Number of patients	1,395	1,505	2,596	1,000	1,253
RW successful	31.2%	24%	16.3%	10.3%	28%
RDR successful	-	-	-	24.6%	1.3%
Reverse-CART	16%	52%	62.4%	-	67%
CART	13.9%	2%	0.7%	-	1.7%
Kissing/touching wires	22%	-	17.7%	-	-
Others/unknown	17%	7%	-	-	-
Septal collaterals	65.3%	61%	55.3%	65%	74%
Epicardial collaterals	13.8%	25%	19.6%	24%	22%
SVG/mammary graft	3.9%	14%	6.8%	11%	5%
Overall success (procedural)	75.3%	75.4%	88.8%	74.7%	86%
Procedural time (min)	159	-	160	147	90
Contrast volume (ml)	387	-	231	278	250
In-hospital death	0.1%	1%	0.2%	2%	0.2%
Coronary perforation (clinically significant)	1% (0.6%)	8.6% (1.7%)	(0.4%)	(2.9%)	(1.3%)
Myocardial infarction	0.4%	1.9%	1.2%	4.2%	2.2%
Mean J-CTO score	3	3.2	2	2.7	2.2

\*only patients with retrograde approach were included. ^ patients with both antegrade and retrograde approach were included. CART: controlled antegrade and retrograde tracking; CTO: chronic total occlusion; J-CTO: Japanese CTO-PCI Expert Registry; OPEN-CTO: Outcomes, Patient Health Status, and Efficiency in Chronic Total Occlusion Hybrid Procedures Registry; PROGRESS-CTO: Prospective Global Registry for the Study of Chronic Total Occlusion Intervention; RECHARGE: Registry of CrossBoss and Hybrid procedures in FrAnce, the NetheRlands, BelGium and UnitEd Kingdom; RDR: retrograde dissection and re-entry; RW: retrograde wiring; SVG: saphenous vein graft

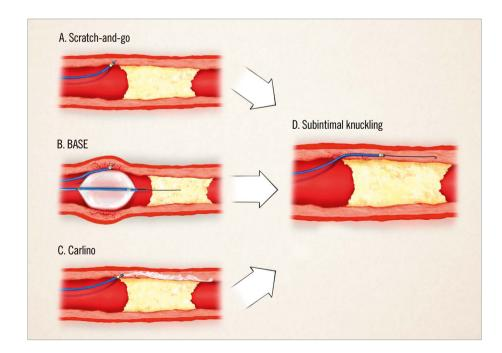

**Figure 9.** Move-the-cap techniques. In the "scratch-and-go" technique, a high tip-load guidewire is used to directly enter in the extraplaque space (A), and the tip of the microcatheter is positioned inside the subintimal space. The high tip-load guidewire is then exchanged for a polymer-jacketed guidewire, used as "knuckled" wire to advance in the subintimal space (D). In the BASE technique, a slightly oversized balloon is dilated proximally to the occluded segment, resulting in disruptions of the intimal layer (B), which can be used to enter a guidewire in the extraplaque space with the support of a microcatheter and start a knuckle (D). The Carlino technique uses contrast to create intimal disruptions (C), which can be negotiated by a guidewire as above. BASE: balloon-assisted subintimal entry

to avoid perforations related to collateral passage is to desist from forcing the microcatheter across extreme bends, especially in epicardial collaterals. If the microcatheter cannot advance, we still have the opportunity to use the distal wire as a marker wire. This technique, used in the early phases of the retrograde approach to facilitate antegrade wire direction<sup>145</sup>, reduces the need for contrast injection during the manipulation of the antegrade wire.

#### CONNECTING THE RETROGRADE AND ANTEGRADE LUMEN

The ideal course of a retrograde approach is the crossing of the retrograde wire, supported by the retrograde microcatheter, from the distal true lumen into the proximal true lumen of the occluded vessel (Central illustration). This process is threatened by the translational movement of the heart, which may cause considerable instability of the microcatheter tip. If the retrograde wire does not proceed proximally to the occlusion or enters a false lumen, the reverse CART technique should be used<sup>155</sup>. This technique requires both an antegrade and a retrograde wire positioned within the occlusion; one wire is advanced to meet the other wire. The wires need to be parallel within the occlusion at some point, moving ("dancing") together during the heartbeat. Then, a balloon is advanced over the antegrade wire to dilate the occluded segment and allow the retrograde wire to find a route into the proximal vessel<sup>156</sup> (Central illustration, Figure 10). This part of the retrograde approach can sometimes be time consuming, depending on the relative position of the antegrade and retrograde wires inside or outside of the plaque. To identify the position of the wires, IVUS is often required to decide the best strategy for connecting the 2 wires (Figure 6).

A recent expert consensus defined the evolving concepts of the reverse CART technique with more precise terms<sup>157</sup>. We may speak of the conventional reverse CART technique, with a larger balloon being the target of a retrograde wire advanced far into the CTO body. On the other hand, we have the directed reverse CART, where the concept is to advance a wire antegrade as far as possible, followed by a rather small balloon of 2.0-2.5 mm used as a target for the retrograde wire. This concept works best with modern wires, which provide excellent torque control within the occluded segment. Finally, a third type is the extended reverse CART technique – by definition, a form of retrograde dissection re-entry technique – where the operator fails to penetrate the proximal cap but can advance the retrograde wire more proximally and then the connection is made close to, but proximal to, the proximal cap.

#### **RETROGRADE DISSECTION RE-ENTRY**

Not synonymous with reverse CART, but often thought to be, is the retrograde dissection re-entry (RDR) technique<sup>48</sup> (Figure 11). With this technique, knuckled wires are tracked antegrade and retrograde until they overlap within the occluded segment, which can be quicker than a wire-based probing towards an antegrade or retrograde target. Care must be taken to avoid side branch loss if within the dissection zone<sup>158</sup>. This technique is often required when the occluded segment is long and the vessel course ambiguous. The advantage of a knuckled wire like the Fielder XT (Asahi Intecc) or the Gladius MG (Asahi Intecc) is that they are unlikely to penetrate the adventitia and, rather, follow the course of the main vessel. Likewise, some very calcified lesions can only be overcome by going around the calcium with this approach.

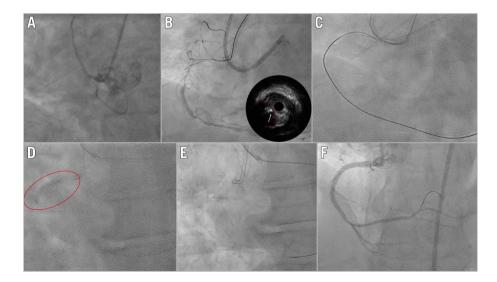

**Figure 10.** *Reverse CART. A)* Blunt occlusion of proximal RCA. B) Failed crossing of the occlusion by antegrade IVUS-guided attempt with *Asahi Intecc ULTIMATEbros 3, Gaia second and Gaia third guidewires (white arrow; the red dotted line indicates the proximal CTO cap). C) A Confianza Pro 12 guidewire (Asahi Intecc), supported by a Corsair Pro XS microcatheter (Asahi Intecc), slid inside the occlusion retrogradely, parallel to the Gaia third antegrade wire, but couldn't be steered towards the proximal lumen. D) A 2.0 mm balloon was advanced over the antegrade wire (red circle) and reverse CART was performed. E) Externalisation with RG3 guidewire (Asahi Intecc). F) Final angiographic result. CART: controlled antegrade and retrograde tracking; CTO: chronic total occlusion; IVUS: intravascular ultrasound; RCA: right coronary artery* 

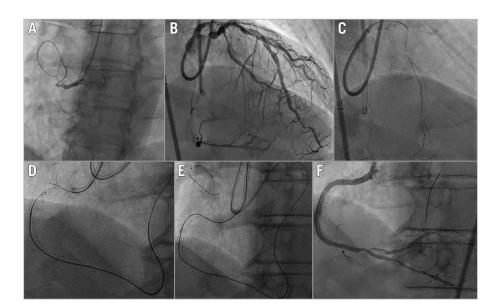

**Figure 11.** *Retrograde dissection re-entry. A)* Blunt severely calcified occlusion of the proximal RCA. B) Retrograde septal collaterals to the *RCA from the LAD. C)* Selective injection from the tip of a Corsair Pro XS microcatheter (Asahi Intecc) to choose the most suitable septal channel. D) *After collateral wire and microcatheter passage up to the distal cap of the occlusion, the knuckled retrograde wire was steered into the subintimal space. E)* The antegrade wire was advanced, creating the connection between antegrade and retrograde. F) Final angiographic result. LAD: left anterior descending artery; RCA: right coronary artery

#### EXTERNALISATION OF THE RETROGRADE GUIDEWIRE

Once the retrograde wire is passed into the true proximal vessel lumen, the next step is usually the externalisation of the wire, i.e., passage of the retrograde wire into the antegrade guiding catheter and out of the catheter through the Y-connector<sup>22</sup>. When there is significant disease of the segment proximal to the occlusion or poor alignment of the guiding catheter and the proximal vessel, a guide catheter extension can help to facilitate the wire externalisation cannot be achieved because the retrograde microcatheter is too short or does not cross the occlusion, the retrograde wire can enter the antegrade microcatheter within the guiding catheter with a tip-in manoeuvre<sup>160</sup>. Alternatively, the antegrade wire can be inserted into the retrograde microcatheter by aligning the 2 microcatheters within the occlusion or in the antegrade guiding catheter (called the bridge or rendez-vous technique).

For true ostial occlusions, precluding antegrade intubation, the wire should be advanced into the aortic root and caught by a snare through the antegrade guiding catheter. The snaring of the wire can be facilitated when the wire and the snare are both advanced into the right brachiocephalic artery.

#### SPECIFIC CTO COMPLICATIONS

The specific risk of the retrograde approach is damage to the collateral channel and/or the donor vessel. Flow-limiting dissections and thrombus formation in the donor vessel should be avoided by maintaining an activated clotting time well beyond 300 sec<sup>22</sup>, avoiding deep intubation of the retrograde guiding catheter, especially when removing the retrograde microcatheter, and using an additional safety wire along the main donor vessel for any rescue angioplasty required in case of vessel damage. Collateral perforation, especially in epicardial collaterals on the cardiac surface close to the pericardium, may cause catastrophic tamponade that is difficult to repair<sup>161-163</sup>. The perforation of septal collaterals is often self-limiting, but focal compression due to septal haematoma or localised bleeding of epicardial collaterals within a closed pericardial space after previous cardiac surgery are also life-threatening<sup>164,165</sup>. In a recent US registry, the risk of collateral perforations with high mortality was increased in post-bypass patients, which needs to be taken into account when treating this specific patient group<sup>166</sup>.

#### IVUS in CTO: more than stent optimisation

IVUS is a fundamental tool in CTO PCI (Figure 6). It can be used in the antegrade approach to facilitate wire penetration in ambiguous proximal caps or to guide a dissection re-entry strategy from the subintimal space. In the retrograde approach, it can be used for difficult re-entry in true ostial CTOs or to guide the reverse CART technique. After CTO wire crossing, IVUS is useful to distinguish intimal or subintimal guidewire tracking and helps in the presence of distal disease.

#### "STUMPLESS" CTOs

When there is a side branch sufficiently large to accommodate an IVUS probe and which is close to an ambiguous proximal cap **(Central illustration, Figure 12)**, IVUS can reveal the plaque morphology of the proximal cap and guide the choice of guidewire for the correct cap penetration. When a 7 Fr (or larger) guiding

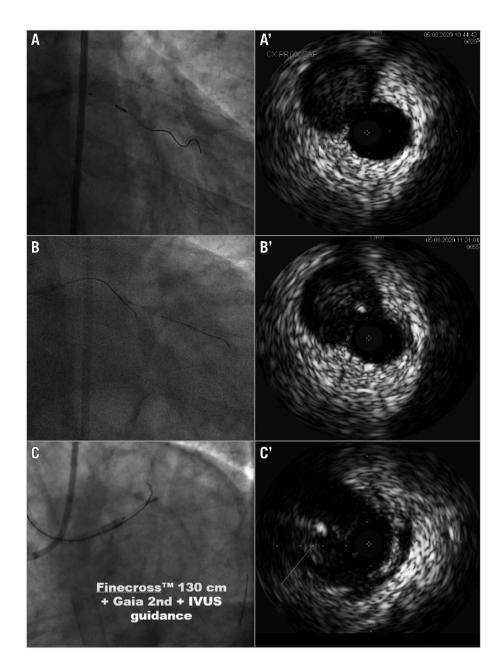

**Figure 12.** *IVUS for entry point identification and penetration. A, A') IVUS probe in side branch for identification of left circumflex CTO proximal cap. B, B') Gaia second guidewire (Asahi Intecc) too eccentric, wrong puncture. C, C') Perfect central puncture with Gaia second supported by Finecross microcatheter (Terumo) at ostial LAD. CTO: chronic total occlusion; IVUS: intravascular ultrasound; LAD: left anterior descending artery* 

catheter has been selected, the IVUS probe can be left in place in "live view" to guide the microcatheter-supported wire puncture. In some cases, the simultaneous presence of both the IVUS probe and the microcatheter is made impossible by severe disease or tortuosity of the proximal vessel, causing excessive interference. Still, the IVUS probe can be advanced after the wire puncture to confirm the correct entry point and guidewire position.

#### **IVUS-GUIDED RE-ENTRY**

If the wire has failed to cross the CTO and reached a subintimal position distal to the occlusion, antegrade injections must be strictly avoided. An IVUS probe can follow the wire and help direct a second wire to a different track starting from the proximal stump, offering real-time confirmation of its position in the distal true lumen<sup>167,168</sup>.

If this fails, the IVUS catheter can be left in the subintimal distal position together with a microcatheter. A stiff guidewire with a 45 degree bend in the last 7-8 mm (longer than usual) is then advanced to penetrate from the extra- to intraplaque space under IVUS guidance. IVUS helps to identify the most appropriate puncture site, to avoid calcific segments and segments with excessive separation between false and true lumen, and can be used to facilitate re-entry also with a conventional ADR technique using sequential insertion of IVUS followed by the Stingray positioned in the optimal site, identified with IVUS.

### IVUS FOR REVERSE CART: CORRECT POSITION, BALLOON SIZING, WIRE CONNECTION

IVUS can be of help when reverse CART fails<sup>155,156,169</sup>. When the antegrade and retrograde wires are both intraplaque or are both in the subintimal space, antegrade balloon dilatation easily creates a connection of the 2 wires in the same space.

IVUS is also helpful to identify the other 2 more difficult situations. When the antegrade guidewire is intraplaque but the retrograde guidewire is in the subintimal space, IVUS can be used to correctly identify a properly sized balloon diameter (ideally 1:1) to facilitate wire connection after inflation. Retrograde crossing is more difficult when the antegrade wire is in the subintimal space (extraplaque) but the retrograde wire is inside the plaque, which is often very calcified. Inflation of the antegrade balloon only serves to enlarge the subintimal space, increasing subintimal haematoma, but without cracking the calcium in the CTO body. Increasing the balloon size is ineffective, and IVUS can be very useful to facilitate the connection between the 2 wires, identifying a different segment with a more favourable scenario. The success in this case is usually achieved by pushing a knuckled retrograde wire in the subintimal space towards the antegrade guidewire, or using a puncture with a retrograde stiff wire from intra- to extraplaque to make both wires subintimal<sup>168</sup>.

#### DIFFICULT RETROGRADE RE-ENTRY IN TRUE OSTIAL CTOS

In true ostial occlusions, a retrograde approach is often required but it is of paramount importance to avoid advancing the wire subintimally in the left main or along the aortic wall, creating dangerous dissections.

For true ostial left anterior descending (LAD) artery CTOs, an IVUS probe placed in the ostial circumflex could confirm the retrograde guidewire position into the LAD true lumen before reaching the distal left main, avoiding a potentially catastrophic re-entry from the subintimal space and risking acute circumflex occlusion. In this situation, generally, the best solution is to try to advance the antegrade wire and go for a reverse CART distal to the bifurcation, with the guiding extension-assisted re-entry and IVUS confirmation. If this option fails, at least the operator will be ready to maintain a large balloon across the ostium of the left circumflex before deploying the stent of the LAD ostium, finishing with a controlled crush technique.

For true ostial right coronary artery CTOs, an IVUS probe can be inserted without the need for a guidewire into the aorta and steered using an appropriate guiding catheter towards the ostium. IVUS probes with lower frequency and greater penetration are preferred in these situations. Once the retrograde guidewire penetrates the ostial segment, IVUS detects the wire position and easily distinguishes if it is free in the ascending aorta or still stuck in the aortic wall (**Figure 13**).

#### IVUS FOR STENT IMPLANTATION AND OPTIMISATION

IVUS-guided stenting after the initial balloon predilatation helps to avoid contrast injections that could create or worsen antegrade or retrograde subintimal dissections. This golden rule should always apply, including techniques expected to achieve a true-to-true lumen approach. Fortunately, subintimal tracking has been shown to have no negative clinical impact at mid-term follow up<sup>170,171</sup>.

IVUS is essential to evaluate the true vessel size (media-tomedia) and to understand if there are some points of negative remodelling in which stent overexpansion can lead to vessel rupture. Optimal expansion always improves outcome after stenting<sup>172,173</sup> but its potential utility is greater after CTO stenting. A systematic underestimation of vessel size, often by as much as 1-2 mm, has been shown by Park et al<sup>174</sup> in 58 CTO patients serially restudied with IVUS 3 months after the initial CTO recanalisation. Not surprisingly, stent optimisation appears to be the strongest predictor of long-term success since the introduction of DESs in CTO interventions<sup>169,175</sup>.

In the Korean CTO Registry<sup>176</sup>, a propensity score-matched analysis between 206 IVUS-guided PCI and 201 patients undergoing angiography guidance alone showed that after 2 years, IVUS guidance led to significantly less stent thrombosis than angiography alone (0% vs 3%; p=0.014) and to a non-significant reduction in the incidence of myocardial infarction (1% vs 4%; p=0.058). The rates of major adverse cardiovascular events (MACE) were similar in both groups.

In the Korean randomised CTO-IVUS study<sup>177</sup>, 402 patients with CTOs were randomised to angio-guided vs IVUS-guided PCI after successful wire crossing of the CTO. After 12 months, MACE rates were significantly lower in the IVUS-guided group (2.6% vs 7.1%; hazard ratio 0.35; 95% confidence interval: 0.13-0.97; p=0.035). The IVUS-guided group were more likely to receive larger stents and high-pressure dilatation after stenting with greater minimal lumen diameter compared with the angiography group.

General consensus on the criteria to be followed for a safe and effective optimal stent expansion after CTO recanalisation is still lacking. The key points are the selection of the distal landing zone, avoiding excessive distal plaque burden but also resisting the temptation to extend the stented segment too far beyond the occlusion where positive remodelling after flow restoration is expected to increase lumen size and modify the estimated percent plaque burden. This is probably the most difficult, often subjective, decision during CTO recanalisation and IVUS definitely helps, distinguishing a distal small hypoperfused vessel without significant plaque burden from a severely diseased vessel needing treatment. Predictors of lumen area enlargement after CTO recanalisation have been described: occlusion duration >3 months, poor collateral flow, statin use, LAD occlusion and the absence of moderate/severe calcification, and one of these, the presence of a perimedial high echoic band, can be identified on IVUS before stenting<sup>174,178-180</sup>. There is also no agreement on vessel preparation before stenting. While no further expansion before stenting is probably needed when there is extensive subintimal tracking,

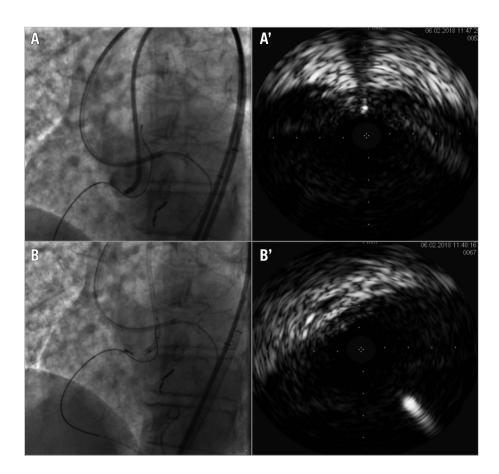

**Figure 13.** *IVUS for ostial RCA re-entry. A, A') ULTIMATEbros 3 guidewire (Asahi Intecc) retrograde crossing in aorta but IVUS shows the wire in the aortic wall . B, B') New attempt of ULTIMATEbros 3 retrograde crossing and IVUS confirmation of a correct position within the aortic lumen. IVUS: intravascular ultrasound; RCA: right coronary artery* 

a true-to-true crossing in a highly calcified segment, as is often present in CTOs, might be a good indication for high-pressure predilatation with appropriately sized balloons. CTOs were one of the few exclusion criteria in the initial registries of intravascular lithotripsy (IVL)<sup>181</sup>, but the safety shown in these registries and the fact that dilatation during delivery is performed at very low pressure (4 atm), minimising the risk of perforation, suggests a major role of IVL in stent optimisation during CTO PCI, as confirmed in successful initial series<sup>182,183</sup>. A relatively small distal stent should be selected matching the distal lumen, especially when diffuse disease is present. The more proximal stent can be larger, matching the proximal segment unless clear segments of negative remodelling are present within the occlusion. After stenting, serial ultrasound examination will detect segments of residual underexpansion guiding further high-pressure dilation with noncompliant balloons.

#### **Future developments**

Progress in CTO recanalisation has been a slow process of refinement of dedicated material, with persistent need of specific training of experienced operators. The Stingray has been the only innovative technology that has stood the test of time, enabling distal wire re-entry via a stepwise teachable procedure, but it is difficult to call it a "breakthrough" technology. Its penetration does not exceed 25% even among the highest volume users and may remain as low as 2% among other CTO operators who apply it sparingly and only as a bailout technique98,184. After failure of so many other "revolutionary" devices in the last 30 years, there is deep scepticism that a real breakthrough technology that will allow consistent success with low complications for operators with limited PCI experience will ever come. Still there are several promising programs, from the use of local collagenase to modify the lesion before crossing185,186 to the application of forward-looking lithotripsy to disrupt intraluminal calcifications187 or a bipolar radiofrequency wire system (PlasmaWire System; RetroVascular/ Asahi Intecc) for plaque ablation and channel creation inside the occlusion<sup>188</sup>. Time will tell whether effective devices fulfilling these promises will be developed. Aside from massive calcification of the lesion, "ambiguity" of the CTO course is the main enemy now that very effective stiff wires can be steered within the occlusion. In peripheral revascularisation and in many structural procedures, CT angiography can be fused with conventional angiography to guide the procedure, taking advantage of its superior 3-dimensional reconstruction of the vessel course<sup>189</sup>. Respiratory changes in a beating heart remain a challenge for the application of reliable fusion programs, but the information obtained with CT

#### Conclusions

With 15-20% of all patients undergoing coronary angiography having 1 or more CTOs and 1/4-1/5 of all CTOs approached by PCI, the challenge for modern interventional cardiology is to streamline the technique and expand training. A cautious attitude is obligatory before embarking on procedures that remain complex and demanding. Still, it is not acceptable that patients are left on medical therapy or referred to surgery, not because of clinical appropriateness, but because no operators able to approach the procedure complexity are available or the procedural costs exceed the reimbursement rate. All interventional cardiologists should know the basic principles of CTO treatment. The most complex CTO procedures should be referred or performed together with specifically trained operators in high-volume centres. These, together with a fair reimbursement policy, are indispensable steps to offer this treatment option to all CTO patients with valid clinical indications to recanalisation.

#### **Acknowledgments**

The authors would like to thank Dr. Claire Raphael (Cleveland Clinic, OH, USA) for her valuable support in the final revision of the manuscript.

#### **Conflict of interest statement**

C. Di Mario is the recipient of institutional research grants from AMGEN, Abbott Vascular, Behring, Boston Scientific, Chiesi Pharmaceuticals, Daiichi Sankyo, Edwards Lifesciences, Medtronic, Shockwave Medical, and Philips Volcano. K. Mashayekhi reports consulting/speaker/proctoring honoraria from Abbott Vascular, Abiomed, Ashai Intecc, AstraZeneca, Biotronik, Boston Scientific, Cardinal Health, Daiichi Sankyo, Medtronic, Shockwave Medical, Teleflex, and Terumo. R. Garbo has received consulting/speaker/ proctoring honoraria from Abbott Vascular, Asahi Intecc, Boston Scientific, IMDS, Philips Volcano, Teleflex, and Terumo. S. A. Pyxaras reports consulting/speaker/proctorship honoraria from Abiomed, AstraZeneca, Asahi Intecc, and Boston Scientific. G. Werner reports speaker honorarium from Asahi Intecc, Bayer, Biotronik, Daiichi Sankyo, Shockwave Medical, Siemens Healthineers, and Terumo. All authors (except N. Ciardetti) are members of the EuroCTO Club that receives annual grants to support its congress and other activities from Abbott, Asahi Intecc, Biotronik, Boston Scientific, Braun, IMDS, OrbusNeich, Philips Volcano, Shockwave, SIS Medical, Teleflex, and Terumo.

#### References

2. Råmunddal T, Hoebers LP, Henriques JPS, Dworeck C, Angerås O, Odenstedt J, Ioanes D, Olivecrona G, Harnek J, Jensen U, Aasa M, Albertsson P, Wedel H, Omerovic E. Prognostic Impact of Chronic Total Occlusions: A Report From SCAAR (Swedish Coronary Angiography and Angioplasty Registry). JACC Cardiovasc Interv. 2016;9:1535-44.

3. Banning AP, Serruys P, De Maria GL, Ryan N, Walsh S, Gonzalo N, Jan van Geuns R, Onuma Y, Sabate M, Davies J, Lesiak M, Moreno R, Cruz-Gonzalez I, Hoole SP, Piek JJ, Appleby C, Fath-Ordoubadi F, Zaman A, Van Mieghem NM, Uren N, Zueco J, Buszman P, Iniguez A, Goicolea J, Hildick-Smith D, Ochala A, Dudek D, de Vries T, Taggart D, Farooq V, Spitzer E, Tijssen J, Escaned J. Five-year outcomes after state-of-the-art percutaneous coronary revascularization in patients with de novo three-vessel disease: final results of the SYNTAX II study. *Eur Heart J.* 2022;43:1307-16.

4. Fearon WF, Zimmermann FM, De Bruyne B, Piroth Z, van Straten AHM, Szekely L, Davidavičius G, Kalinauskas G, Mansour S, Kharbanda R, Östlund-Papadogeorgos N, Aminian A, Oldroyd KG, Al-Attar N, Jagic N, Dambrink JE, Kala P, Angerås O, MacCarthy P, Wendler O, Casselman F, Witt N, Mavromatis K, Miner SES, Sarma J, Engstrøm T, Christiansen EH, Tonino PAL, Reardon MJ, Lu D, Ding VY, Kobayashi Y, Hlatky MA, Mahaffey KW, Desai M, Woo YJ, Yeung AC, Pijls NHJ; FAME 3 Investigators. Fractional Flow Reserve – Guided PCI as Compared with Coronary Bypass Surgery. *N Engl J Med.* 2022;386:128-37.

5. Ahn JM, Park DW, Lee CW, Chang M, Cavalcante R, Sotomi Y, Onuma Y, Tenekecioglu E, Han M, Lee PH, Kang SJ, Lee SW, Kim YH, Park SW, Serruys PW, Park SJ. Comparison of Stenting Versus Bypass Surgery According to the Completeness of Revascularization in Severe Coronary Artery Disease: Patient-Level Pooled Analysis of the SYNTAX, PRECOMBAT, and BEST Trials. *JACC Cardiovasc Interv.* 2017;10:1415-24.

6. Farooq V, Serruys PW, Bourantas CV, Zhang Y, Muramatsu T, Feldman T, Holmes DR, Mack M, Morice MC, Ståhle E, Colombo A, de Vries T, Morel MA, Dawkins KD, Kappetein AP, Mohr FW. Quantification of incomplete revascularization and its association with five-year mortality in the synergy between percutaneous coronary intervention with taxus and cardiac surgery (SYNTAX) trial validation of the residual SYNTAX score. *Circulation*. 2013;128:141-51.

7. Farooq V, Serruys PW, Garcia-Garcia HM, Zhang Y, Bourantas CV, Holmes DR, Mack M, Feldman T, Morice MC, Ståhle E, James S, Colombo A, Diletti R, Papafaklis MI, de Vries T, Morel MA, van Es GA, Mohr FW, Dawkins KD, Kappetein AP, Sianos G, Boersma E. The negative impact of incomplete angiographic revascularization on clinical outcomes and its association with total occlusions: the SYNTAX (Synergy between Percutaneous Coronary Intervention with Taxus and Cardiac Surgery) trial. *J Am Coll Cardiol.* 2013;61:282-94.

8. Suttorp MJ, Laarman GJ, Rahel BM, Kelder JC, Bosschaert MAR, Kiemeneij F, Ten Berg JM, Bal ET, Rensing BJ, Eefting FD, Mast EG. Primary Stenting of Totally Occluded Native Coronary Arteries II (PRISON II): a randomized comparison of bare metal stent implantation with sirolimus-eluting stent implantation for the treatment of total coronary occlusions. *Circulation*. 2006;114:921-8.

9. Rubartelli P, Petronio AS, Guiducci V, Sganzerla P, Bolognese L, Galli M, Sheiban I, Chirillo F, Ramondo A, Bellotti S; Gruppo Italiano di Studio sullo Stent nelle Occlusioni Coronariche II GISE Investigators. Comparison of sirolimus-eluting and bare metal stent for treatment of patients with total coronary occlusions: results of the GISSOC II-GISE multicentre randomized trial. *Eur Heart J.* 2010;31:2014-20.

10. Reifart N, Hauptmann KE, Rabe A, Enayat D, Giokoglu K. Short and long term comparison (24 months) of an alternative sirolimus-coated stent with bioabsorbable polymer and a bare metal stent of similar design in chronic coronary occlusions: the CORACTO trial. *EuroIntervention.* 2010;6:356-60.

11. Moreno R, García E, Teles R, Rumoroso JR, Cyrne Carvalho HC, Goicolea FJ, Moreu J, Mauri J, Sabaté M, Mainar V, Patricio L, Valdés M, Fernández Vázquez F, Sánchez-Recalde A, Galeote G, Jimenez-Valero S, Almeida M, Lopez de Sa E, Calvo L, Plaza I, Lopez-Sendón JL, Martín JL; CIBELES Investigators. Randomized comparison of sirolimus-eluting and everolimus-eluting coronary stents in the treatment of total coronary occlusions: results from the chronic coronary occlusion treated by everolimus-eluting stent randomized trial. *Circ Cardiovasc Interv.* 2013;6:21-8.

12. Park HJ, Kim HY, Lee JM, Choi YS, Park CS, Kim DB, Her SH, Koh YS, Park MW, Kwon BJ, Kim PJ, Chang K, Chung WS, Seung KB. Randomized comparison of the efficacy and safety of zotarolimus-eluting stents vs. sirolimus-eluting stents for percutaneous coronary intervention in chronic total occlusion--CAtholic Total Occlusion study (CATOS) trial. *Circ J.* 2012;76:868-75.

13. Kotsia A, Navara R, Michael TT, Sherbet DP, Roesle M, Christopoulos G, Rangan BV, Haagen D, Garcia S, Maniu C, Pershad A, Abdullah SM, Hastings JL, Kumbhani DJ, Luna M, Addo T, Banerjee S, Brilakis ES. The Angiographic Evaluation of the Everolimus-Eluting Stent in Chronic Total Occlusion (ACE-CTO) Study. *J Invasive Cardiol.* 2015;27:393-400.

14. Kandzari DE, Kini AS, Karmpaliotis D, Moses JW, Tummala PE, Grantham JA, Orr C, Lombardi W, Nicholson WJ, Lembo NJ, Popma JJ, Wang J, Larracas C, Rutledge DR. Safety and Effectiveness of Everolimus-Eluting Stents in Chronic Total Coronary Occlusion Revascularization: Results From the EXPERT CTO Multicenter Trial (Evaluation of the XIENCE Coronary Stent, Performance, and Technique in Chronic Total Occlusions). *JACC Cardiovasc Interv.* 2015;8:761-9.

<sup>1.</sup> Fefer P, Knudtson ML, Cheema AN, Galbraith PD, Osherov AB, Yalonetsky S, Gannot S, Samuel M, Weisbrod M, Bierstone D, Sparkes JD, Wright GA, Strauss BH. Current perspectives on coronary chronic total occlusions: the Canadian Multicenter Chronic Total Occlusions Registry. *J Am Coll Cardiol.* 2012;59:991-7.

EuroIntervention 2022;18:535-561

15. Teeuwen K, van der Schaaf RJ, Adriaenssens T, Koolen JJ, Smits PC, Henriques JP, Vermeersch PH, Tjon Joe Gin RM, Schölzel BE, Kelder JC, Tijssen JGP, Agostoni P, Suttorp MJ. Randomized Multicenter Trial Investigating Angiographic Outcomes of Hybrid Sirolimus-Eluting Stents With Biodegradable Polymer Compared With Everolimus-Eluting Stents With Durable Polymer in Chronic Total Occlusions: The PRISON IV Trial. *JACC Cardiovasc Interv.* 2017;10:133-43.

16. Werner GS, Krack A, Schwarz G, Prochnau D, Betge S, Figulla HR. Prevention of lesion recurrence in chronic total coronary occlusions by paclitaxel-eluting stents. *J Am Coll Cardiol.* 2004;44:2301-6.

17. Wu EB, Brilakis ES, Mashayekhi K, Tsuchikane E, Alaswad K, Araya M, Avran A, Azzalini L. Babunashvili AM. Bavani B. Behnes M. Bhindi R. Boudou N. Boukhris M. Bozinovic NZ, Bryniarski L, Bufe A, Buller CE, Burke MN, Buttner A, Cardoso P, Carlino M, Chen JY, Christiansen EH, Colombo A, Croce K, de Los Santos FD, de Martini T, Dens J, di Mario C, Dou K, Egred M, Elbarouni B, ElGuindy AM, Escaned J, Furkalo S, Gagnor A, Galassi AR, Garbo R, Gasparini G, Ge J, Ge L, Goel PK, Goktekin O, Gonzalo N, Grancini L, Hall A, Hanna Quesada FL, Hanratty C, Harb S, Harding SA, Hatem R, Henriques JPS, Hildick-Smith D, Hill JM, Hoye A, Jaber W, Jaffer FA, Jang Y, Jussila R, Kalnins A, Kalyanasundaram A, Kandzari DE, Kao HL, Karmpaliotis D, Kassem HH, Khatri J, Knaapen P, Kornowski R, Krestyaninov O, Kumar AVG, Lamelas PM, Lee SW, Lefevre T, Leung R, Li Y, Li Y, Lim ST, Lo S, Lombardi W, Maran A, McEntegart M, Moses J, Munawar M, Navarro A, Ngo HM, Nicholson W, Oksnes A, Olivecrona GK, Padilla L, Patel M, Pershad A, Postu M, Oian J, Quadros A, Rafeh NA, Råmunddal T, Prakasa Rao VS, Reifart N, Riley RF, Rinfret S, Saghatelyan M, Sianos G, Smith E, Spaedy A, Spratt J, Stone G, Strange JW, Tammam KO, Thompson CA, Toma A, Tremmel JA, Trinidad RS, Ungi I, Vo M, Vu VH, Walsh S, Werner G, Wojcik J, Wollmuth J, Xu B, Yamane M, Ybarra LF, Yeh RW, Zhang Q. Global Chronic Total Occlusion Crossing Algorithm: JACC Stateof-the-Art Review J Am Coll Cardiol 2021:78:840-53

18. Brilakis ES, Mashavekhi K, Tsuchikane E, Abi Rafeh N, Alaswad K, Arava M, Avran A, Azzalini L, Babunashvili AM, Bayani B, Bhindi R, Boudou N, Boukhris M, Božinović NŽ, Bryniarski L, Bufe A, Buller CE, Burke MN, Büttner HJ, Cardoso P, Carlino M, Christiansen EH, Colombo A, Croce K, Damas de Los Santos F, De Martini T, Dens J, Di Mario C, Dou K, Egred M, ElGuindy AM, Escaned J, Furkalo S, Gagnor A. Galassi AR. Garbo R. Ge J. Goel PK. Goktekin O. Grancini L. Grantham JA. Hanratty C, Harb S, Harding SA, Henriques JPS, Hill JM, Jaffer FA, Jang Y, Jussila R, Kalnins A, Kalyanasundaram A, Kandzari DE, Kao HL, Karmpaliotis D, Kassem HH, Knaapen P, Kornowski R, Krestyaninov O, Kumar AVG, Laanmets P, Lamelas P, Lee SW, Lefevre T, Li Y, Lim ST, Lo S, Lombardi W, McEntegart M, Munawar M, Navarro Lecaro JA, Ngo HM, Nicholson W, Olivecrona GK, Padilla L, Postu M, Quadros A, Quesada FH, Prakasa Rao VS, Reifart N, Saghatelyan M, Santiago R, Sianos G, Smith E, C Spratt J, Stone GW, Strange JW, Tammam K, Ungi I, Vo M, Vu VH, Walsh S, Werner GS, Wollmuth JR, Wu EB, Wyman RM, Xu B, Yamane M, Ybarra LF, Yeh RW, Zhang Q, Rinfret S. Guiding Principles for Chronic Total Occlusion Percutaneous Coronary Intervention, Circulation, 2019;140:420-33.

19. Thompson CA. The Hybrid Approach and Its Variations for Chronic Total Occlusion Percutaneous Coronary Intervention. *Interv Cardiol Clin.* 2021;10:87-91.

20. Tanaka H, Tsuchikane E, Muramatsu T, Kishi K, Muto M, Oikawa Y, Kawasaki T, Hamazaki Y, Fujita T, Katoh O. A Novel Algorithm for Treating Chronic Total Coronary Artery Occlusion. *J Am Coll Cardiol*. 2019;74:2392-404.

21. Tajti P, Karmpaliotis D, Alaswad K, Jaffer FA, Yeh RW, Patel M, Mahmud E, Choi JW, Burke MN, Doing AH, Dattilo P, Toma C, Smith AJC, Uretsky B, Holper E, Wyman RM, Kandzari DE, Garcia S, Krestyaninov O, Khelimskii D, Koutouzis M, Tsiafoutis I, Moses JW, Lembo NJ, Parikh M, Kirtane AJ, Ali ZA, Doshi D, Rangan BV, Ungi I, Banerjee S, Brilakis ES. The Hybrid Approach to Chronic Total Occlusion Percutaneous Coronary Intervention: Update From the PROGRESS CTO Registry. *JACC Cardiovasc Interv.* 2018;11:1325-35.

22. Galassi AR, Werner GS, Boukhris M, Azzalini L, Mashayekhi K, Carlino M, Avran A, Konstantinidis NV, Grancini L, Bryniarski L, Garbo R, Bozinovic N, Gershlick AH, Rathore S, Di Mario C, Louvard Y, Reifart N, Sianos G. Percutaneous recanalisation of chronic total occlusions: 2019 consensus document from the EuroCTO Club. *EuroIntervention*. 2019;15:198-208.

23. Harding SA, Wu EB, Lo S, Lim ST, Ge L, Chen JY, Quan J, Lee SW, Kao HL, Tsuchikane E. A New Algorithm for Crossing Chronic Total Occlusions From the Asia Pacific Chronic Total Occlusion Club. *JACC Cardiovasc Interv.* 2017;10:2135-43.

24. Ybarra LF, Rinfret S, Brilakis ES, Karmpaliotis D, Azzalini L, Grantham JA, Kandzari DE, Mashayekhi K, Spratt JC, Wijeysundera HC, Ali ZA, Buller CE, Carlino M, Cohen DJ, Cutlip DE, De Martini T, Di Mario C, Farb A, Finn AV, Galassi AR, Gibson CM, Hanratty C, Hill JM, Jaffer FA, Krucoff MW, Lombardi WL, Maehara A, Magee PFA, Mehran R, Moses JW, Nicholson WJ, Onuma Y, Sianos G, Sumitsuji S, Tsuchikane E, Virmani R, Walsh SJ, Werner GS, Yamane M, Stone GW, Rinfret S, Stone GW; Chronic Total Occlusion Academic Research Consortium. Definitions and Clinical Trial Design Principles for Coronary Artery Chronic Total Occlusion Therapies CTO-ARC Consensus Recommendations. *Circulation*. 2021;143: 479-500.

25. Wu EB, Tsuchikane E, Lo S, Lim ST, Ge L, Chen JY, Qian J, Lee SW, Kao HL, Harding SA. Chronic Total Occlusion Wiring: A State-of-the-Art Guide From The Asia Pacific Chronic Total Occlusion Club. *Heart Lung Circ.* 2019;28:1490-500.

26. Di Mario C, Werner GS, Sianos G, Galassi AR, Büttner J, Dudek D, Chevalier B, Lefevre T, Schofer J, Koolen J, Sievert H, Reimers B, Fajadet J, Colombo A, Gershlick A, Serruys PW, Reifart N. European perspective in the recanalisation of Chronic Total Occlusions (CTO): consensus document from the EuroCTO Club. *EuroIntervention*. 2007;3:30-43.

27. Sianos G, Werner GS, Galassi AR, Papafaklis MI, Escaned J, Hildick-Smith D, Christiansen EH, Gershlick A, Carlino M, Karlas A, Konstantinidis NV, Tomasello SD, Di Mario C, Reifart N; EuroCTO Club. Recanalisation of chronic total coronary occlusions: 2012 consensus document from the EuroCTO club. *EuroIntervention*. 2012;8: 139-45.

28. Junbo Ge on behalf of Chronic Total Occlusion Club China (CTOCC). Strategic roadmap of percutaneous coronary intervention for chronic total occlusions. *Cardiol Plus.* 2018;3:30-7.

29. Kober G, Hopf R, Reinemer H, Kaltenbach M. Langzeitergebnisse der transluminalen koronaren Angioplastie von chronischen Herzkranzgefässverschlüssen [Longterm results of transluminal coronary angioplasty of chronic coronary artery occlusions]. Z Kardiol. 1985;74:309-16.

30. Sievert H, Köhler KP, Kober G, Kaltenbach M. Eröffnung chronischer Koronararterienverschlüsse mit einem Rekanalisationskatheter [Opening of chronic coronary artery occlusions with a recanalization catheter]. [Article in German]. *Dtsch Med Wochenschr.* 1988;113:1703-7.

31. Stone GW, Rutherford BD, McConahay DR, Johnson WL, Giorgi LV, Ligon RW, Hartzler GO. Procedural outcome of angioplasty for total coronary artery occlussion: an analysis of 971 lesions in 905 patients. *J Am Coll Cardiol*. 1990;15:849-56.

32. Suero JA, Marso SP, Jones PG, Laster SB, Huber KC, Giorgi LV, Johnson WL, Rutherford BD. Procedural outcomes and long-term survival among patients undergoing percutaneous coronary intervention of a chronic total occlusion in native coronary arteries: a 20-year experience. *J Am Coll Cardiol.* 2001;38:409-14.

33. Kaltenbach M, Hartmann A, Vallbracht C. Procedural results and patient selection in recanalization of chronic coronary occlusions by low speed rotational angioplasty. *Eur Heart J.* 1993;14:826-30.

34. Meier B, Carlier M, Finci L, Nukta E, Urban P, Niederhauser W, Favre J. Magnum wire for balloon recanalization of chronic total coronary occlusions. *Am J Cardiol.* 1989;64:148-54.

35. Dervan JP, Baim DS, Cherniles J, Grossman W. Transluminal angioplasty of occluded coronary arteries: use of a movable guide wire system. *Circulation*. 1983; 68:776-84.

36. Hamburger JN, Serruys PW, Scabra-Gomes R, Simon R, Koolen JJ, Fleck E, Mathey D, Sievert H, Rutsch W, Buchwald A, Marco J, Al-Kasab SM, Pizulli L, Hamm C, Corcos T, Reifart N, Hanrath P, Taeymans Y. Recanalization of total coronary occlusions using a laser guidewire (the European TOTAL Surveillance Study). *Am J Cardiol.* 1997;80:1419-23.

37. Werner GS, Fritzenwanger M, Prochnau D, Schwarz G, Krack A, Ferrari M, Figulla HR. Improvement of the primary success rate of recanalization of chronic total coronary occlusions with the Safe-Cross system after failed conventional wire attempts. *Clin Res Cardiol.* 2007;96:489-96.

38. Baim DS, Braden G, Heuser R, Popma JJ, Cutlip DE, Massaro JM, Marulkar S, Arvay LJ, Kuntz RE; Guided Radio Frequency Energy Ablation of Total Occlusions Registry Study. Utility of the Safe-Cross-guided radiofrequency total occlusion crossing system in chronic coronary total occlusions (results from the Guided Radio Frequency Energy Ablation of Total Occlusions Registry Study). *Am J Cardiol.* 2004;94:853-8.

39. Whitbourn RJ, Cincotta M, Mossop P, Selmon M. Intraluminal blunt microdissection for angioplasty of coronary chronic total occlusions. *Catheter Cardiovasc Interv.* 2003;58:194-8.

40. Kahn JK, Hartzler GO. Retrograde coronary angioplasty of isolated arterial segments through saphenous vein bypass grafts. *Cathet Cardiovasc Diagn.* 1990; 20:88-93.

41. Surmely JF, Katoh O, Tsuchikane E, Nasu K, Suzuki T. Coronary septal collaterals as an access for the retrograde approach in the percutaneous treatment of coronary chronic total occlusions. *Catheter Cardiovasc Interv.* 2007;69:826-32.

42. Colombo A, Mikhail GW, Michev I, Iakovou I, Airoldi F, Chieffo A, Rogacka R, Carlino M, Montorfano M, Sangiorgi GM, Corvaja N, Stankovic G. Treating chronic total occlusions using subintimal tracking and re-entry: the STAR technique. *Catheter Cardiovasc Interv.* 2005;64:407-11.

43. Valenti R, Vergara R, Migliorini A, Parodi G, Carrabba N, Cerisano G, Dovellini EV, Antoniucci D. Predictors of reocclusion after successful drug-eluting stent-supported percutaneous coronary intervention of chronic total occlusion. *J Am Coll Cardiol.* 2013;61:545-50.

44. Carlino M, Godino C, Latib A, Moses JW, Colombo A. Subintimal tracking and re-entry technique with contrast guidance: a safer approach. *Catheter Cardiovasc Interv.* 2008;72:790-6.

45. Godino C, Latib A, Economou FI, Al-Lamee R, Ielasi A, Bassanelli G, Figini F, Chieffo A, Montorfano M, Colombo A, Carlino M. Coronary chronic total occlusions: mid-term comparison of clinical outcome following the use of the guided-STAR technique and conventional anterograde approaches. *Catheter Cardiovasc Interv.* 2012;79:20-7.

46. Lombardi WL. Retrograde PCI: what will they think of next. *J Invasive Cardiol.* 2009;21:543.

47. Werner GS, Schofer J, Sievert H, Kugler C, Reifart NJ. Multicentre experience with the BridgePoint devices to facilitate recanalisation of chronic total coronary occlusions through controlled subintimal re-entry. *EuroIntervention*. 2011;7:192-200.

48. Brilakis ES, Grantham JA, Rinfret S, Wyman RM, Burke MN, Karmpaliotis D, Lembo N, Pershad A, Kandzari DE, Buller CE, DeMartini T, Lombardi WL, Thompson CA. A percutaneous treatment algorithm for crossing coronary chronic total occlusions. *JACC Cardiovasc Interv.* 2012;5:367-79.

49. Wu EB, Tsuchikane E, Ge L, Harding SA, Lo S, Lim ST, Chen JY, Lee SW, Qian J, Kao HL, Yan BPY. Retrograde Versus Antegrade Approach for Coronary Chronic Total Occlusion in an Algorithm-Driven Contemporary Asia-Pacific Multicentre Registry: Comparison of Outcomes. *Heart Lung Circ.* 2020;29:894-903.

50. Christopoulos G, Karmpaliotis D, Alaswad K, Yeh RW, Jaffer FA, Wyman RM, Lombardi WL, Menon RV, Grantham JA, Kandzari DE, Lembo N, Moses JW, Kirtane AJ, Parikh M, Green P, Finn M, Garcia S, Doing A, Patel M, Bahadorani J, Tarar MNJ, Christakopoulos GE, Thompson CA, Banerjee S, Brilakis ES. Application and outcomes of a hybrid approach to chronic total occlusion percutaneous coronary intervention in a contemporary multicenter US registry. *Int J Cardiol.* 2015;198: 222-8.

51. Wilson WM, Walsh SJ, Yan AT, Hanratty CG, Bagnall AJ, Egred M, Smith E, Oldroyd KG, Mcentegart M, Irving J, Strange J, Douglas H, Spratt JC. Hybrid approach improves success of chronic total occlusion angioplasty. *Heart.* 2016;102: 1486-93.

52. Hochman JS, Lamas GA, Buller CE, Dzavik V, Reynolds HR, Abramsky SJ, Forman S, Ruzyllo W, Maggioni AP, White H, Sadowski Z, Carvalho AC, Rankin JM, Renkin JP, Steg PG, Mascette AM, Sopko G, Pfisterer ME, Leor J, Fridrich V, Mark DB, Knatterud GL; Occluded Artery Trial Investigators. Coronary intervention for persistent occlusion after myocardial infarction. *N Engl J Med.* 2006;355: 2395-407.

53. Werner GS, Di Mario C, Galassi AR, Gershlick A, Reimers B, Sianos G, Sievert H, Lefevre T, Reifart N; EuroCTO Club. Chronic total coronary occlusions and the occluded artery trial. A critical appraisal. *EuroIntervention*. 2008;4:23-7.

54. Neumann FJ, Sousa-Uva M, Ahlsson A, Alfonso F, Banning AP, Benedetto U, Byrne RA, Collet JP, Falk V, Head SJ, Jüni P, Kastrati A, Koller A, Kristensen SD, Niebauer J, Richter DJ, Seferović PM, Sibbing D, Stefanini GG, Windecker S, Yadav R, Zembala MO. 2018 ESC/EACTS Guidelines on myocardial revascularization. *EuroIntervention*. 2019;14(14):1435-534.

55. Jones DA, Weerackody R, Rathod K, Behar J, Gallagher S, Knight CJ, Kapur A, Jain AK, Rothman MT, Thompson CA, Mathur A, Wragg A, Smith EJ. Successful recanalization of chronic total occlusions is associated with improved long-term survival. *JACC Cardiovasc Interv.* 2012;5:380-8.

56. Borgia F, Viceconte N, Ali O, Stuart-Buttle C, Saraswathyamma A, Parisi R, Mirabella F, Dimopoulos K, Di Mario C. Improved cardiac survival, freedom from MACE and angina-related quality of life after successful percutaneous recanalization of coronary artery chronic total occlusions. *Int J Cardiol.* 2012;161:31-8.

57. George S, Cockburn J, Clayton TC, Ludman P, Cotton J, Spratt J, Redwood S, de Belder M, de Belder A, Hill J, Hoye A, Palmer N, Rathore S, Gershlick A, Di Mario C, Hildick-Smith D; British Cardiovascular Intervention Society; National Institute for Cardiovascular Outcomes Research. Long-term follow-up of elective chronic total coronary occlusion angioplasty: analysis from the U.K. Central Cardiac Audit Database. *J Am Coll Cardiol.* 2014;64:235-43.

58. Mehran R, Claessen BE, Godino C, Dangas GD, Obunai K, Kanwal S, Carlino M, Henriques JP, Di Mario C, Kim Y-H, Park S-J, Stone GW, Leon MB, Moses JW, Colombo A; Multinational Chronic Total Occlusion Registry. Long-term outcome of percutaneous coronary intervention for chronic total occlusions. *JACC Cardiovasc Interv*. 2011;4:952-61.

59. Goel PK, Khanna R, Pandey C, Ashfaq F. Long-term outcomes post chronic total occlusion intervention-implications of completeness of revascularization. *J Interv Cardiol.* 2018;31:293-301.

60. Tomasello SD, Boukhris M, Giubilato S, Marzà F, Garbo R, Contegiacomo G, Marzocchi A, Niccoli G, Gagnor A, Varbella F, Desideri A, Rubartelli P, Cioppa A, Baralis G, Galassi AR. Management strategies in patients affected by chronic total occlusions: results from the Italian Registry of Chronic Total Occlusions. *Eur Heart J.* 2015;36:3189-98.

61. Park TK, Lee SH, Choi KH, Lee JM, Yang JH, Song YB, Hahn JY, Choi JH, Gwon HC, Lee SH, Choi SH. Late Survival Benefit of Percutaneous Coronary Intervention Compared With Medical Therapy in Patients With Coronary Chronic Total Occlusion: A 10-Year Follow-Up Study. *J Am Heart Assoc.* 2021;10:e019022.

62. Werner GS, Martin-Yuste V, Hildick-Smith D, Boudou N, Sianos G, Gelev V, Rumoroso JR, Erglis A, Christiansen EH, Escaned J, di Mario C, Hovasse T, Teruel L, Bufe A, Lauer B, Bogaerts K, Goicolea J, Spratt JC, Gershlick AH, Galassi AR, Louvard Y; EUROCTO trial investigators. A randomized multicentre trial to compare revascularization with optimal medical therapy for the treatment of chronic total coronary occlusions. *Eur Heart J.* 2018;39:2484-93.

63. Lee SW, Lee PH, Ahn JM, Park DW, Yun SC, Han S, Kang H, Kang SJ, Kim YH, Lee CW, Park SW, Hur SH, Rha SW, Her SH, Choi SW, Lee BK, Lee NH, Lee JY, Cheong SS, Kim MH, Ahn YK, Lim SW, Lee SG, Hiremath S, Santoso T, Udayachalerm W, Cheng JJ, Cohen DJ, Muramatsu T, Tsuchikane E, Asakura Y, Park SJ. Randomized Trial Evaluating Percutaneous Coronary Intervention for the Treatment of Chronic Total Occlusion. *Circulation*. 2019;139:1674-83.

64. Obedinskiy AA, Kretov EI, Boukhris M, Kurbatov VP, Osiev AG, Ibn Elhadj Z, Obedinskaya NR, Kasbaoui S, Grazhdankin IO, Prokhorikhin AA, Zubarev DD, Biryukov A, Pokushalov E, Galassi AR, Baystrukov VI. The IMPACTOR-CTO Trial. *JACC Cardiovasc Interv.* 2018;11:1309-11.

65. Henriques JPS, Hoebers LP, Råmunddal T, Laanmets P, Eriksen E, Bax M, Ioanes D, Suttorp MJ, Strauss BH, Barbato E, Nijveldt R, van Rossum AC, Marques KM, Elias J, van Dongen IM, Claessen BE, Tijssen JG, van der Schaaf RJ, Henriques JPS, van der Schaaf R; EXPLORE Trial Investigators. Percutaneous Intervention for Concurrent Chronic Total Occlusions in Patients With STEMI: The EXPLORE Trial. J Am Coll Cardiol. 2016;68:1622-32.

66. Juricic SA, Tesic MB, Galassi AR, Petrovic ON, Dobric MR, Orlic DN, Vukcevic VD, Stankovic GR, Aleksandric SB, Tomasevic MV, Nedeljkovic MA, Beleslin BD, Jelic DD, Ostojic MC, Stojkovic SM. Randomized Controlled Comparison of Optimal Medical Therapy with Percutaneous Recanalization of Chronic Total Occlusion (COMET-CTO). *Int Heart J.* 2021;62:16-22.

67. Mashayekhi K, Nührenberg TG, Toma A, Gick M, Ferenc M, Hochholzer W, Comberg T, Rothe J, Valina CM, Löffelhardt N, Ayoub M, Zhao M, Bremicker J, Jander N, Minners J, Ruile P, Behnes M, Akin I, Schäufele T, Neumann FJ, Büttner HJ. A Randomized Trial to Assess Regional Left Ventricular Function After Stent Implantation in Chronic Total Occlusion: The REVASC Trial. *JACC Cardiovasc Interv.* 2018;11:1982-91.

68. Galassi AR, Boukhris M, Toma A, Elhadj ZI, Laroussi L, Gaemperli O, Behnes M, Akin I, Lüscher TF, Neumann FJ, Mashayekhi K. Percutaneous Coronary Intervention of Chronic Total Occlusions in Patients With Low Left Ventricular Ejection Fraction. *JACC Cardiovasc Interv.* 2017;10:2158-70.

69. Werner GS, Surber R, Kuethe F, Emig U, Schwarz G, Bahrmann P, Figulla HR. Collaterals and the recovery of left ventricular function after recanalization of a chronic total coronary occlusion. *Am Heart J.* 2005;149:129-37.

70. de Winter RW, Schumacher SP, van Diemen PA, Jukema RA, Somsen YBO, Stuijfzand WJ, Driessen RS, Bom MJ, Everaars H, van Rossum AC, van de Ven PM, Opolski MP, Verouden NJ, Danad I, Raijmakers PG, Nap A, Knaapen P. Impact of percutaneous coronary intervention of chronic total occlusions on absolute perfusion in remote myocardium. *EuroIntervention*. 2022;18:e314-23.

71. Lawton JS, Tamis-Holland JE, Bangalore S, et al. 2021 ACC/AHA/SCAI guideline for coronary artery revascularization: a report of the American College of Cardiology/ American Heart Association Joint Committee on Clinical Practice Guidelines. *J Am Coll Cardiol*. 2022;79(2):e21-e129.

72. Maron DJ, Hochman JS, Reynolds HR, Bangalore S, O'Brien SM, Boden WE, Chaitman BR, Senior R, López-Sendón J, Alexander KP, Lopes RD, Shaw LJ, Berger JS, Newman JD, Sidhu MS, Goodman SG, Ruzyllo W, Gosselin G, Maggioni AP, White HD, Bhargava B, Min JK, Mancini G, Berman DS, Picard MH, Kwong RY, Ali ZA, Mark DB, Spertus JA, Krishnan MN, Elghamaz A, Moorthy N, Hueb WA, Demkow M, Mavromatis K, Bockeria O, Peteiro J, Miller TD, Szwed H, Doerr R, Keltai M, Selvanayagam JB, Steg PG, Held C, Kohsaka S, Mavromichalis S, Kirby R, Jeffries NO, Harrell FE Jr, Rockhold FW, Broderick S, Ferguson TB Jr, Williams DO, Harrington RA, Stone GW, Rosenberg Y; ISCHEMIA Research Group. Initial Invasive or Conservative Strategy for Stable Coronary Disease. *N Engl J Med.* 2020;382:1395-407.

73. Navarese EP, Lansky AJ, Kereiakes DJ, Kubica J, Gurbel PA, Gorog DA, Valgimigli M, Curzen N, Kandzari DE, Bonaca MP, Brouwer M, Umińska J, Jaguszewski MJ, Raggi P, Waksman R, Leon MB, Wijns W, Andreotti F. Cardiac mortality in patients randomised to elective coronary revascularisation plus medical therapy or medical therapy alone: a systematic review and meta-analysis. *Eur Heart J.* 2021;42:4638-51.

74. Al-Lamee R, Jacobs AK. ISCHEMIA Trial: Was It Worth the Wait? *Circulation*. 2020;142:517-9.

75. King SB 3rd. The ISCHEMIA Trial: "Stable Angina Cured". *Cardiovasc Revasc Med.* 2020;21:254-55.

76. Velazquez EJ, Lee KL, Deja MA, Jain A, Sopko G, Marchenko A, Ali IS, Pohost G, Gradinac S, Abraham WT, Yii M, Prabhakaran D, Szwed H, Ferrazzi P, Petrie MC, O'Connor CM, Panchavinnin P, She L, Bonow RO, Rankin GR, Jones RH, Rouleau JL; STICH Investigators. Coronary-artery bypass surgery in patients with left ventricular dysfunction. *N Engl J Med.* 2011;364:1607-16.

77. Velazquez EJ, Lee KL, Jones RH, Al-Khalidi HR, Hill JA, Panza JA, Michler RE, Bonow RO, Doenst T, Petrie MC, Oh JK, She L, Moore VL, Desvigne-Nickens P, Sopko G, Rouleau JL; STICHES Investigators. Coronary-Artery Bypass Surgery in Patients with Ischemic Cardiomyopathy. *N Engl J Med.* 2016;374:1511-20.

78. Fujii T, Sakai K, Nakano M, Ohno Y, Nakazawa G, Shinozaki N, Matsukage T, Yoshimachi F, Ikari Y. Impact of the origin of the collateral feeding donor artery on short-term mortality in ST-elevation myocardial infarction with comorbid chronic total occlusion. *Int J Cardiol.* 2016;218:158-63.

79. Antman EM, Braunwald E. Managing Stable Ischemic Heart Disease. N Engl J Med. 2020;382:1468-70.

80. Schumacher SP, Stuijfzand WJ, Opolski MP, Van Rossum AC, Nap A, Knaapen P. Percutaneous Coronary Intervention of Chronic Total Occlusions: When and How to Treat. *Cardiovasc Revasc Med.* 2019;20:513-22.

81. Abdullah SM, Hastings JL, Amsavelu S, Garcia-Morales F, Hendrix F, Karatasakis A, Danek BA, Karacsonyi J, Rangan BV, Roesle M, Khalili H, Banerjee S, Brilakis ES. Percutaneous Coronary Intervention of Coronary Chronic Total Occlusions Improves Peak Oxygen Uptake during Cardiopulmonary Exercise Testing. *J Invasive Cardiol.* 2017;29:83-91.

82. Mashayekhi K, Neuser H, Kraus A, Zimmer M, Dalibor J, Akin I, Werner G, Aurel T, Neumann FJ, Behnes M. Successful Percutaneous Coronary Intervention Improves Cardiopulmonary Exercise Capacity in Patients With Chronic Total Occlusions. *J Am Coll Cardiol.* 2017;69:1095-6.

83. Qintar M, Grantham JA, Sapontis J, Gosch KL, Lombardi W, Karmpaliotis D, Moses J, Salisbury AC, Cohen DJ, Spertus JA, Arnold SV. Dyspnea Among Patients With Chronic Total Occlusions Undergoing Percutaneous Coronary Intervention: Prevalence and Predictors of Improvement. *Circ Cardiovasc Qual Outcomes.* 2017; 10:e003665.

84. Rösner A, Avenarius D, Malm S, Iqbal A, Bijnens B, Schirmer H. Severe regional myocardial dysfunction by stress echocardiography does not predict the presence of transmural scarring in chronic coronary artery disease. *Eur Heart J Cardiovasc Imaging*. 2015;16:1074-81.

85. Bucciarelli-Ducci C, Auger D, Di Mario C, Locca D, Petryka J, O'Hanlon R, Grasso A, Wright C, Symmonds K, Wage R, Asimacopoulos E, Del Furia F, Lyne JC, Gatehouse PD, Fox KM, Pennell DJ. CMR Guidance for Recanalization of Coronary Chronic Total Occlusion. *JACC Cardiovasc Imaging.* 2016;9:547-56.

86. Megaly M, Brilakis ES, Abdelsalam M, Pershad A, Saad M, Garcia S, Burke MN, Schelbert EB, Bucciarelli-Ducci C, Cavalcante JL. Impact of Chronic Total Occlusion Revascularization on Left Ventricular Function Assessed by Cardiac Magnetic Resonance. *JACC Cardiovasc Imaging*, 2021;14:1076-8.

87. Allahwala UK, Brilakis ES, Kiat H, Ayesa S, Nour D, Ward M, Lo S, Weaver JC, Bhindi R. The indications and utility of adjunctive imaging modalities for chronic total occlusion (CTO) intervention. *J Nucl Cardiol.* 2021;28:2597-608.

88. Schumacher SP, Everaars H, Stuijfzand WJ, van Diemen PA, Driessen RS, Bom MJ, de Winter RW, Somsen YBO, Huynh JW, van Loon RB, van de Ven PM, van Rossum AC, Opolski MP, Nap A, Knaapen P. Viability and functional recovery after chronic total occlusion percutaneous coronary intervention. *Catheter Cardiovasc Interv.* 2021;98:E668-76.

89. Schumacher SP, Everaars H, Stuijfzand WJ, Huynh JW, van Diemen PA, Bom MJ, de Winter RW, van Loon RB, van de Ven PM, van Rossum AC, Opolski MP, Nap A, Knaapen P. Coronary collaterals and myocardial viability in patients with chronic total occlusions. *EuroIntervention*. 2020;16:e453-61.

90. Serruys PW, Morice MC, Kappetein AP, Colombo A, Holmes DR, Mack MJ, Stahle E, Feldman TE, van den Brand M, Bass EJ, Van Dyck N, Leadley K, Dawkins KD, Mohr FW; SYNTAX Investigators. Percutaneous coronary intervention versus coronary-artery bypass grafting for severe coronary artery disease. *N Engl J Med.* 2009;360:961-72.

91. Mohr FW, Morice MC, Kappetein AP, Feldman TE, Stahle E, Colombo A, Mack MJ, Holmes DR Jr, Morel MA, Van Dyck N, Houle VM, Dawkins KD, Serruys PW. Coronary artery bypass graft surgery versus percutaneous coronary intervention in patients with three-vessel disease and left main coronary disease: 5-year follow-up of the randomised, clinical SYNTAX trial. *Lancet.* 2013;381:629-38.

92. Thuijs DFJM, Kappetein AP, Serruys PW, Mohr FW, Morice MC, Mack MJ, Holmes DR Jr, Curzen N, Davierwala P, Noack T, Milojevic M, Dawkins KD, da Costa BR, Jüni P, Head SJ; SYNTAX Extended Survival Investigators. Percutaneous coronary intervention versus coronary artery bypass grafting in patients with three-vessel or left main coronary artery disease: 10-year follow-up of the multicentre randomised controlled SYNTAX trial. *Lancet.* 2019;394:1325-34.

93. Azzalini L, Poletti E, Lombardo F, Laricchia A, Beneduce A, Moscardelli S, Bellini B, Maccagni D, Cappelletti A, Ancona MB, Carlino M, Chieffo A, Colombo A, Montorfano M. Risk of contrast-induced nephropathy in patients undergoing complex percutaneous coronary intervention. *Int J Cardiol.* 2019;290:59-63.

94. Demir OM, Lombardo F, Poletti E, Laricchia A, Beneduce A, Maccagni D, Slavich M, Giannini F, Carlino M, Margonato A, Cappelletti A, Colombo A, Azzalini L. Contrast-Induced Nephropathy After Percutaneous Coronary Intervention for Chronic Total Occlusion Versus Non-Occlusive Coronary Artery Disease. *Am J Cardiol.* 2018;122:1837-42.

95. Lin YS, Fang HY, Hussein H, Fang CY, Chen YL, Hsueh SK, Cheng CI, Yang CH, Chen CJ, Hang CL, Yip HK, Wu CJ. Predictors of contrast-induced nephropathy in chronic total occlusion percutaneous coronary intervention. *EuroIntervention*. 2014; 9:1173-80.

96. Moroni F, Spangaro A, Carlino M, Baber U, Brilakis ES, Azzalini L. Impact of renal function on the immediate and long-term outcomes of percutaneous recanalization of coronary chronic total occlusions: A systematic review and meta-analysis. *Int J Cardiol.* 2020;317:200-6.

97. Werner GS, Lorenz S, Yaginuma K, Koch M, Tischer K, Werner J, Keuser T, Moehlis H, Riegel W. A prospective study on the incidence of contrast-associated acute kidney injury after recanalization of chronic total coronary occlusions with contemporary interventional techniques. *Int J Cardiol.* 2021;337:38-43.

98. Szijgyarto Z, Rampat R, Werner GS, Ho C, Reifart N, Lefevre T, Louvard Y, Avran A, Kambis M, Buettner H-J, Di Mario C, Gershlick A, Escaned J, Sianos G, Galassi A, Garbo R, Goktekin O, Meyer-Gessner M, Lauer B, Elhadad S, Bufe A, Boudou N, Sievert H, Martin-Yuste V, Thuesen L, Erglis A, Christiansen E, Spratt J, Bryniarski L, Clayton T, Hildick-Smith D. Derivation and Validation of a Chronic Total Coronary Occlusion Intervention Procedural Success Score From the 20,000-Patient EuroCTO Registry: The EuroCTO (CASTLE) Score. *JACC Cardiovasc Interv.* 2019;12:335-42.

99. Christopoulos G, Kandzari DE, Yeh RW, Jaffer FA, Karmpaliotis D, Wyman MR, Alaswad K, Lombardi W, Grantham JA, Moses J, Christakopoulos G, Tarar MNJ, Rangan BV, Lembo N, Garcia S, Cipher D, Thompson CA, Banerjee S, Brilakis ES. Development and Validation of a Novel Scoring System for Predicting Technical Success of Chronic Total Occlusion Percutaneous Coronary Interventions: The PROGRESS CTO (Prospective Global Registry for the Study of Chronic Total Occlusion Intervention) Score. *JACC Cardiovasc Interv.* 2016;9:1-9.

100. Morino Y, Abe M, Morimoto T, Kimura T, Hayashi Y, Muramatsu T, Ochiai M, Noguchi Y, Kato K, Shibata Y, Hiasa Y, Doi O, Yamashita T, Hinohara T, Tanaka H, Mitsudo K; J-CTO Registry Investigators. Predicting successful guidewire crossing through chronic total occlusion of native coronary lesions within 30 minutes: the J-CTO (Multicenter CTO Registry in Japan) score as a difficulty grading and time assessment tool. *JACC Cardiovasc Interv.* 2011;4:213-21.

101. Galassi AR, Boukhris M, Azzarelli S, Castaing M, Marzà F, Tomasello SD. Percutaneous Coronary Revascularization for Chronic Total Occlusions: A Novel Predictive Score of Technical Failure Using Advanced Technologies. *JACC Cardiovasc Interv.* 2016;9:911-22.

102. Alessandrino G, Chevalier B, Lefèvre T, Sanguineti F, Garot P, Unterseeh T, Hovasse T, Morice MC, Louvard Y. A Clinical and Angiographic Scoring System to Predict the Probability of Successful First-Attempt Percutaneous Coronary Intervention in Patients With Total Chronic Coronary Occlusion. *JACC Cardiovasc Interv.* 2015;8:1540-8.

103. Maeremans J, Spratt JC, Knaapen P, Walsh S, Agostoni P, Wilson W, Avran A, Faurie B, Bressollette E, Kayaert P, Bagnall AJ, Smith D, McEntegart MB, Smith WHT, Kelly P, Irving J, Smith EJ, Strange JW, Dens J. Towards a contemporary, comprehensive scoring system for determining technical outcomes of hybrid percutaneous chronic total occlusion treatment: The RECHARGE score. *Catheter Cardiovasc Interv.* 2018;91:192-202.

104. Li J, Wang R, Tesche C, Schoepf UJ, Pannell JT, He Y, Huang R, Chen Y, Li J, Song X. CT Angiography-Derived RECHARGE Score Predicts Successful Percutaneous Coronary Intervention in Patients with Chronic Total Occlusion. *Korean J Radiol.* 2021;22:697-705.

105. Li Y, Xu N, Zhang J, Li M, Lu Z, Wei M, Lu B, Zhang Y. Procedural success of CTO recanalization: Comparison of the J-CTO score determined by coronary CT angiography to invasive angiography. *J Cardiovasc Comput Tomogr.* 2015;9:578-84.

106. Khanna R, Chandra D, Pandey M, Sonam B, Ashfaq F, Goel P. A weighted angiographic scoring model (W-CTO score) to predict success of antegrade wire crossing in chronic total occlusion: analysis from a single centre W-CTO score in CTO wire crossing. *AsiaIntervention*. 2018;4:18-25.

107. Ellis SG, Nair R, Whitlow PL, Burke MN, Murad MB, Graham JJ, Badawi R, Toma C, Meltser H, Buller C; CAPS Group. Predictors of Successful Hybrid-Approach Chronic Total Coronary Artery Occlusion Stenting: An Improved Model With Novel Correlates. *JACC Cardiovasc Interv.* 2017;10:1089-98.

109. Yu CW, Lee HJ, Suh J, Lee NH, Park SM, Park TK, Yang JH, Song YB, Hahn JY, Choi SH, Gwon HC, Lee SH, Choe YH, Kim SM, Choi JH. Coronary Computed Tomography Angiography Predicts Guidewire Crossing and Success of Percutaneous Intervention for Chronic Total Occlusion: Korean Multicenter CTO CT Registry Score as a Tool for Assessing Difficulty in Chronic Total Occlusion Percutaneous Coronary Intervention. *Circ Cardiovasc Imaging*. 2017;10:e005800.

110. Mohandes M, Moreno C, Fuertes M, Rojas S, Pernigotti A, Zambrano D, Doblas V, Fernández F, Guarinos J, Bardají A. New scoring system for predicting percutaneous coronary intervention of chronic total occlusion success: Impact of operator's experience. *Cardiol J.* 2021 Sep 28. [Epub ahead of print].

111. Patel VG, Brayton KM, Tamayo A, Mogabgab O, Michael TT, Lo N, Alomar M, Shorrock D, Cipher D, Abdullah S, Banerjee S, Brilakis ES. Angiographic success and procedural complications in patients undergoing percutaneous coronary chronic total occlusion interventions: a weighted meta-analysis of 18,061 patients from 65 studies. *JACC Cardiovasc Interv.* 2013;6:128-36.

112. Karacsonyi J, Vemmou E, Nikolakopoulos ID, Ungi I, Rangan BV, Brilakis ES. Complications of chronic total occlusion percutaneous coronary intervention. *Neth Heart J.* 2021;29:60-7.

113. Moroni F, Brilakis ES, Azzalini L. Chronic total occlusion percutaneous coronary intervention: managing perforation complications. *Expert Rev Cardiovasc Ther.* 2021; 19:71-87.

114. Colombo F, Bernardi A, Garbo R. Chronic total occlusion percutaneous coronary intervention complications: prevention and management. *Vessel Plus.* 2019;2019.

115. Gasparini GL, Sanz-Sanchez J, Regazzoli D, Boccuzzi G, Oreglia JA, Gagnor A, Mazzarotto P, Belli G, Garbo R. Device entrapment during percutaneous coronary intervention of chronic total occlusions: incidence and management strategies. *EuroIntervention*. 2021;17:212-9.

116. Rigger J, Hanratty CG, Walsh SJ. Common and uncommon CTO complications. *Interv Cardiol.* 2018;13:121-5.

117. Schulz-Schüpke S, Helde S, Gewalt S, Ibrahim T, Linhardt M, Haas K, Hoppe K, Böttiger C, Groha P, Bradaric C, Schmidt R, Bott-Flügel L, Ott I, Goedel J, Byrne RA, Schneider S, Burgdorf C, Morath T, Kufner S, Joner M, Cassese S, Hoppmann P, Hengstenberg C, Pache J, Fusaro M, Massberg S, Mehilli J, Schunkert H, Laugwitz KL, Kastrati A; Instrumental Sealing of Arterial Puncture Site—CLOSURE Device vs Manual Compression (ISAR-CLOSURE) Trial Investigators. Comparison of vascular closure devices vs manual compression after femoral artery puncture the ISAR-CLOSURE randomized clinical trial. *JAMA*. 2014;312:1981-7.

118. Rao SV, Stone GW. Arterial access and arteriotomy site closure devices. *Nat Rev Cardiol.* 2016;13:641-50.

119. Amponsah MK, Tayal R, Khakwani Z, Sinclair M, Wasty N. Safety and Efficacy of a Novel "Hybrid Closure" Technique in Large-Bore Arteriotomies. *Int J Angiol.* 2017;26:116-20.

120. Del Prete A, Della Rocca DG, Calcagno S, Di Pietro R, Del Prete G, Biondi-Zoccai G, Raponi M, Scappaticci M, Di Matteo A, Natale A, Versaci F. Perclose Proglide<sup>™</sup> for vascular closure. *Future Cardiol.* 2021;17:269-82.

121. Janssen H, Killer-Oberpfalzer M, Lange R. Closure of large bore 9 F arterial puncture sites with the AngioSeal STS device in acute stroke patients after intravenous recombinant tissue plasminogen activator (rt-PA). *J Neurointerv Surg.* 2019;11:28-30. 122. Werner GS, Glaser P, Coenen A, Moehlis H, Tischer KH, Koch M, Klingenbeck R. Reduction of radiation exposure during complex interventions for chronic total coronary occlusions: Implementing low dose radiation protocols without affecting proce-

dural success rates. *Catheter Cardiovasc Interv.* 2017;89:1005-12. 123. Werner GS, Avran A, Mashayekhi K, Reifart J, Galassi AR, Boudou N, Meyer-Gessner M, Garbo R, Buettner IH, Bufe A. Spratt IC, Bryniarski L, Kalnins A.

Gessner M, Garbo R, Buettner JH, Bufe A, Spratt JC, Bryniarski L, Kalnins A, Lismanis A, Christiansen EH, Martin-Yuste V, Isaaz K, Sianos G, Gagnor A, di Mario C, Hildick-Smith D, Serra A, Grancini L, Reifart N. Radiation Exposure for Percutaneous Interventions of Chronic Total Coronary Occlusions in a Multicenter Registry: The Influence of Operator Variability and Technical Set-up. *J Invasive Cardiol.* 2021;33:E146-54.

124. Tesselaar E, Macková P, Pagonis C, Saers S, Ahle M, Sandborg M. Measurement of skin dose and radiation-induced changes in skin microcirculation in Chronic Total Occlusion Percutaneous Cardiac Interventions (CTO-PCI). *Radiat Prot Dosimetry.* 2021;195:257-63.

125. Januszek RA, Bryniarski L, Siudak Z, Malinowski KP, Surowiec S, Bryniarski K, Jędrychowska M, Wańha W, Bartuś K, Wojakowski W, Wójcik J, Legutko J, Surdacki A, Bartuś S. Predictors and trends of contrast use and radiation exposure in a large cohort of patients treated with percutaneous coronary interventions: Chronic

total occlusion analysis based on a national registry. *Cardiol J.* 2021 Oct 13. [Epub ahead of print].

126. Abdelaal E, Plourde G, MacHaalany J, Arsenault J, Rimac G, Déry JP, Barbeau G, Larose E, De Larochellière R, Nguyen CM, Allende R, Ribeiro H, Costerousse O, Mongrain R, Bertrand OF; Interventional Cardiologists at Quebec Heart-Lung Institute. Effectiveness of low rate fluoroscopy at reducing operator and patient radiation dose during transradial coronary angiography and interventions. *JACC Cardiovasc Interv.* 2014;7:567-74.

127. Werner GS, Yaginuma K, Koch M, Tischer K, Silber M, Werner J, Keuser T, Moehlis H. Modulated radiation protocol achieves marked reduction of radiation exposure for chronic total coronary occlusion intervention. *Catheter Cardiovasc Interv.* 2021;97:1196-206.

128. Lee SH, Yang JH, Choi SH, Park TK, Jang WJ, Song YB, Hahn JY, Choi JH, Gwon HC. Duration of dual antiplatelet therapy in patients treated with percutaneous coronary intervention for coronary chronic total occlusion. *PLoS One.* 2017;12: e0176737.

129. Sachdeva A, Hung YY, Solomon MD, McNulty EJ. Duration of Dual Antiplatelet Therapy After Percutaneous Coronary Intervention for Chronic Total Occlusion. *Am J Cardiol.* 2020;132:44-51.

130. Valgimigli M, Bueno H, Byrne RA, Collet JP, Costa F, Jeppsson A, Jüni P, Kastrati A, Kolh P, Mauri L, Montalescot G, Neumann FJ, Petricevic M, Roffi M, Steg PG, Windecker S, Zamorano JL, Levine GN; ESC Scientific Document Group; ESC Committee for Practice Guidelines (CPG); ESC National Cardiac Societies. 2017 ESC focused update on dual antiplatelet therapy in coronary artery disease developed in collaboration with EACTS: The Task Force for dual antiplatelet therapy in coronary artery disease of the European Society of Cardiology (ESC) and of the European Association for Cardio-Thoracic Surgery (EACTS). *Eur Heart J.* 2018;39:213-60.

131. De Gregorio MG, Marcucci R, Migliorini A, Gori AM, Giusti B, Vergara R, Paniccia R, Carrabba N, Marchionni N, Valenti R. Clinical Implications of "Tailored" Antiplatelet Therapy in Patients With Chronic Total Occlusion. *J Am Heart Assoc.* 2020;9:e014676.

132. Xenogiannis I, Varlamos C, Benetou DR, Alexopoulos D. Antithrombotic therapy in chronic total occlusion interventions. US Cardiology Review. 2021;15:e10.

133. Li Y, Li J, Qiu M, Ma S, Na K, Li X, Qi Z, Chen S, Li Y, Han Y. Ticagrelor versus clopidogrel in patients with acute coronary syndrome undergoing complex percutaneous coronary intervention. *Catheter Cardiovasc Interv.* 2022;99 Suppl 1:1395-402.

134. Konstantinidis NV, Werner GS, Deftereos S, Di Mario C, Galassi AR, Buettner JH, Avran A, Reifart N, Goktekin O, Garbo R, Bufe A, Mashayekhi K, Boudou N, Meyer-Geßner M, Lauer B, Elhadad S, Christiansen EH, Escaned J, Hildick-Smith D, Carlino M, Louvard Y, Lefèvre T, Angelis L, Giannopoulos G, Sianos G; Euro CTO Club. Temporal Trends in Chronic Total Occlusion Interventions in Europe. *Circ Cardiovasc Interv*: 2018;11:e006229.

135. Pyxaras SA, Galassi AR, Werner GS, Avran A, Garbo R, Goktekin O, Boudou N, Bufe A, Sianos G, Gasparini GL, La Manna A, Weber-Albers J, Lefèvre T, Sevket G, Hildick-Smith D, Escaned J, Meyer-Gessner M, Bryniarski L, Di Mario C, Mashayekhi K. Dual lumen microcatheters for recanalisation of chronic total occlusions: a EuroCTO Club expert panel report. *EuroIntervention*. 2021;17:e966-70.

136. Christopoulos G, Kotsia AP, Brilakis ES. The Double-Blind Stick-and-Swap Technique for True Lumen Re-entry After Subintimal Crossing of Coronary Chronic Total Occlusions. *J Invasive Cardiol.* 2015;27:E199-202.

137. Karacsonyi J, Tajti P, Rangan BV, Halligan SC, Allen RH, Nicholson WJ, Harvey JE, Spaedy AJ, Jaffer FA, Grantham JA, Salisbury A, Hart AJ, Safley DM, Lombardi WL, Hira R, Don C, McCabe JM, Burke MN, Alaswad K, Koenig GC, Sanghvi KA, Ice D, Kovach RC, Varghese V, Murad B, Baran KW, Resendes E, Martinez-Parachini JR, Karatasakis A, Danek BA, Iwnetu R, Roesle M, Khalili H, Banerjee S, Brilakis ES. Randomized Comparison of a CrossBoss First Versus Standard Wire Escalation Strategy for Crossing Coronary Chronic Total Occlusions: The CrossBoss First Trial. *JACC Cardiovasc Interv.* 2018;11:225-33.

138. Maeremans J, Walsh S, Knaapen P, Spratt JC, Avran A, Hanratty CG, Faurie B, Agostoni P, Bressollette E, Kayaert P, Bagnall AJ, Egred M, Smith D, Chase A, McEntegart MB, Smith WH, Harcombe A, Kelly P, Irving J, Smith EJ, Strange JW, Dens J. The Hybrid Algorithm for Treating Chronic Total Occlusions in Europe: The RECHARGE Registry. *J Am Coll Cardiol.* 2016;68:1958-70.

139. Garbo R, Iannaccone M, Sanchez JS, Oreglia JA, Gagnor A, Gasparini GL. The ReCross dual-lumen microcatheter versatility during percutaneous coronary intervention of chronic total coronary occlusions. [Article in Spanish]. *REC Interv Cardiol.* 2022;4:67-9.

140. Karatasakis A, Danek BA, Karmpaliotis D, Alaswad K, Jaffer FA, Yeh RW, Patel MP, Bahadorani JN, Wyman RM, Lombardi WL, Grantham JA, Kandzari DE, Lembo NJ, Doing AH, Moses JW, Kirtane AJ, Garcia S, Parikh MA, Ali ZA, Karacsonyi J, Kalra S, Rangan BV, Kalsaria P, Thompson CA, Banerjee S, Brilakis ES. Impact of Proximal Cap Ambiguity on Outcomes of Chronic Total Occlusion

Percutaneous Coronary Intervention: Insights From a Multicenter US Registry. *J Invasive Cardiol.* 2016;28:391-6.

141. Vo MN, Karmpaliotis D, Brilakis ES. "Move the cap" technique for ambiguous or impenetrable proximal cap of coronary total occlusion. *Catheter Cardiovasc Interv.* 2016;87:742-8.

142. Roy J, Hill J, Spratt JC. The "side-BASE technique": Combined side branch anchor balloon and balloon assisted sub-intimal entry to resolve ambiguous proximal cap chronic total occlusions. *Catheter Cardiovasc Interv.* 2018;92:E15-9.

143. Carlino M, Ruparelia N, Thomas G, Brooks M, Uretsky BF, Brilakis ES, Karmpaliotis D, Hanratty C, Walsh S, Spratt J, Colombo A. Modified contrast microinjection technique to facilitate chronic total occlusion recanalization. *Catheter Cardiovasc Interv.* 2016;87:1036-41.

144. Surmely JF, Tsuchikane E, Katoh O, Nishida Y, Nakayama M, Nakamura S, Oida A, Hattori E, Suzuki T. New concept for CTO recanalization using controlled antegrade and retrograde subintimal tracking: the CART technique. *J Invasive Cardiol.* 2006;18:334-8.

145. Sianos G, Barlis P, Di Mario C, Papafaklis MI, Büttner J, Galassi AR, Schofer J, Werner G, Lefevre T, Louvard Y, Serruys PW, Reifart N: EuroCTO Club. European experience with the retrograde approach for the recanalisation of coronary artery chronic total occlusions. A report on behalf of the EuroCTO club. *EuroIntervention*. 2008;4:84-92.

146. Di Mario C, Werner GS, Sianos G, Galassi AR, Büttner J, Dudek D, Chevalier B, Lefevre T, Schofer J, Koolen J, Sievert H, Reimers B, Fajadet J, Colombo A, Gershlick A, Serruys PW, Reifart N. European perspective in the recanalisation of Chronic Total Occlusions (CTO): consensus document from the EuroCTO Club. *EuroIntervention*. 2007;3:30-43.

147. Suzuki Y, Tsuchikane E, Katoh O, Muramatsu T, Muto M, Kishi K, Hamazaki Y, Oikawa Y, Kawasaki T, Okamura A. Outcomes of Percutaneous Coronary Interventions for Chronic Total Occlusion Performed by Highly Experienced Japanese Specialists: The First Report From the Japanese CTO-PCI Expert Registry. *JACC Cardiovasc Interv.* 2017;10:2144-54.

148. Levin DC. Pathways and functional significance of the coronary collateral circulation. *Circulation*. 1974;50:831-7.

149. McEntegart MB, Badar AA, Ahmad FA, Shaukat A, MacPherson M, Irving J, Strange J, Bagnall AJ, Hanratty CG, Walsh SJ, Werner GS, Spratt JC. The collateral circulation of coronary chronic total occlusions. *EuroIntervention*. 2016;11:1596-603.

150. Werner GS, Ferrari M, Heinke S, Kuethe F, Surber R, Richartz BM, Figulla HR. Angiographic assessment of collateral connections in comparison with invasively determined collateral function in chronic coronary occlusions. *Circulation*. 2003;107: 1972-7.

151. Huang CC, Lee CK, Meng SW, Hung CS, Chen YH, Lin MS, Yeh CF, Kao HL. Collateral Channel Size and Tortuosity Predict Retrograde Percutaneous Coronary Intervention Success for Chronic Total Occlusion. *Circ Cardiovasc Interv.* 2018; 11:e005124.

152. Nagamatsu W, Tsuchikane E, Oikawa Y, Sumitsuji S, Igarashi Y, Yoshikawa R, Muto M, Okada H, Katoh O. Successful guidewire crossing via collateral channel at retrograde percutaneous coronary intervention for chronic total occlusion: the J-Channel score. *EuroIntervention*. 2020;15:e1624-32.

153. Dautov R, Urena M, Nguyen CM, Gibrat C, Rinfret S. Safety and effectiveness of the surfing technique to cross septal collateral channels during retrograde chronic total occlusion percutaneous coronary intervention. *EuroIntervention*. 2017;12:e1859-67.

154. Tsuchikane E, Katoh O, Kimura M, Nasu K, Kinoshita Y, Suzuki T. The first clinical experience with a novel catheter for collateral channel tracking in retrograde approach for chronic coronary total occlusions. *JACC Cardiovasc Interv.* 2010;3: 165-71.

155. Rathore S, Katoh O, Tuschikane E, Oida A, Suzuki T, Takase S. A novel modification of the retrograde approach for the recanalization of chronic total occlusion of the coronary arteries: intravascular ultrasound-guided reverse controlled antegrade and retrograde tracking. *JACC Cardiovasc Interv.* 2010;3:155-64.

156. Sumitsuji S, Inoue K, Ochiai M, Tsuchikane E, Ikeno F. Fundamental wire technique and current standard strategy of percutaneous intervention for chronic total occlusion with histopathological insights. *JACC Cardiovasc Interv.* 2011;4:941-51.

157. Matsuno S, Tsuchikane E, Harding SA, Wu EB, Kao HL, Brilakis ES, Mashayekhi K, Werner GS. Overview and proposed terminology for the reverse controlled antegrade and retrograde tracking (reverse CART) techniques. *EuroIntervention*. 2018;14:94-101.

158. Wilson WM, Walsh SJ, Bagnall A, Yan AT, Hanratty CG, Egred M, Smith E, Oldroyd KG, McEntegart M, Irving J, Douglas H, Strange J, Spratt JC. One-year outcomes after successful chronic total occlusion percutaneous coronary intervention: The impact of dissection re-entry techniques. *Catheter Cardiovasc Interv.* 2017;90: 703-12. 159. Huang Z, Zhang B, Chai W, Ma D, Liao H, Zhong Z, Wang F, Lin J. Usefulness and Safety of a Novel Modification of the Retrograde Approach for the Long Tortuous Chronic Total Occlusion of Coronary Arteries. *Int Heart J.* 2017;58:351-6.

160. Vo MN, Ravandi A, Brilakis ES. "Tip-in" technique for retrograde chronic total occlusion revascularization. *J Invasive Cardiol*. 2015;27:E62-4.

161. Abdalwahab A, Farag M, Brilakis ES, Galassi AR, Egred M. Management of Coronary Artery Perforation. *Cardiovasc Revasc Med.* 2021;26:55-60.

162. El Sabbagh A, Patel VG, Jeroudi OM, Michael TT, Alomar ME, Mogabgab O, Fuh E, Roesle M, Rangan BV, Abdullah S, Hastings JL, Grodin J, Kumbhani DJ, Alexopoulos D, Fasseas P, Banerjee S, Brilakis ES. Angiographic success and procedural complications in patients undergoing retrograde percutaneous coronary chronic total occlusion interventions: a weighted meta-analysis of 3,482 patients from 26 studies. *Int J Cardiol.* 2014;174:243-8.

163. Garbo R, Oreglia JA, Gasparini GL. The Balloon-Microcatheter technique for treatment of coronary artery perforations. *Catheter Cardiovasc Interv.* 2017;89: E75-83.

164. Fairley SL, Donnelly PM, Hanratty CG, Walsh SJ. Images in cardiovascular medicine. Interventricular septal hematoma and ventricular septal defect after retrograde intervention for a chronic total occlusion of a left anterior descending coronary artery. *Circulation*. 2010;122:e518-21.

165. Jackson MWP, Lee D, Egred M. Septal Hematoma: A Rare But Potentially Serious Complication of Retrograde CTO-PCI. *J Invasive Cardiol*. 2019;31:E47-8.

166. Hirai T, Nicholson WJ, Sapontis J, Salisbury AC, Marso SP, Lombardi W, Karmpaliotis D, Moses J, Pershad A, Wyman RM, Spaedy A, Cook S, Doshi P, Federici R, Nugent K, Gosch KL, Spertus JA, Grantham JA; OPEN-CTO Study Group. A Detailed Analysis of Perforations During Chronic Total Occlusion Angioplasty. *JACC Cardiovasc Interv.* 2019;12:1902-12.

167. Rathore S, Terashima M, Suzuki T. Value of intravascular ultrasound in the management of coronary chronic total occlusions. *Catheter Cardiovasc Interv.* 2009;74: 873-8.

168. Xenogiannis I, Tajti P, Karmpaliotis D, Garbo R, Gagnor A, Burke MN, Brilakis ES. Intravascular Imaging for Chronic Total Occlusion Intervention. *Curr Cardiovasc Imaging Rep.* 2018;11:31.

169. Galassi AR, Sumitsuji S, Boukhris M, Brilakis ES, Di Mario C, Garbo R, Spratt JC, Christiansen EH, Gagnor A, Avran A, Sianos G, Werner GS. Utility of Intravascular Ultrasound in Percutaneous Revascularization of Chronic Total Occlusions: An Overview. *JACC Cardiovasc Interv.* 2016;9:1979-91.

170. Walsh SJ, Hanratty CG, McEntegart M, Strange JW, Rigger J, Henriksen PA, Smith EJ, Wilson SJ, Hill JM, Mehmedbegovic Z, Chevalier B, Morice MC, Spratt JC. Intravascular Healing Is Not Affected by Approaches in Contemporary CTO PCI: The CONSISTENT CTO Study. *JACC Cardiovasc Interv.* 2020;13:1448-57.

171. Xhepa E, Cassese S, Ndrepepa G, Joner M, Kufner S, Aytekin A, Lahmann AL, Voll F, Fusaro M, Pinieck S, Schunkert H, Kastrati A, Fusaro M. Clinical and angiographic outcomes of crossing techniques for coronary chronic total occlusions: the ISAR-CTO registry. *EuroIntervention*. 2021;17:e656-63.

172. Zhang J, Gao X, Kan J, Ge Z, Han L, Lu S, Tian N, Lin S, Lu Q, Wu X, Li Q, Liu Z, Chen Y, Qian X, Wang J, Chai D, Chen C, Li X, Gogas BD, Pan T, Shan S, Ye F, Chen SL. Intravascular Ultrasound Versus Angiography-Guided Drug-Eluting Stent Implantation: The ULTIMATE Trial. *J Am Coll Cardiol.* 2018;72:3126-37.

173. di Mario C, Koskinas KC, Räber L. Clinical Benefit of IVUS Guidance for Coronary Stenting: The ULTIMATE Step Toward Definitive Evidence? *J Am Coll Cardiol.* 2018;72:3138-41.

174. Park JJ, Chae IH, Cho YS, Kim SW, Yang HM, Seo JB, Kim SY, Oh IY, Yoon CH, Suh JW, Park KW, Chung WY, Youn TJ, Choi DJ, Kim HS. The recanalization of chronic total occlusion leads to lumen area increase in distal reference segments in selected patients: an intravascular ultrasound study. *JACC Cardiovasc Interv.* 2012;5: 827-36.

175. Kim YH, Her AY, Rha SW, Choi BG, Choi SY, Byun JK, Park Y, Kang DO, Jang WY, Kim W, Baek JY, Choi WG, Kang TS, Ahn J, Park SH, Park JY, Lee MH, Choi CU, Park CG, Seo HS. Five-year clinical outcomes of first-generation versus second-generation drug-eluting stents following coronary chronic total occlusion intervention. *J Geriatr Cardiol.* 2019;16:639-47.

176. Hong SJ, Kim BK, Shin DH, Kim JS, Hong MK, Gwon HC, Kim HS, Yu CW, Park HS, Chae IH, Rha SW, Lee SH, Kim MH, Hur SH, Jang Y; K-CTO Registry. Usefulness of intravascular ultrasound guidance in percutaneous coronary intervention with second-generation drug-eluting stents for chronic total occlusions (from the Multicenter Korean-Chronic Total Occlusion Registry). *Am J Cardiol.* 2014;114: 534-40.

177. Kim BK, Shin DH, Hong MK, Park HS, Rha SW, Mintz GS, Kim JS, Kim JS, Lee SJ, Kim HY, Hong BK, Kang WC, Choi JH, Jang Y; CTO-IVUS Study Investigators. Clinical Impact of Intravascular Ultrasound – Guided Chronic Total

Occlusion Intervention With Zotarolimus-Eluting Versus Biolimus-Eluting Stent Implantation: Randomized Study. *Circ Cardiovasc Interv*. 2015;8:e002592.

178. Neishi Y, Okura H, Kume T, Fukuhara K, Yamada R, Yoshida K. Prediction of chronic vessel enlargement by a novel intravascular ultrasound finding. *Circ J*. 2015;79:607-12.

179. Shimizu K, Shimura T, Terashima M, Yamamoto M, Adachi Y, Kano S, Habara M, Nasu K, Koshida R, Kinoshita Y, Tsuchikane E, Matsubara T, Suzuki T. Incidence and Predictive Factors of Chronic Vessel Enlargement After Percutaneous Coronary Intervention for Severely Stenotic and Occluded Lesions. *Cardiovasc Revasc Med.* 2021;25:11-7.

180. Okuya Y, Saito Y, Takahashi T, Kishi K, Hiasa Y. Novel predictors of late lumen enlargement in distal reference segments after successful recanalization of coronary chronic total occlusion. *Catheter Cardiovasc Interv*, 2019;94:546-52.

181. Kereiakes DJ, Di Mario C, Riley RF, Fajadet J, Shlofmitz RA, Saito S, Ali ZA, Klein AJ, Price MJ, Hill JM, Stone GW. Intravascular Lithotripsy for Treatment of Calcified Coronary Lesions: Patient-Level Pooled Analysis of the Disrupt CAD Studies. *JACC Cardiovasc Interv.* 2021;14:1337-48.

182. Øksnes A, Cosgrove C, Walsh S, Løland KH, Laffan J, Biswas S, Shaukat A, Hanratty C, Strange J, Spratt JCS, McEntegart M. Intravascular Lithotripsy for Calcium Modification in Chronic Total Occlusion Percutaneous Coronary Intervention. *J Interv Cardiol.* 2021;2021:9958035.

183. Rola P, Włodarczak A, Barycki M, Pęcherzewski M, Kulczycki JJ, Szudrowicz M, Jastrzębski A, Furtan Ł, Doroszko A, Lesiak M. Shockwave intravascular lithotripsy as a novel strategy for balloon undilatable heavily calcified chronic total occlusion lesions. *Cardiol J.* 2021 Sep 28. [Epub ahead of print].

184. Maeremans J, Dens J, Spratt JC, Bagnall AJ, Stuijfzand W, Nap A, Agostoni P, Wilson W, Hanratty CG, Wilson S, Faurie B, Avran A, Bressollette E, Egred M, Knaapen P, Walsh S; RECHARGE Investigators. Antegrade Dissection and Re-entry as Part of the Hybrid Chronic Total Occlusion Revascularization Strategy: A Subanalysis of the RECHARGE Registry (Registry of CrossBoss and Hybrid Procedures in France, the Netherlands, Belgium and United Kingdom). *Circ Cardiovasc Interv.* 2017;10:e004791.

185. Strauss BH, Osherov AB, Radhakrishnan S, Mancini GB, Manners A, Sparkes JD, Chisholm RJ. Collagenase Total Occlusion-1 (CTO-1) trial: a phase I, dose-escalation, safety study. *Circulation.* 2012;125:522-8.

186. Graham JJ, Bagai A, Wijeysundera H, Weisz G, Rinfret S, Dick A, Jolly SS, Schaempert E, Mansour S, Dzavik V, Henriques JPS, Elbarouni B, Vo MN, Teefy P, Goodhart D, Mancini GBJ, Strauss BH, Buller CE. Collagenase to facilitate guidewire crossing in chronic total occlusion PCI—The Total Occlusion Study in Coronary Arteries-5 (TOSCA-5) trial. *Catheter Cardiovasc Interv.* 2022;99:1065-73.

187. Elbasha K, Richardt G, Hemetsberger R, Allali A. Lithoplasty-Facilitated Proximal Cap Penetration of a Calcified Chronic Total Occlusion Coronary Lesion. *JACC Case Rep.* 2022;4:44-8.

188. Kanno D, Tsuchikane E, Nasu K, Katoh O, Kashima Y, Kaneko U, Fujita T, Suzuki Y, Suzuki T. Initial results of a first-in-human study on the PlasmaWire<sup>TM</sup> System, a new radiofrequency wire for recanalization of chronic total occlusions. *Catheter Cardiovasc Interv.* 2018;91:1045-51.

189. Werner GS. Use of Coronary Computed Tomographic Angiography to Facilitate Percutaneous Coronary Intervention of Chronic Total Occlusions. *Circ Cardiovasc Interv*. 2019;12:e007387.

190. Hong SJ, Kim BK, Cho I, Kim HY, Rha SW, Lee SH, Park SM, Kim YH, Chang HJ, Ahn CM, Kim JS, Ko YG, Choi D, Hong MK, Jang Y; CT-CTO Investigators. Effect of Coronary CTA on Chronic Total Occlusion Percutaneous Coronary Intervention: A Randomized Trial. *JACC Cardiovasc Imaging*. 2021;14:1993-2004.

191. Xenogiannis I, Jaffer FA, Shah AR, Omer M, Megaly M, Vemmou E, Nikolakopoulos I, Rangan B 5th, Garcia S, Lesser JR, Cavalcante JL, Burke MN,

Brilakis ES. Computed tomography angiography co-registration with real-time fluoroscopy in percutaneous coronary intervention for chronic total occlusions. *EuroIntervention*. 2021;17:e433-5.

192. Kimura BJ, Tsimikas S, Bhargava V, Demaria AN, Penny WF. Subintimal wire position during angioplasty of a chronic total coronary occlusion: detection and subsequent procedural guidance by intravascular ultrasound. *Cathet Cardiovasc Diagn.* 1995;35:262-5.

193. Galassi AR, Tomasello SD, Costanzo L, Campisano MB, Barrano G, Ueno M, Tello-Montoliu A, Tamburino C. Mini-STAR as bail-out strategy for percutaneous coronary intervention of chronic total occlusion. *Catheter Cardiovasc Interv.* 2012;79:30-40.

194. Smith EJ, Di Mario C, Spratt JC, Hanratty CG, de Silva R, Lindsay AC, Grantham JA. Subintimal TRAnscatheter Withdrawal (STRAW) of hematomas compressing the distal true lumen: a novel technique to facilitate distal reentry during recanalization of chronic total occlusion (CTO). *J Invasive Cardiol.* 2015;27:E1-4.

195. Galassi AR, Sianos G, Werner GS, Escaned J, Tomasello SD, Boukhris M, Castaing M, Büttner JH, Bufe A, Kalnins A, Spratt JC, Garbo R, Hildick-Smith D, Elhadad S, Gagnor A, Lauer B, Bryniarski L, Christiansen EH, Thuesen L, Meyer-Geßner M, Goktekin O, Carlino M, Louvard Y, Lefèvre T, Lismanis A, Gelev VL, Serra A, Marzà F, Di Mario C, Reifart N; Euro CTO Club. Retrograde Recanalization of Chronic Total Occlusions in Europe: Procedural, In-Hospital, and Long-Term Outcomes From the Multicenter ERCTO Registry. J Am Coll Cardiol. 2015;65: 2388-400.

196. Tajti P, Xenogiannis I, Gargoulas F, Karmpaliotis D, Alaswad K, Jaffer FA, Patel M, Burke NM, Garcia S, Krestyaninov O, Koutouzis M, Jaber W, Brilakis ES; Collaborators. Technical and procedural outcomes of the retrograde approach to chronic total occlusion interventions. *EuroIntervention*. 2020;16:e891-9.

197. Kalra S, Doshi D, Sapontis J, Kosmidou I, Kirtane AJ, Moses JW, Riley RF, Jones P, Nicholson WJ, Salisbury AC, Lombardi WL, McCabe JM, Pershad A, Hirai T, Hakemi E, Russo JJ, Prasad M, Ahmad Y, Hatem R, Gkargkoulas F, Spertus JA, Wyman RM, Jaffer F, Spaedy A, Cook S, Marso SP, Nugent K, Federici R, Yeh RW, Leon MB, Stone GW, Ali ZA, Parikh MA, Maehara A, Cohen DJ, Batres C, Grantham JA, Karmpaliotis D. Outcomes of retrograde chronic total occlusion percutaneous coronary intervention: A report from the OPEN-CTO registry. *Catheter Cardiovasc Interv*: 2021;97:1162-73.

#### Supplementary data

**Supplementary Appendix 1.** Patient informed consent for chronic total occlusion (CTO) recanalisation.

**Supplementary Table 1.** Currently most used microcatheters for antegrade CTO PCI.

**Supplementary Table 2.** Currently most used guidewires for antegrade CTO PCI.

Supplementary Figure 1. CTO scores compared.

**Supplementary Figure 2.** Contemporary parallel wiring using a dual lumen microcatheter.

The supplementary data are published online at: https://eurointervention.pcronline.com/ doi/10.4244/EIJ-D-21-01117



#### Supplementary data

## Supplementary Appendix 1. Patient informed consent for chronic total occlusion (CTO) recanalisation

#### What is a coronary chronic total occlusion?

A CTO is defined as a total occlusion (100%) of a coronary artery without antegrade blood flow, of at least three months duration. This condition is present in 15-20% of patients with coronary artery disease and in 50-70% of patients who underwent coronary artery bypass surgery. Usually, collateral branches, originating from the same or other coronary arteries, maintain the blood flow to the heart muscle (myocardium), but in almost all patients the presence of a CTO leads to a reduced supply of oxygen and nutrients to the myocardium (myocardial ischaemia) and is therefore associated with an increased risk of mortality, life-threatening arrhythmias and symptoms such as chest pain (angina), shortness of breath or increased fatigability.

#### How is CTO recanalisation performed?

Percutaneous coronary intervention (PCI) of a CTO is a procedure that consists of crossing the occlusion by using special guidewires, over which balloon catheters can be advanced to dilate the occluded segment, allowing blood to flow through it again. Depending on the site of the occlusion, its length, the presence of collateral branches, tortuosity, calcifications, and other anatomical and clinical features, crossing the occlusion can be more or less difficult. Its duration is therefore variable but generally a procedure to cross a complete occlusion requires more time than a PCI of a non-occluded vessel, sometimes up to 90-120 minutes or more. In most cases it is necessary and desirable to use two different arterial vascular accesses, which, at the cardiologist's discretion, may be in the groin (femoral), wrist (radial) or, more rarely, in the arm (brachial). The occlusion can be crossed through the vessel upstream of the occlusion (antegrade crossing) or downstream of the occlusion through collateral branches originating from other coronary arteries or, if they are present and approachable, through bypass grafts (retrograde crossing). In both cases the CTO can be crossed by sliding inside the occlusion itself or through the area immediately around the occlusion (subintimal space), sometimes with the assistance of special catheters which allow the re-entry in the vessel lumen. When the CTO is heavily calcified, it may be appropriate to use techniques which fragment or crack the calcium to facilitate the dilatation of the vessel: these techniques include the use of particular balloon catheters generating acoustic waves (intravascular lithotripsy), or rotating burrs (rotational and orbital atherectomy). After dilatation, it is almost always necessary to implant one or more metal prostheses that look like small hollow tubes, called stents, to reduce the risk of re-occlusion of the vessel. Stents are made of inert metal (stainless steel-based alloys) and therefore will not be rejected or cause allergies or tumours. Stents are embedded at high pressure into the wall of the artery: they will not move after deployment. Newer generation stents elute a drug in order to reduce the proliferation of tissue lining the artery wall, thus reducing the risk of the coronary artery re-closing (restenosis). After recanalisation of a CTO, particularly if stents are implanted, the patient is required to take daily medication to make the platelets less active (normally aspirin in combination with other antiplatelet agents). Dual antiplatelet therapy should be continued for a time depending on the clinical complexity of the coronary disease, patient's other co-pathologies and the number and length of stents implanted. A single antiplatelet drug must then be continued life-long. Let us know if you have allergies to aspirin or history of major bleedings in the past.

#### Benefits of a CTO recanalisation

CTO recanalisation restores normal blood flow in the occluded coronary artery. This will allow your heart to receive adequate blood flow both at rest and during physical exertion, resolving myocardial ischaemia and reducing episodes of angina and shortness of breath and improving your quality of life and exercise capacity, as demonstrated in hundreds of patients enrolled in randomised controlled clinical trials.

#### Expectations and risks

CTO recanalisation represents one of the most complex percutaneous revascularisation procedures, but in recent years the operators' increased experience and the refinements of the technique, together with the availability of dedicated high-performance equipment, resulted in an overall success rate of approximately 70-95%. The complexity of the procedure may lead to increased X-ray exposure time and higher doses of radiological contrast medium. To avoid these risks, when predetermined safely threshold of X-ray dose and contrast use are reached, it is general practice to interrupt the procedure without completing the recanalisation of the vessel (investment procedure).

Besides the general complications possible for all PCIs some complications are more specific of CTO recanalisation. They include:

- Coronary perforations (2.5-8.8%): they are mostly benign and, when it is only the wire piercing the occluded segment, the perforation only requires a reassessment of the strategy with the use of an additional antegrade wire (parallel wire technique) or a switch to retrograde. Other larger perforations may require a prolonged balloon inflation, implantation of a covered stent or embolisation with coils, thrombin or fat to be sealed. When the perforation results in an extravasation of blood inside the myocardium (intramural/septal hematoma) or in the sac encasing the heart (pericardial effusion) this may lead to inability of the heart to properly fill (pericardial tamponade, a complication which occurs in 0.3-0.9% of cases) and may require pericardiocentesis (puncture under echocardiographic guidance of the pericardium and insertion of a drainage) or, in exceptional cases, emergency reparative surgery.
- Periprocedural myocardial infarction (0.6-2.6%), which may be due to: injuries to the coronary artery from which collateral branches originate (donor vessel dissection/thrombosis/occlusion) (0.6%), injury to the CTO vessel distal to the occlusion, side branch occlusion, acute stent thrombosis (0.3%), or air/thrombus/plaque embolisation.
- Aortocoronary dissection (0.8-1.8%): deep engagement of the guide catheter into the occluded artery or forceful contrast injection at the ostium of the occluded artery may cause damage to the aortic wall, mostly causing a small haematoma that seals spontaneously over time but occasionally progressing to an aortic dissection requiring major surgical operation.
- Equipment loss/entrapment (1.5%): most of the times this only cause a prolongation of the procedure to retrieve it but a permanent loss of a small piece of wire within the occlusion or distal in the vessel is possible and mainly benign.
- Life-threatening arrhythmias (1.2%): delivery of an external electrical shock (defibrillation) might be required for malignant tachyarrhythmias or an extra-catheter can be inserted via the groin to electrically stimulate (pace) the heart in case of bradyarrhythmias.

- Acute heart failure and eventually cardiogenic shock (1.1%): if the use of drugs to support the heart is not sufficient additional catheters supporting or substituting the action of the failing heart could be needed. They all require additional catheters inserted from the groin and include intraortic balloon counterpulsation, a miniaturised pump aspirating blood from the left ventricle and ejecting it into the ascending aorta called Impella, veno-arterial extracorporeal circulation (ECMO). In some cases when the risk of heart failure during the procedure is high before starting, these catheters can be inserted before the procedure.
- Emergency cardiac surgery (0.1-0.7% of cases): this can be induced by the multiple complications indicated above but it is a very uncommon event.
- Death (0.2-0.9%).

Extracardiac complications may include:

- Vascular complications (related to the vessel puncture or closure), such as hematomas, pseudoaneurysms, arteriovenous fistulas, dissections and occlusions (0.5-1.5%)
- Contrast allergic reactions or contrast-induced nefropathy (0.8-3.8%)
- Neurological complications, such as stroke (<0.01%)
- Skin radiation injury (<0.01%)
- Major bleedings (0.4-0.8%)

Long-term complications that may occur days, months or years after the procedure include stent thrombosis, a rare event (0-3%) with the use of modern drug eluting stents. To avoid this event, it is essential that the patient takes the prescribed antiplatelet therapy, often including a combination of aspirin with a second blood thinning drug. Restenosis is an excessive proliferation of tissue within the stent that may lead to a recurrence of lumen narrowing (2-8%). When restenosis occurs, it can be treated with a new angioplasty.

The incidence of these complications depends on the patient's clinical condition (age, severity of coronary and cardiac disease, the presence of other associated conditions such as diabetes mellitus), the anatomical characteristics of the occlusion and the type of approach and technique used. Please discuss with the operator to have more precise rates of success and complications in your individual case based on the anatomic complexity of the occlusion and the strategy planned for recanalisation.

#### Alternatives to percutaneous recanalisation

- *1.* **Medical therapy**, that leaves the patient in the same condition as before, avoiding the risks of the procedure. Symptoms and impaired exercise capacity, if present, will remain.
- 2. Coronary artery bypass surgery, which requires open heart surgery but may be an alternative in patients with other indications to surgery (i.e., valvular heart diseases) or in diabetic patients with severe disease of the other coronary arteries in addition to the occluded one. This option should be discussed on a case-by-case basis with the doctor.

After CTO recanalisation, bed rest is recommended for a number of hours that varies according to the type of vascular access used (radial or femoral) and should be evaluated on a case-by-case basis. Radial access allows a faster mobilisation while with femoral access a bed rest of 6-12 hours is often necessary to achieve effective haemostasis. In any case, once mobilisation is achieved, all daily life activities can be resumed, always adhering to the indications that will be given at the time of discharge. Discharge from hospital is often performed the day after a CTO recanalisation. In the unfortunate event of complications, the hospitalisation will be prolonged according to its type and severity.

I am aware that it is my right to request further explanations at any time.

I am also aware that I may revoke my decisions expressed herein up to the time of procedure.

Date ..... Patient's signature

.....

Signature of a Family Member (if the patient is unable to provide a consent)

.....

Name and signature of the treating

doctor.....

Commercial	Company	Length (cm)*	Structural characteristics	Distal outer diameter
Name				( <b>Fr</b> )
Finecross	Terumo	130	Braided shaft	1.8
Supercross**	Teleflex	130	Braided shaft	1.8
Mamba	Boston Scientific	135	11 tapered filars	2.1
Nhancer ProX	IMDS	135	Tip-to-hub variable braid	2.3
Corsair Pro	Asahi Intecc	135	Stainless coil shaft with 10 braided wires	2.6
Caravel	Asahi Intecc	135	Braided shaft	1.9
Turnpike	Teleflex	135	Dual layer bidirectional coil	2.6
Turnpike Spiral	Teleflex	135	Dual layer bidirectional coil with a distal outer nylon coil	3.1
Tornus	Asahi Intecc	135	Stainless steel coil shaft	2.1/2.6
Turnpike Gold	Teleflex	135	Dual layer bidirectional coil with a gold-plated, stainless- steel tip	3.2

#### Supplementary Table 1. Currently most used microcatheters for antegrade CTO PCI.

\* Only the shorter length of all microcatheters reported for the antegrade approach.

\*\* Angled tip also available.

CTO: chronic total occlusion; PCI: percutaneous coronary intervention

### Supplementary Table 2. Currently most used guidewires for antegrade CTO PCI.

Commercial	Company	Tip-	Tip	Structural	Use
name		load	diameter	characteristics	
		(g)	(inch)		
Fielder XT	Asahi Intecc	0.8	0.009"	Tapered, polymer-	Soft-tissue tracking
				jacketed	
Fielder XT-A	Asahi Intecc	1.0	0.010"	Tapered, polymer-	
				jacketed, dual-core	
Fielder XT-R	Asahi Intecc	0.6	0.010"	Tapered, polymer-	
				jacketed, dual-core	
Fighter	Boston	1.2	0.009"	Tapered, polymer-	
	Scientific			jacketed	
Bandit	Teleflex	0.8	0.008"	Tapered, polymer-	
				jacketed	
Pilot 50	Abbott	1.5	0.014"	Hydrophilic, polymer	
	Vascular			jacketed, not-tapered	
Gaia I	Asahi Intecc	1.7	0.010"	Tapered, hydrophilic	Directional soft-tissue
				coating, dual-core	tracking
Gaia II	Asahi Intecc	3.5	0.011"	Tapered, hydrophilic	Directional fibrous plaque
				coating, dual-core	tracking
Raider	Teleflex	4.0	0.014"	Non-tapered, polymer	Fibrous plaque
				jacketed	tracking/intra-, extraplaque
					tracking
Pilot 200	Abbott	4.1	0.014"	Non-tapered,	Fibrous plaque
	Vascular			hydrophilic	tracking/intra-, extraplaque
				coating	tracking
Gladius EX	Asahi Intecc	3	0.014"	Non-tapered, polymer	Directional fibrous plaque
				jacketed, hydrophilic	with intra-, extraplaque
				coating, dual-core	tracking
Ultimate Bros	Asahi Intecc	3	0.014"	Non-tapered,	Fibrous plaque tracking
3				hydrophilic	
				coating	
Gaia III	Asahi Intecc	4.5	0.012"	Tapered, hydrophilic	Directional fibrous/fibrous-
				coating, dual-core	calcific plaque tracking
Confianza 12	Asahi Intecc	12	0.009"	Tapered, hydrophilic	Puncture of heavily
				coating	calcified proximal CTO-

Hornet 14	Boston	14	0.009"	Tapered, hydrophilic	cap/re-entry with
	Scientific			coating	Stingray/DLMC
Warrior	Teleflex	14	0.009"	Tapered, hydrophilic	CTO-cap/re-entry with
				coating	Stingray/DLMC
Astato XS	Asahi Intecc	20/40	0.009"	Tapered, hydrophilic	Peripheral wire
20/40				coating	occasionally used to
					penetrate very resistant
					proximal caps

CTO: chronic total occlusion; DLMC: dual lumen microcatheter; PCI: percutaneous coronary intervention

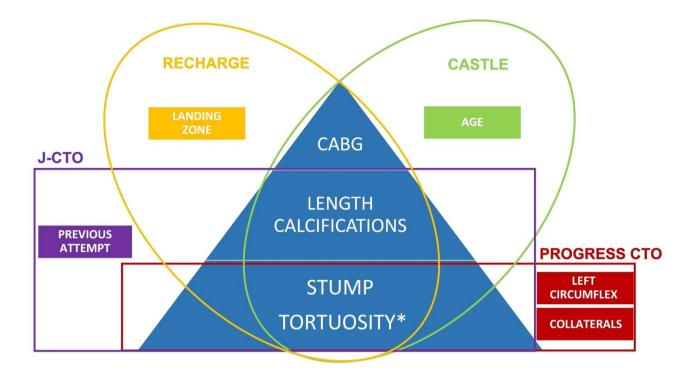

#### Supplementary Figure 1. CTO scores compared.

The pyramidal diagram indicates the variables most commonly included in the different scores. CASTLE (in green) considers: tortuosity ( $\geq$ 2 pre-occlusive bends of >90° or  $\geq$ 1 bend >120° or unseen), blunt/invisible stump, severe calcifications (>50%), CTO length  $\geq$ 20 mm, prior CABG and patient's age ( $\geq$ 70 years). J-CTO (in purple): tortuosity (1 bend >45° within the occlusion), blunt stump, any calcifications, CTO length  $\geq$ 20 mm and any previous attempts. PROGRESS-CTO (in red): tortuosity (2 bends >70° or 1 bend >90° proximal to the occlusion), stump morphology (proximal cap ambiguity), CTO location (left circumflex) and collaterals (absence of interventional). RECHARGE (in yellow): tortuosity (1 bend  $\geq$ 45° within the occlusion), blunt stump, any calcifications, CTO length  $\geq$ 20 mm, prior CABG and diseased landing zone.

\*The term tortuosity is not uniformly defined in the different scores and describes either a bend within the occluded segment (J-CTO, RECHARGE), or tortuosities of the vessel segments proximal to the CTO (CASTLE, PROGRESS-CTO).

CABG: coronary artery bypass graft surgery; CASTLE score: CABG, Age, Stump anatomy, Tortuosity, Length of CTO, Extent of calcification; CTO: chronic total occlusion; J-CTO: Japanese Multicenter CTO Registry score; LAD: left anterior descending artery; MI: myocardial infarction; PROGRESS-CTO: Prospective Global Registry for the Study of Chronic Total Occlusion Intervention; RECHARGE: REgistry of CrossBoss and Hybrid procedures in FrAnce, the NetheRlands, BelGium and UnitEd Kingdom.

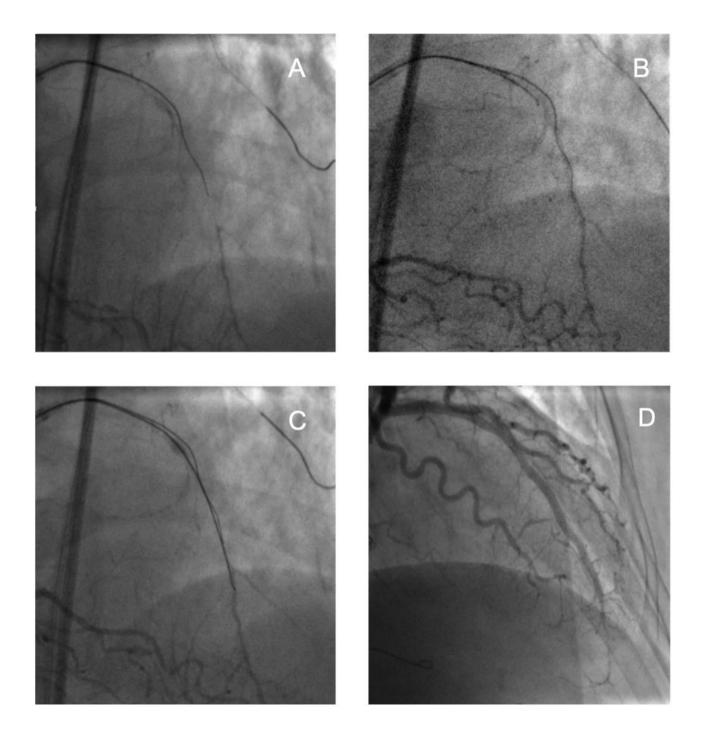

Supplementary Figure 2. Contemporary parallel wiring using a dual lumen microcatheter.

- A. Subintimal ("parallel") tracking of the distal vessel lumen.
- B. Second guidewire inserted over a dual lumen microcatheter.
- C. The second guidewire identifies the "true" vessel lumen distally.
- D. Final angiographic result.