ABDOMINAL RADIOLOGY



Diagnostic imaging of gastrointestinal neuroendocrine tumours (GI-NETs): relationship between MDCT features and 2010 WHO classification

Giulia Grazzini¹ · Ginevra Danti¹ · Diletta Cozzi¹ · Monica Marina Lanzetta¹ · Gloria Addeo¹ · Massimo Falchini¹ · Antonella Masserelli¹ · Silvia Pradella¹ · Vittorio Miele¹

Received: 29 March 2018 / Accepted: 19 September 2018 / Published online: 25 September 2018 © Italian Society of Medical Radiology 2018

Abstract

Aims We aimed to present our series of gastrointestinal neuroendocrine tumours (GI-NETs) in order to illustrate and highlight the associated contrast-enhanced multi-detector computed tomography (MDCT) features. We also attempted to identify a relationship between MDCT imaging and the 2010 World Health Organization (WHO) classification system.

Materials and methods We selected all patients with pathologically proven GI-NETs diagnosed between January 2010 and August 2017. Only patients undergone contrast-enhanced MDCT imaging in the immediate preoperative period were included in our study. Later, two expert radiologists retrospectively assessed MDCT intestinal and extra-intestinal signs. We also analysed the relationship between MDCT imaging and the 2010 WHO classification.

Results A total of 20 patients (13 males, 7 females, age range 37–89 years, mean age 69.9 years) were included in our study. The majority of GI-NETs (85%) occurred in the small bowel and mainly in the terminal ileum. Forty-five percentage of our GI-NETs were diagnosed after an access to emergency medical service for obstruction symptoms or gastrointestinal bleeding. Regarding intestinal signs, 15/20 patients showed an intraluminal nodular mass and 5/20 a wall thickening. Extra-intestinal signs were present in 75% of cases. Desmoplastic reaction and lymph nodes metastases were significantly correlated with higher grade of GI-NETs.

Conclusions The majority of GI-NETs appears as intraluminal mass often associated with extra-intestinal signs. We found a significantly correlation between higher grade of GI-NETs and extra-intestinal signs. MDCT imaging may be useful in predicting the pathological classification of GI-NETs.

Vittorio Miele vmiele@sirm.org

> Giulia Grazzini grazzini.giulia@gmail.com

Ginevra Danti ginevra.danti@gmail.com

Diletta Cozzi dilec89@hotmail.it

Monica Marina Lanzetta monica.lanzetta@virgilio.it

Gloria Addeo gloria.addeo@gmail.com

🖄 Springer

Massimo Falchini massimo.falchini@unifi.it

Antonella Masserelli antonella.masserelli@tiscali.it Silvia Pradella

pradella3@yahoo.it

¹ Department of Radiology, Azienda Ospedaliero-Universitaria Careggi, Largo Brambilla 3, 50134 Florence, Italy

Introduction

Gastrointestinal (GI) neuroendocrine tumours (GI-NETs) are rare, accounting for only 2% of all gastrointestinal tumours [1]. Contrast-enhanced multi-detector computed tomography (MDCT) is the most largely used imaging modality for the localization of GI-NETs. Contrast-enhanced MDCT has allowed an optimization of scan protocols, with many advantages, including (1) very rapid scan times reducing movement artefacts; (2) contrast-enhanced images with arterial and portal phase and (3) the ability to reformat the images in thinner slices, in order to improving resolution and allowing the images to be viewed optimally in different anatomical planes. For these reasons, contrast-enhanced MDCT is the main imaging modality for diagnosis, staging, preoperative evaluation and post-treatment follow-up of NET [2-4]. MDCT images of GI-NETs usually appear as a hyper-enhancing nodular mass arising from the bowel wall or as a regional uniform bowel wall thickening [4, 5]. The World Health Organization (WHO) classification system of 2010 attempted to grade GI-NETs on the basis of their Ki-67 index and mitotic count, dividing these tumours into well-differentiated neuroendocrine tumours (grades 1 and 2, Ki-67 index < 2% and 3–20%, respectively), also termed carcinoid tumours, and poorly differentiated neuroendocrine carcinomas (grade 3, Ki-67 > 20%) [6-10]. To the best of our knowledge, in the literature isn't reported any correlation between imaging features of GI-NETs and grading of their pathologic classification. In our study, we aimed to present our series of GI-NETs in order to illustrate and highlight the associated MDCT features. We also attempted to identify a relationship between MDCT imaging and the 2010 WHO classification system.

Materials and methods

Patients

With a query ("Gastrointestinal" and "neuroendocrine tumours") of the patients' medical records database at the Careggi Hospital of Florence, a radiologist resident selected all patients with pathologically proven GI-NETs diagnosed between January 2010 and August 2017. Only patients undergone contrast-enhanced MDCT imaging in the immediate preoperative period (1 month) were included in our study. Later, two expert radiologists retrospectively analysed MDCT scans of all these patients. Patients' MDCT images were anonymized and de-identified prior to analysis in order to protect patients' privacy. All patients signed a written consent form.

MDCT imaging

All CT investigations were carried out on a 64-detector helical CT (Somatom Sensation 64, Siemens Healthcare, Germany).

A standard protocol was used: the patients were scanned in supine with craniocaudal breath-hold scans; all cases underwent non-contrast and contrast-enhanced MDCT scanning with a thickness of the scanning slices of 3 or 5 mm. Iodinated contrast medium (Ultravist 300, Bayer Schering, Berlin, Germany) was injected in the antecubital vein at a flow rate of 3–4 mL/s using an automatic injector, immediately followed by a saline flush (40–50 mL) with a rate of injection of 3–4 mL/s. The dose of the contrast medium was administered according to the patient's body weight [(mL/kg body weight: 80–100 mL (<80 kg) or 100–120 mL (> 80 kg)]. Dual-phasic contrast-enhanced images were obtained during the arterial phase (30–35 s after the start of the injection) and portal venous phase (70–75 s after initiation of the injection).

The parameters for both non-contrast and contrastenhanced CT examination were: tube voltage, 120 kV; tube current, 200–250 mAs, depending on the patient's size; beam collimation, 64×0.5 mm; and rotation time, 0.4 s.

Imaging analysis

All GI-NETs were retrospectively assessed for the MDCT intestinal and extra-intestinal signs. Two expert radiologists in consensus made MDCT images evaluation with arbitration by a third radiologist for discordant interpretations. The readers were blinded to the clinical and pathological data of all of the patients.

Among intestinal signs, we evaluated morphological features, classifying the lesions as the following, in accordance with the existing literature [4, 5, 11]: intraluminal nodular mass arising from the bowel wall and regional uniform bowel wall thickening.

The extra-intestinal signs included mesenteric metastasis surrounded by a desmoplastic reaction, ascites, lymph nodes and liver metastases. In accordance with the existing literature [5, 12], we classified as mesenteric metastasis a mass-like process generally located in the mesenteric fat near to the primary tumour, which may or may not be calcified. The central mass displays soft-tissue spokes radiating into the mesenteric fat towards the small bowel, like bicycle wheel. These signs were classified as the classic desmoplastic reaction that could lead to kinking of the bowel, resulting in bowel obstruction, or in venous ischaemia [5, 12, 13].

Pathological classification

Histopathological classification of GI-NETs was made according to WHO 2010 guidelines [6–10] as: grade 1 (G1), mitotic count <2 per 10 high-power fields (HPF) and/ or Ki-67 \leq 2%; grade 2 (G2), mitotic count 2–20 per 10 HPF and/or Ki-67 3–20%; and grade 3 (G3), mitotic count > 20 per 10 HPF and/or Ki-67 > 20%.

Statistical methods

GraphPad Prism v7.0 software (GraphPad Software Inc., La Jolla, CA, USA) was used to perform all statistical analyses. The continuous variables were reported as mean \pm standard deviation, while the categorical variables were presented as numbers and percentages. Normal distribution was assessed with the Shapiro–Wilk test. Comparisons between groups were made using χ^2 or Fisher's exact test for categorical data. A value of P < 0.05 was considered significant.

Results

Thirty-one patients with histological diagnosis of GI-NETs between January 2010 and August 2017 were selected. Among these, eight patients did not undergo contrastenhanced MDCT in the immediate preoperative period and three patients were excluded for poor MDCT image quality.

A total of 20 patients (13 males, 7 females, age range 37–89 years, mean age 69.9 years) were included in our study.

Of the 20 cases, 3 (15%) were duodenal neuroendocrine tumours and 17 (85%) were small-bowel neuroendocrine tumours, defined as tumours of the jejunum and of the ileum [14]. 9/17 (52.9%) small-bowel NETs were localized in the terminal ileum, one of whom in the ileocecal valve (Fig. 1). In 20% of our cases, the tumours were multiple (Figs. 2, 3).

In our series, 9/20 (45%) patients accessed to emergency medical services for abdominal pain and obstruction symptoms (5/20) or for gastrointestinal bleeding (4/20). Three patients complained weight loss and abdominal pain as their first symptom. Vomiting was present in two cases, and only one patient showed jaundice due to the presence of a periampullary duodenal tumour. Among all 20 patients, three had classic carcinoid syndrome (15%) with concurrent liver metastases. Finally, in two cases, GI-NETs were discovered incidentally by MDCT imaging studies performed during follow-up of a lung cancer and of a breast cancer, respectively, (Table 1).

MDCT and histopathological findings

MDCT findings of each patient are shown in Table 2. Regarding intestinal signs, 15/20 (75%) patients showed an intraluminal nodular mass (Figs. 1, 2, 3, 4) and 5/20 (25%) a wall thickening (Figs. 5, 6). Extra-intestinal signs were absent in five cases of our series (25%), all with intraluminal mass. The other 15 patients (75%) presented extra-intestinal signs, often more than one. We observed 8/20 (40%) cases with desmoplastic reaction (Figs. 3, 5, 6), 12/20 (60%) with lymph nodes (Figs. 4, 5), 9/20 (45%) with liver metastases (Fig. 3) and 7/20 (35%) with ascites (Figs. 3, 5).

Based on the WHO 2010 classification, in our series, we found seven cases (35%) of G1, nine cases (45%) of G2 and four cases (20%) of G3 tumours.

Relationship between MDCT findings of GI-NETs and pathologic classification

As illustrated in Table 3, all G1 tumours showed an intraluminal mass as intestinal sign and none was associated with desmoplastic reaction or ascites. 33.3% and 50% of G2 and G3 tumours, respectively, appeared as intestinal wall thickening.

Fig. 1 Intraluminal nodular mass (G2). Axial (**a**) and coronal (**b**) contrast-enhanced MDCT images in the arterial phase demonstrate a wellcircumscribed enhancing mass (white arrows) in the ileocecal valve

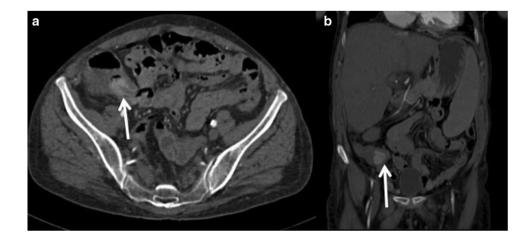

Fig. 2 Multiple non-functioning NETs (G1). Axial (**a**, **b**), sagittal (**c**) and coronal (**d**) contrastenhanced MDCT images in the arterial phase demonstrate multiple intraluminal masses (white arrows)

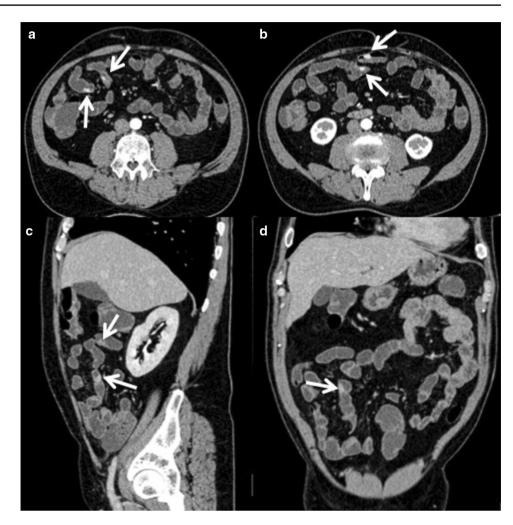

Fig. 3 Multiple functioning NETs (G2). Axial contrastenhanced MDCT image in the arterial phase demonstrates multiple intraluminal masses (**a**. white circle) in the terminal ileum. In the mesenteric fat near the primary tumour, there is a calcified mesenteric mass (b. white arrow) with radiating soft-tissue strands, typical of mesenteric nodal metastatic disease. Arterial phase (c) and portal venous phase (d) contrast-enhanced MDCT show multiple hyper-vascular liver metastases that become almost isodense on the portal venous phase except for central regions of necrosis. A copious ascites is associated (e)

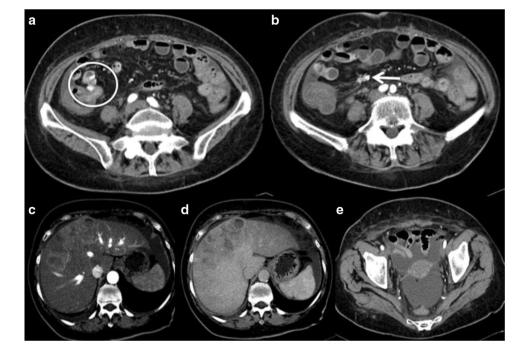

 Table 1
 Demographic data, clinical manifestations and tumour localization of the study population with GI-NETs

Patients Sex		Age	Clinical manifestations	GI-NETs location		
1.	Male	ale 84 Weight loss and abdominal pain		Terminal ileum		
2.	Female	75	Accessed to emergency medical service for abdominal pain	Ileum		
3.	Male	72	Weight loss and abdominal pain	Jejunum and ileum (multiple lesions)		
4.	Female	80	Carcinoid syndrome	Terminal ileum		
5.	Female	72	Accessed to emergency medical service for abdominal pain	Terminal ileum		
6.	Male	89	Vomiting	Duodenum		
7.	Male	86	Accessed to emergency medical service for gastrointestinal bleeding	Jejunum (multiple lesions)		
8.	Male	37	Vomiting	Jejunum		
9.	Male	56	Accessed to emergency medical service for gastrointestinal bleeding	Ileum (multiple lesions)		
10.	Female	62	Carcinoid syndrome	Terminal ileum		
11.	Female	63	Incidental finding	Terminal ileum		
12.	Male	77	Weight loss and abdominal pain	Terminal ileum		
13.	Male	72	Jaundice	Duodenum		
14.	Male	62	Accessed to emergency medical service for gastrointestinal bleeding	Terminal ileum		
15.	Male	88	Accessed to emergency medical service for gastrointestinal bleeding	Ileum (multiple lesions)		
16.	Female	77	Incidental finding	Terminal ileum		
17.	Male	75	Accessed to emergency medical service for obstruction symptoms	Duodenum		
18.	Female	43	Accessed to emergency medical service for abdominal pain	Terminal ileum (ileocecal valve)		
19.	Male	46	Accessed to emergency medical service for obstruction symptoms	Jejunum		
20.	Male	83	Carcinoid syndrome	Ileum		

Sex; Age; Clinical manifestations; GI-NETs location, gastrointestinal neuroendocrine tumours location

Table 2 MDCT findings of the study population with	Patients	Intestinal signs	Extra-intestinal signs
pathologically proven GI-NETs	1.	Intraluminal mass	Desmoplastic reaction
	2.	Intraluminal mass	Lymph nodes
	3.	Intraluminal mass	Liver metastases
	4.	Wall thickening	Desmoplastic reaction, lymph nodes, liver metastases, Ascites
	5.	Intraluminal mass	Desmoplastic reaction, lymph nodes, Ascites
	6.	Intraluminal mass	Lymph nodes, liver metastases
	7.	Intraluminal mass	Absent
	8.	Intraluminal mass	Absent
	9.	Intraluminal mass	Lymph nodes, liver metastases
	10.	Wall thickening	Desmoplastic reaction, lymph nodes, liver metastases, ascites
	11.	Intraluminal mass	Absent
	12.	Wall thickening	Desmoplastic reaction, lymph nodes
	13.	Intraluminal mass	Absent
	14.	Intraluminal mass	Desmoplastic reaction, lymph nodes, liver metastases, ascites
	15.	Intraluminal mass	Absent
	16.	Wall thickening	Desmoplastic reaction, lymph nodes, liver metastases, ascites
	17.	Intraluminal mass	Liver metastases
	18.	Intraluminal mass	Lymph nodes, liver metastases
	19.	Intraluminal mass	Desmoplastic reaction, lymph nodes, ascites
	20.	Wall thickening	Lymph nodes, liver metastases, ascites

MDCT multi-detector computed tomography, GI-NETs gastrointestinal neuroendocrine tumours

Fig. 4 Duodenal neuroendocrine tumour (G1). Axial contrast-enhanced MDCT image in the arterial phase demonstrates an intraluminal nodular mass of the duodenum (a. white arrow). Axial contrastenhanced CT image in the portal venous phase shows an enhanced enlarged lymph node (b. black star), suggestive of a metastatic lymph node

Fig. 5 Gastrointestinal neuroendocrine carcinoma (G3) in the terminal ileum. Axial contrastenhanced MDCT image in the portal venous phase (**a**) demonstrates a bowel wall thickening of the terminal ileum and a stellate soft-tissue nodule (white star) in the mesentery, typical of a desmoplastic reaction. Just above, there are several lymph nodes metastases (white arrows) (**b**, **c**). In the inferior abdomen (**d**), we can observe ascites

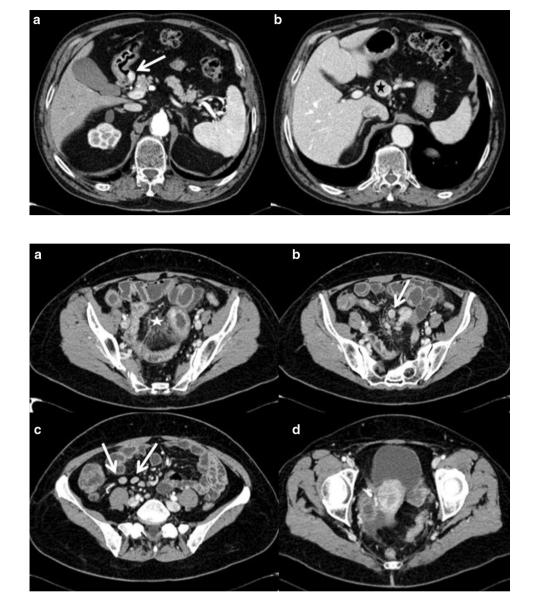

Comparison between G1 and G2–G3 tumours revealed statistically significant differences in desmoplastic reaction and lymph nodes metastases (P=0.028 and P=0.009, respectively). These extra-intestinal signs were more frequent in high-grade tumours. There were no statistically significant differences in intestinal signs, liver metastases and ascites (Table 3).

Discussion

In the last 20 years, the incidence of GI-NET has increased probably due to recent improvements in diagnostic techniques such as the diffusion of thin-section multi-detector CT. Although NETs can occur in any organ, approximately 60–70% of these tumours arise in the gastrointestinal tract because it has the largest reservoir of neuroendocrine cells in the body [15]. Studies analysing data from 1973 to 1997 found that the most common site of GI-NETs is the small bowel, defined as jejunum and ileum [16]. Our study confirmed that the majority of GI-NETs (85%) occurs in the small bowel and mainly in the terminal ileum.

At the time of initial diagnosis, half of the patients with GI-NETs have advanced disease [17], with metastases to the regional lymph nodes, liver and, finally, bone [18, 19]. In literature, nodal involvement is reported in 41% of GI-NETs and distant metastases in 30% [5]. This is due to the delayed diagnosis of NETs in patients asymptomatic or with non-specific symptoms. In addition, the carcinoid syndrome occurs in the presence of liver metastases because only with hepatic metastatic disease the biologically active metabolite (5-hydroxy-tryptamine), which is otherwise inactivated in

Fig. 6 Neuroendocrine tumour (G2) in the terminal ileum. Axial (**a**) and coronal (**c**) contrast-enhanced MDCT images demonstrate a bowel wall thickening of the terminal ileum (white arrows): the thick-ened wall is homogeneously enhanced. Just above, there is a stellate soft-tissue nodule (**b**. white circle) in the mesentery, suggestive of a desmoplastic reaction that leads to bowel angulation

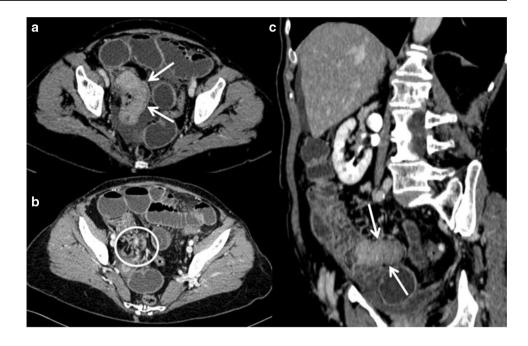

 Table 3
 Relationship between MDCT findings of GI-NETs and grading system according to the updated WHO classification

	G1 (7)	G2 (9)	G3 (4)	Р
Intestinal signs				
Intraluminal mass	7/7 (100%)	6/9 (66.6%)	2/4 (50%)	0.176
Wall thickening	0/7 (0%)	3/9 (33.3%)	2/4 (50%)	0.176
Extra-intestinal signs				
Desmoplastic reaction	0/7 (0%)	6/9 (66.6%)	2/4 (50%)	0.028
Lymph nodes	1/7 (14%)	8/9 (88.8%)	3/4 (75%)	0.009
Liver metastases	2/7 (29%)	5/9 (55.5%)	3/4 (75%)	0.348
Ascites	0/7 (0%)	4/9 (44.4%)	3/4 (75%)	0.055

MDCT multi-detector computed tomography, *GI-NETs* gastrointestinal neuroendocrine tumours, *WHO* World Health Organization, *G1* grade 1, *G2* grade 2, *G3* grade 3

the liver, can reach the systemic circulation [4]. The presence of the characteristic carcinoid syndrome can facilitate NETs detection, otherwise patients present non-specific symptoms, such as weight loss, bleeding or abdominal pain or are asymptomatic [20, 21]. In accordance with the literature, we found only 15% of our patients with carcinoid syndrome while the others complained non-specific symptoms or are asymptomatic. Forty-five percentage of our GI-NETs were diagnosed after an access to emergency medical services for obstruction symptoms or gastrointestinal bleeding. This result demonstrates how the radiologists should suspect GI-NETs also in the emergency setting.

In MDCT, after administration of contrast medium, the primary tumour usually presents as a hyper-enhancing, nodular mass arising from the bowel wall or as a regional uniform bowel wall thickening [4, 5]. Dohan et al., in their study on the imaging presentation of NETs on magnetic resonance-enterography, found that the most common intestinal signs of NETs were a well-individualized intraluminal mass (84%) [22]. Similar to their results, we observed intraluminal nodular mass in 75% of our patients and wall thickening in 25%.

A very typical extra-intestinal finding in GI-NETs is the mesenteric metastasis, which generally appears as a masslike process in the mesenteric fat near the primary tumour. Frequently, this lesion presents calcifications. The mesenteric mass is associated with a surrounding desmoplastic reaction, which is represented by soft-tissue spokes radiating from the central mass towards the small bowel. Frequently, this extra-intestinal finding leads to bowel kinking and angulation. Probably, the desmoplastic reaction is due to the effects of serotonin and other vasoactive peptides produced by the tumour [5, 12]. In our study, 75% of GI-NETs had extra-intestinal signs at the time of initial diagnosis. We observed desmoplastic reaction in 40% of cases, lymph nodes metastases in 60%, liver metastases in 45% and ascites in 35%.

The WHO 2010 classification system is currently wellaccepted by clinicians as a simple, reproducible, and prognostic effective grading of GI-NETs, since the WHO classification from 2017 is only for pancreatic NET (P-NETs) [6]. The WHO classified GI-NETs into well-differentiated tumours with benign or uncertain behaviour (G1); welldifferentiated tumours with low-grade malignant behaviour (G2); and poorly differentiated carcinomas with high-grade malignant behaviour (G3) [6–10]. Among imaging modalities, MDCT plays an important role in the diagnosis and staging of GI-NETs [4]. In recent literature, concerning GI-NETs, no correlation between imaging features and grading of pathologic classification is reported. In this study, we evaluated intestinal and extra-intestinal MDCT signs of GI-NETs and attempted to identify any correlation with pathological classification. Our results indicated that MDCT imaging features may be predictive of GI-NETs classifications.

In our series, all G1 tumours appeared as intraluminal mass while 50% of G3 tumours showed a bowel wall thickening as intestinal sign. Nevertheless, no statistically significant differences were found in intestinal signs.

Comparing MDCT and histopathological findings, we found statistically significant difference among G1, G2 and G3 tumours in desmoplastic reaction and lymph nodes metastases. Indeed, desmoplastic reaction and lymph nodes metastases are significantly correlated with higher grade of GI-NETs. All G2 and G3 tumours had almost one extraintestinal manifestation. This is likely due to the fact that the pathological grading criteria were established based on the mitotic count and Ki-67 index, both of which reflect the proliferation and invasiveness of tumour cells [23, 24].

Several criticisms may be raised with respect to our study. First, this study is retrospective. Second, although we examined GI-NETs between January 2010 and August 2017, our sample size is rather small consisting of 20 patients because patients did not undergo contrast-enhanced MDCT in the immediate preoperative period or with poor MDCT image quality were excluded. Another limitation of this study is that all of our patients were selected because they had histological confirmation of GI-NET after surgical resection. Therefore, it may be argued that this might have introduced a selection bias, because only patients with resectable tumours were included. Thus, it may be possible that the distribution of grading correlation we found is different in a more general population.

In conclusion, as confirmed in the literature, our study showed that the majority of GI-NETs appears as intraluminal nodular mass often associated with extra-intestinal signs on MDCT imaging.

On the other hand, we found a statistically significant correlation between higher grade of GI-NETs and extra-intestinal signs, not previously demonstrated. Therefore, MDCT imaging is a technique that may be useful in predicting the pathological classification of GI-NETs.

Compliance with ethical standards

Conflict of interest The authors declare that they have no conflict of interest related to the publication of this article. No funding was received for this study.

Ethical approval All procedures performed in the studies involvement human participants were in accordance with the ethical standards of the institutional and/or national research committee and with the 1964 Helsinki declaration and its later amendments or comparable ethical standards. Informed consent was obtained from all individual participants included in the study.

References

- Klöppel G, Perren A, Heitz PU (2004) The gastroenteropancreatic neuroendocrine cell system and its tumors: the WHO classification. Ann N Y Acad Sci 1014:13–27
- Tsai SD, Kawamoto S, Wolfgang CL, Hruban RH, Fishman EK (2015) Duodenal neuroendocrine tumors: retrospective evaluation of CT imaging features and pattern of metastatic disease on dual-phase MDCT with pathologic correlation. Abdom Imaging 40:1121–1130
- Dahdaleh FS, Lorenzen A, Rajput M et al (2013) The value of preoperative imaging in small bowel neuroendocrine tumors. Ann Surg Oncol 20:1912–1917
- Rockall AG, Reznek RH (2007) Imaging of neuroendocrine tumours (CT/MR/US). Best Pract Res Clin Endocrinol Metab 21:43–68
- Ganeshan D, Bhosale P, Yang T, Kundra V (2013) Imaging features of carcinoid tumors of the gastrointestinal tract. AJR Am J Roentgenol 201:773–786
- Klöppel G (2017) Neuroendocrine neoplasm: dichotomy, origin and classifications. Visc Med 33:324–330
- Lloyd RV, Osamura RY, Klöppel G, Rosai J (2017) WHO classification of tumours of endocrine organs. IARC Press, Lyon
- Klimstra DS (2016) Pathologic classification of neuroendocrine neoplasms. Hematol Oncol Clin N Am 30:1–19
- Rindi G, Petrone G, Inzani F (2014) The 2010 WHO classification of digestive neuroendocrine neoplasms: a critical appraisal four years after its introduction. Endocr Pathol 25:186–192
- Bosman FT, Carneiro F, Hruban RH, Theise ND (eds) (2010) WHO classification of tumours of the digestive system, vol 3, 4th edn. IARC Press, Lyon
- Hristova L, Placé V, Nemeth J, Boudiaf M, Laurent V, Soyer P (2012) Small bowel tumors: spectrum of findings on 64-section CT enteroclysis with pathologic correlation. Clin Imaging 36:104–112
- Sundin A, Arnold R, Baudin E et al (2017) ENETS consensus guidelines for the standards of care in neuroendocrine tumors: radiological, nuclear medicine and hybrid imaging. Neuroendocrinology 105:212–244
- 13. Tamm EP, Kim EE, Ng CS (2007) Imaging of neuroendocrine tumors. Hematol Oncol Clin N Am 21:409–432
- Soyer P, Boudiaf M, Fishman EK et al (2011) Imaging of malignant neoplasms of the mesenteric small bowel: new trends and perspectives. Crit Rev Oncol Hematol 80:10–30
- Taal BG, Visser O (2004) Epidemiology of neuroendocrine tumours. Neuroendocrinology 80(Suppl 1):3–7
- Maggard MA, O'Connell JB, Ko CY (2004) Updated populationbased review of carcinoid tumors. Ann Surg 240:117–122
- Yao JC, Hassan M, Phan A et al (2008) One hundred years after "carcinoid": epidemiology of and prognostic factors for neuroendocrine tumors in 35,825 cases in the United States. J Clin Oncol 26:3063–3072
- Kaltsas GA, Besser GM, Grossman AB (2004) The diagnosis and medical management of advanced neuroendocrine tumors. Endocr Rev 25:458–511
- Metz DC, Jensen RT (2008) Gastrointestinal neuroendocrine tumors: pancreatic endocrine tumors. Gastroenterology 135:1469–1492

- Modlin IM, Kidd M, Latich I, Zikusoka MN, Shapiro MD (2005) Current status of gastrointestinal carcinoids. Gastroenterology 128:1717–1751
- 21. Oberg KE (2012) The management of neuroendocrine tumours: current and future medical therapy options. Clin Oncol (R Coll Radiol) 24:282–293
- 22. Dohan A, El Fattach H, Barat M et al (2016) Neuroendocrine tumors of the small bowel: evaluation with MR-enterography. Clin Imaging 40:541–547
- 23. Rindi G, Arnold R, Bosman F et al (2010) Nomenclature and classification of neuroendocrine neoplasms of the digestive system. In: Bosman F, Carneiro F, Hruban R, Theise N (eds) WHO classification of tumours of the digestive system. IARC Press, Lyon, pp 13–14
- 24. Zhu H, Ying L, Tang W, Yang X, Sun B (2017) Can MDCT or EUS features predict the histopathological grading scheme of pancreatic neuroendocrine neoplasms? Radiol Med 122:319–326